



โรงพยาบาลเล็งสา

66 หมู่ 8 ตำบล/แขวง เล็งสา
อำเภอ/เขต เล็งสา จังหวัด นครราชสีมา

HN : 000652432

Name : นายสมชาย หอขุนทด

Age : 01-01-1972 (53 ปี)

Operation Date : 11-03-2568 12:02:33

Treatment Coverage :

AN :

Gender: Male

Location :

โครงการคัดกรองมะเร็งลำไส้

(Colonoscopy Screening)

Screening Report (Colonoscopy)

ENDOSCOPIST

พญ.วรัณพร สุภัทรกิจ

ASSISTANTS

N/A

ATTENDENT

PATIENT IN: 12:02:33

OPERATION TIME : 12:02:33 - 12:32:59 (30 Minutes)

WITHDRAWAL TIME : - 12:32:59 (752 Minutes)

INSERTION TIME : 12:02:33 - 00000000 (722 Minutes)

PLACE : Station02

ENDOSCOPE USED : medica SN 00000 [medica]

BRIEF HISTORY : Screening colonoscopy

INDICATION : Surveillance colonoscopy

ANESTHESIA : Topical

IV sedation

MEDICATION : N/A

PRE-DIAGNOSTIC : Screening colonoscopy

BOWEL PREPARATION : Excellent

TECHNIQUE : None

FINDINGS:

Anal canal:	Normal
Rectum:	Normal
Sigmoid Colon:	Normal
Descending Colon:	Normal
Splenic flexure:	Normal
Transverse Colon:	Normal
Hepatic flexure:	Normal
Ascending Colon:	2 polyps -> polypectomy
Appendiceal Orifice:	Normal
Cecum:	Normal
Terminal ileum:	N/A

POST-DIAGNOSTIC

K635 Colonic polyp

PROCEDURE

4523 Colonoscopy

4542 Polypectomy

COMPLICATION : No Immediate Complication

ESTIMATED BLOOD LOSS : 1 ml.

BLOOD TRANSFUSION : N/A

PLAN : N/A



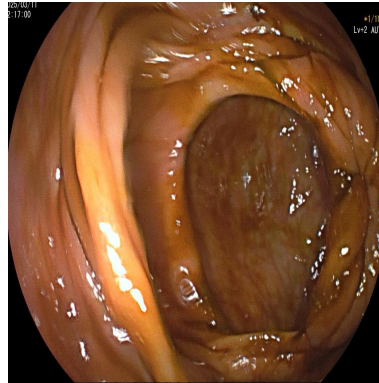

[1]



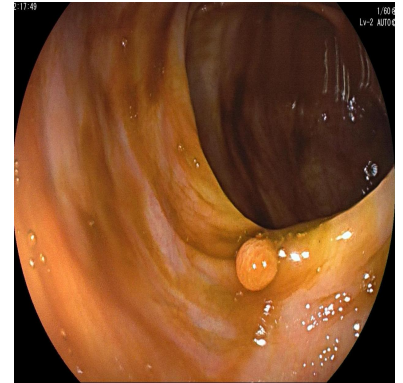

[2]



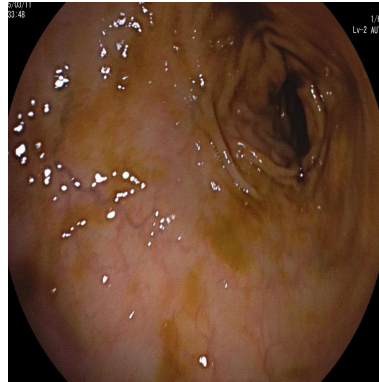

[3]



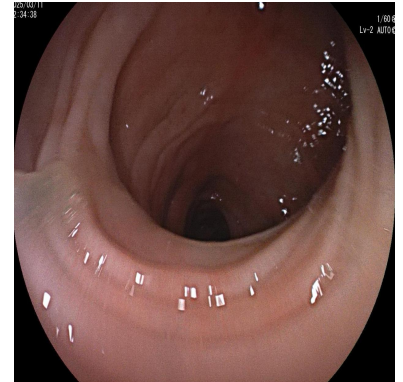

[4]



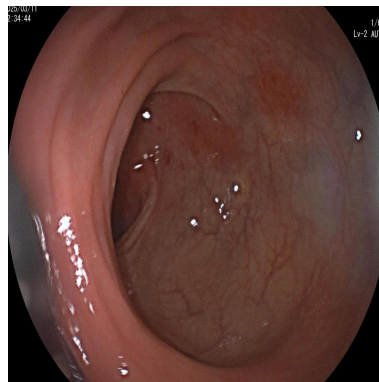

[5]

Signature _____ พญ.วรัณพร สุภัทรกิจ

Reported by EndoCAPTURE