



โรงพยาบาลคง

2 หมู่ 1 ถนนเมืองคง-บ้านวัด ตำบลเมืองคง อำเภอลำทะเมนชัย จังหวัดนครราชสีมา 30260

HN : 000013704

Name : นางชูศรี ไชยะเก

Gender : หญิง

Age : 50 ปี

Operation Date : 26-06-2568 (09:55:48)

โครงการคัดกรองมะเร็งลำไส้ (Colonoscopy Screening) Screening Report (Colonoscopy)

ENDOSCOPIST

พ.ญ.วิษชุดา กลมอ่อน

ASSISTANTS

N/A

ATTENDENT

PATIENT IN: 09:55:48

OPERATION TIME : 09:55:48 - 09:56:21 (0 Minutes)

WITHDRAWAL TIME :

INSERTION TIME :

PLACE : Station 1

ENDOSCOPE USED : medica SN 00000 [medica]

BRIEF HISTORY : FIT test positive

INDICATION : Fit Positive

ANESTHESIA : IV sedation

MEDICATION : Dormicum
Fentanyl

PRE-DIAGNOSTIC : LGIB

Boston Bowel Prep Score : -

BOWEL PREPARATION : Excellent

TECHNIQUE : None

FINDINGS:

Anal canal:	Normal
Rectum:	Normal
Sigmoid Colon:	Normal
Descending Colon:	Normal
Splenic flexure:	Normal
Transverse Colon:	Normal
Hepatic flexure:	Normal
Ascending Colon:	Normal
Appendiceal Orifice:	Normal
Cecum:	Normal
Terminal ileum:	Normal

POST-DIAGNOSTIC

Normal Colonoscopy

PROCEDURE

4523 Colonoscopy

COMPLICATION : No Immediate Complication

ESTIMATED BLOOD LOSS : N/A

BLOOD TRANSFUSION : N/A

PLAN : N/A



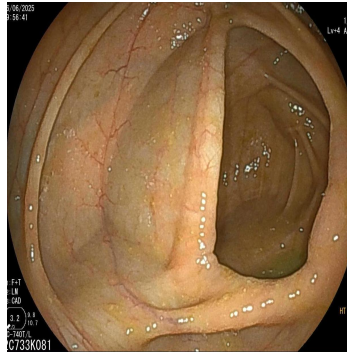

[1]Cecum



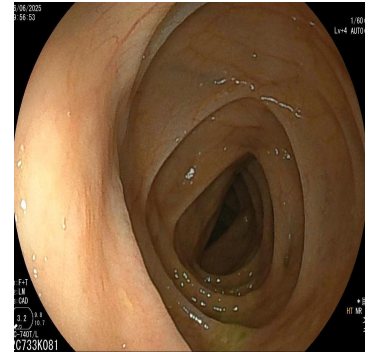

[2]Ascending Colon



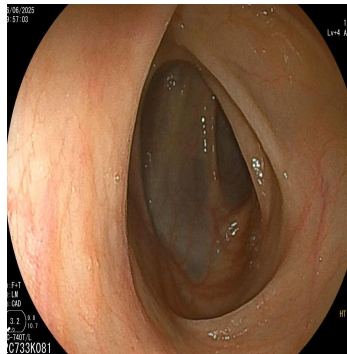

[3]Hepatic flexure



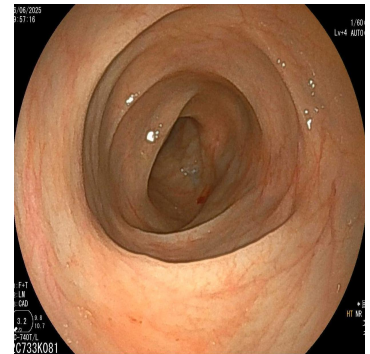

[4]Transverse Colon



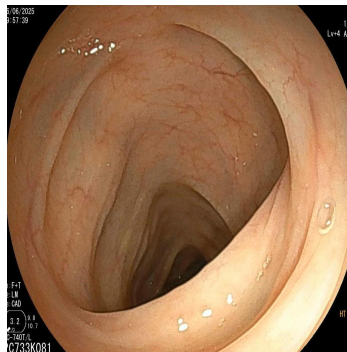

[5]Descending Colon



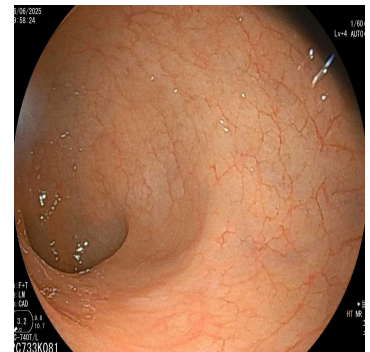

[6]Sigmoid Colon



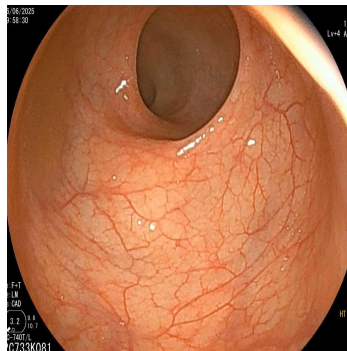

[7]Rectum

Signature

พ.ญ.วิษชุดา กลมอ่อน

Reported by EndoCAPTURE