



โรงพยาบาลคง

2 หมู่ 1 ถนนเมืองคง-บ้านวัด ตำบลเมืองคง อำเภอลำทะเมนชัย จังหวัดนครราชสีมา 30260

HN : 000048513

Name : นายแสง ตุ่นคำ

Gender : ชาย

Age : 68 ปี

Operation Date : 26-06-2568 (10:11:36)

## โครงการคัดกรองมะเร็งลำไส้ (Colonoscopy Screening)

### Screening Report (Colonoscopy)

#### ENDOSCOPIST

พ.ญ.วิษชุดา กลมอ่อน

#### ASSISTANTS

N/A

#### ATTENDENT

PATIENT IN: 10:11:36

OPERATION TIME : 10:11:36 - 10:17:54 ( 6 Minutes )

WITHDRAWAL TIME :

INSERTION TIME :

PLACE : Station 1

ENDOSCOPE USED : medica SN 00000 [medica]

BRIEF HISTORY : FIT test positive

INDICATION : Fit Positive

ANESTHESIA : IV sedation

MEDICATION : Dormicum  
Fentanyl

PRE-DIAGNOSTIC : LGIB

Boston Bowel Prep Score : -

BOWEL PREPARATION : Excellent

TECHNIQUE : None

#### FINDINGS:

|                      |                                          |
|----------------------|------------------------------------------|
| Anal canal:          | Internal hemorrhoid without complication |
| Rectum:              | Normal                                   |
| Sigmoid Colon:       | Normal                                   |
| Descending Colon:    | Normal                                   |
| Splenic flexure:     | Normal                                   |
| Transverse Colon:    | Normal                                   |
| Hepatic flexure:     | Normal                                   |
| Ascending Colon:     | Normal                                   |
| Appendiceal Orifice: | Normal                                   |
| Cecum:               | Normal                                   |
| Terminal ileum:      | Normal                                   |

#### POST-DIAGNOSTIC

I842 Internal hemorrhoids without complication

#### PROCEDURE

4523 Colonoscopy

COMPLICATION : No Immediate Complication

ESTIMATED BLOOD LOSS : N/A

BLOOD TRANSFUSION : N/A

PLAN : N/A



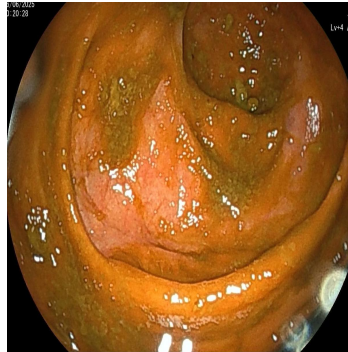

[1]Cecum



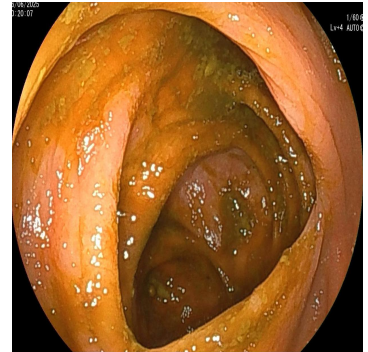

[2]Ascending Colon



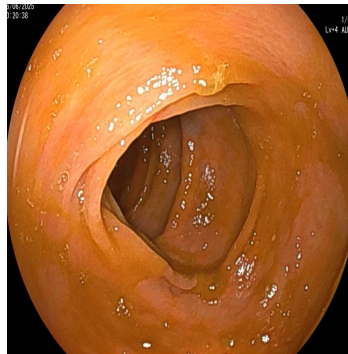

[3]Transverse Colon



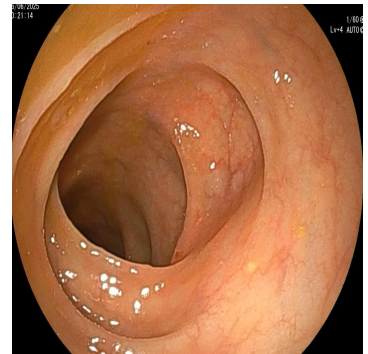

[4]Descending Colon



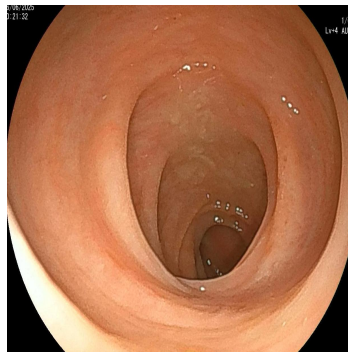

[5]Sigmoid Colon



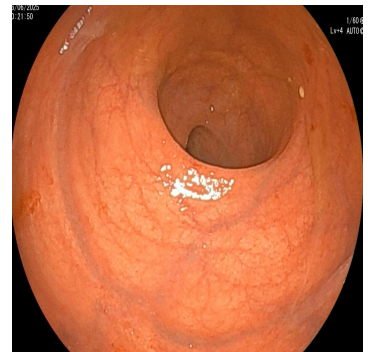

[6]Rectum



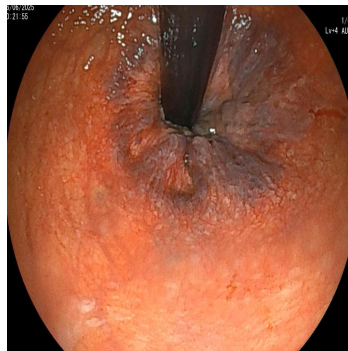

[7]Anal canal

Signature \_\_\_\_\_ พ.ญ.วิษชุดา กลมอ่อน

Reported by EndoCAPTURE