



โรงพยาบาลคง

2 หมู่ 1 ถนนเมืองคง-บ้านวัด ตำบลเมืองคง อำเภอลำทะเมนชัย จังหวัดนครราชสีมา 30260

HN : 000048513

Name : นายแสง ตุ่นคำ

Gender : ชาย

Age : 68 ปี

Operation Date : 26-06-2568 (10:11:36)

โครงการคัดกรองมะเร็งลำไส้ (Colonoscopy Screening)

Screening Report (Colonoscopy)

ENDOSCOPIST

พ.ญ.วิษชุดา กลมอ่อน

ASSISTANTS

N/A

ATTENDENT

PATIENT IN: 10:11:36

OPERATION TIME : 10:11:36 - 10:17:54 (6 Minutes)

WITHDRAWAL TIME :

INSERTION TIME :

PLACE : Station 1

ENDOSCOPE USED : medica SN 00000 [medica]

BRIEF HISTORY : FIT test positive

INDICATION : Fit Positive

ANESTHESIA : IV sedation

MEDICATION : Dormicum
Fentanyl

PRE-DIAGNOSTIC : LGIB

Boston Bowel Prep Score : -

BOWEL PREPARATION : Excellent

TECHNIQUE : None

FINDINGS:

Anal canal: Internal hemorrhoid without complication

Rectum: Normal

Sigmoid Colon: Normal

Descending Colon: Normal

Splenic flexure: Normal

Transverse Colon: Normal

Hepatic flexure: Normal

Ascending Colon: Normal

Appendiceal Orifice: Normal

Cecum: Normal

Terminal ileum: Normal

POST-DIAGNOSTIC

I842 Internal hemorrhoids without complication

PROCEDURE

4523 Colonoscopy

COMPLICATION : No Immediate Complication

ESTIMATED BLOOD LOSS : N/A

BLOOD TRANSFUSION : N/A

PLAN : N/A



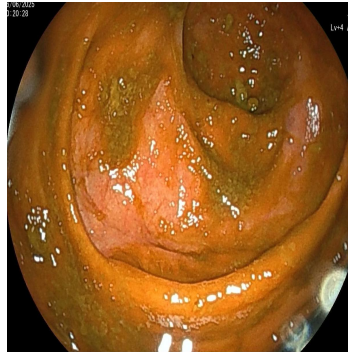

[1]Cecum



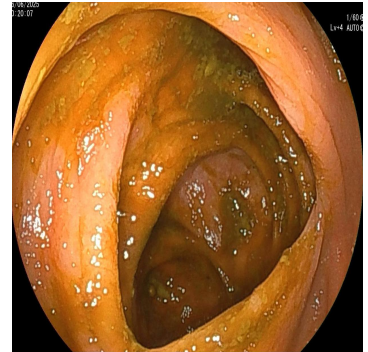

[2]Ascending Colon



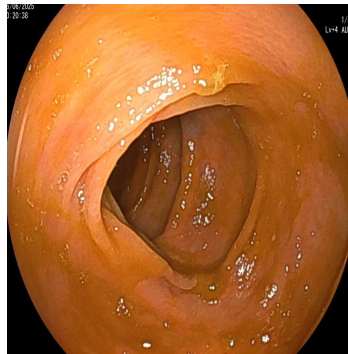

[3]Transverse Colon



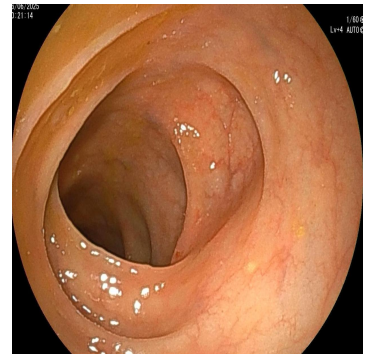

[4]Descending Colon



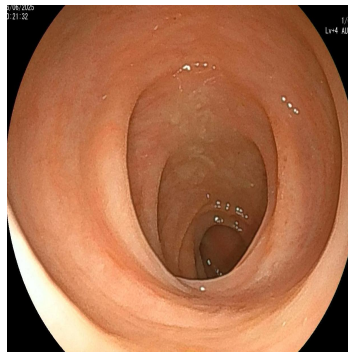

[5]Sigmoid Colon



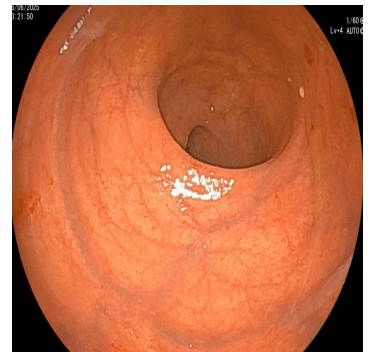

[6]Rectum



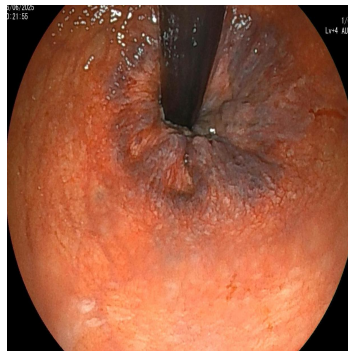

[7]Anal canal

Signature

พ.ญ.วิษชุดา กลมอ่อน

Reported by EndoCAPTURE