



โรงพยาบาลคง

2 หมู่ 1 ถนนเมืองคง-บ้านวัด ตำบลเมืองคง อำเภอลำทะเมนชัย จังหวัดนครราชสีมา 30260

HN : 000050283

Name : นายประจวบ พิมพ์กลาง

Gender : ชาย

Age : 59 ปี

Operation Date : 26-06-2568 (12:10:53)

## โครงการคัดกรองมะเร็งลำไส้ (Colonoscopy Screening) Screening Report (Colonoscopy)

### ENDOSCOPIST

พ.ญ.วิษชุดา กลมอ่อน

### ASSISTANTS

N/A

### ATTENDENT

PATIENT IN: 12:10:53

OPERATION TIME : 12:10:53 - 12:25:34 ( 14 Minutes )

WITHDRAWAL TIME :

INSERTION TIME :

PLACE : Station 1

ENDOSCOPE USED : medica SN 00000 [medica]

BRIEF HISTORY : FIT test positive

INDICATION : Fit Positive

ANESTHESIA : IV sedation

MEDICATION : Dormicum  
Fentanyl

PRE-DIAGNOSTIC : LGIB

Boston Bowel Prep Score : -

BOWEL PREPARATION : Excellent

TECHNIQUE : None

### FINDINGS:

|                      |                                               |
|----------------------|-----------------------------------------------|
| Anal canal:          | Normal                                        |
| Rectum:              | Normal                                        |
| Sigmoid Colon:       | Normal                                        |
| Descending Colon:    | Pedunculated polyp size 1 cm at 40 cm from AV |
| Splenic flexure:     | Normal                                        |
| Transverse Colon:    | Normal                                        |
| Hepatic flexure:     | Normal                                        |
| Ascending Colon:     | Diverticulosis                                |
| Appendiceal Orifice: | Normal                                        |
| Cecum:               | Diverticulosis                                |
| Terminal ileum:      | Normal                                        |

### POST-DIAGNOSTIC

K635 Colonic polyp

Diverticulosis

### PROCEDURE

4523 Colonoscopy

4542 Polypectomy

COMPLICATION : No Immediate Complication

ESTIMATED BLOOD LOSS : N/A

BLOOD TRANSFUSION : N/A

PLAN : N/A



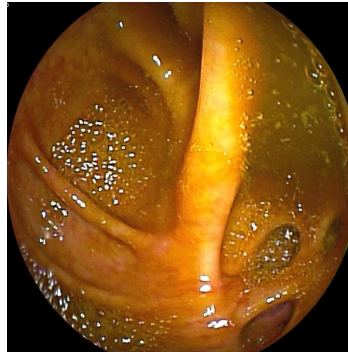

[1]Cecum



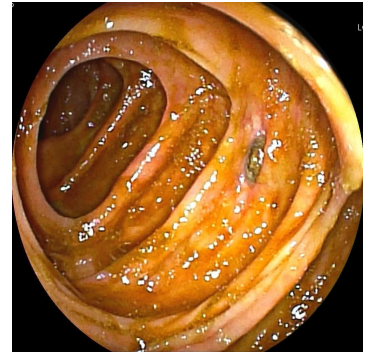

[2]Ascending Colon



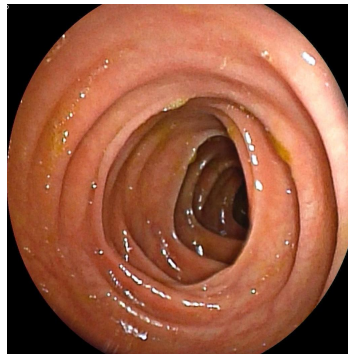

[3]Transverse Colon



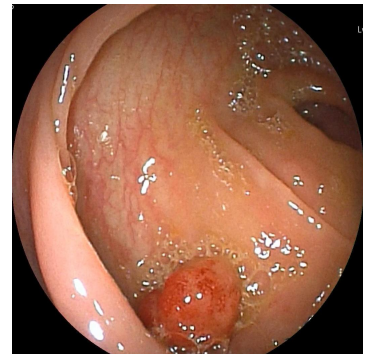

[4]Descending Colon



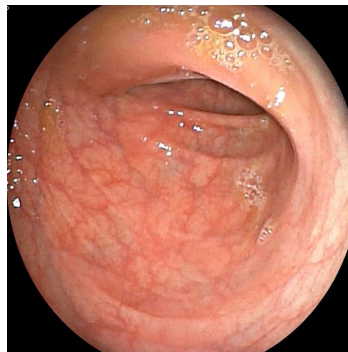

[5]Sigmoid Colon



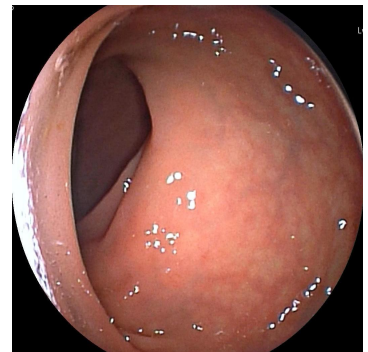

[6]Rectum

Signature

พ.ญ.วิษชุดา กลมอ่อน

Reported by EndoCAPTURE