



โรงพยาบาลคง

2 หมู่ 1 ถนนเมืองคง-บ้านวัด ตำบลเมืองคง อำเภอลำทะเมนชัย จังหวัดนครราชสีมา 30260

HN : 000056708

Name : นายสาธิต วัฒนอก

Gender : ชาย

Age : 55 ปี

Operation Date : 26-06-2568 (11:12:14)

โครงการคัดกรองมะเร็งลำไส้ (Colonoscopy Screening)

Screening Report (Colonoscopy)

ENDOSCOPIST

นพ.วัชรพงษ์ พิมพ์

ASSISTANTS

N/A

ATTENDENT

PATIENT IN: 11:10:35

OPERATION TIME : 11:12:14 - 11:35:39 (23 Minutes)

WITHDRAWAL TIME :

INSERTION TIME :

PLACE :

ENDOSCOPE USED : medica SN 00000 [medica]

BRIEF HISTORY :

INDICATION : CRC screening

ANESTHESIA : IV sedation

MEDICATION : N/A

Boston Bowel Prep Score : -

BOWEL PREPARATION : Good

TECHNIQUE : None

FINDINGS:

Anal canal:

Normal

Rectum:

small sessile at 20 cm from AV

Sigmoid Colon:

Normal

Descending Colon:

Normal

Splenic flexure:

Can't pass scope due to acute angle

Transverse Colon:

N/A

Hepatic flexure:

N/A

Ascending Colon:

N/A

Appendiceal Orifice:

N/A

Cecum:

N/A

Terminal ileum:

N/A

POST-DIAGNOSTIC

K621 Rectal polyp

PROCEDURE

4523 Colonoscopy

4542 Polypectomy

COMPLICATION : No Immediate Complication

ESTIMATED BLOOD LOSS : N/A

BLOOD TRANSFUSION : N/A

PLAN : N/A



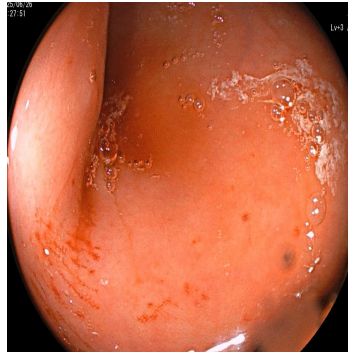

[1]



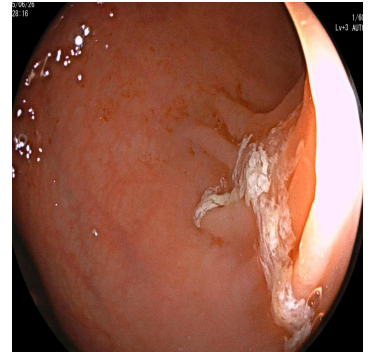

[2]



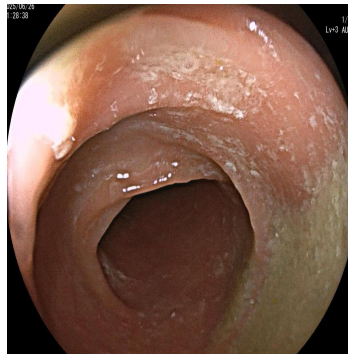

[3]



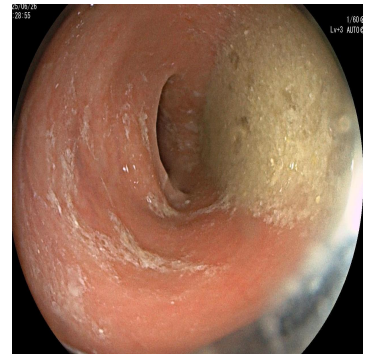

[4]



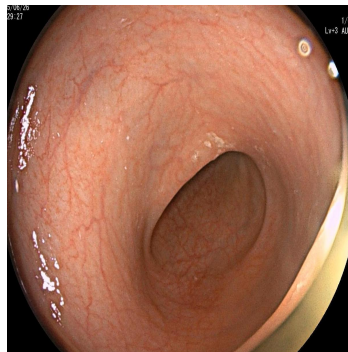

[5]



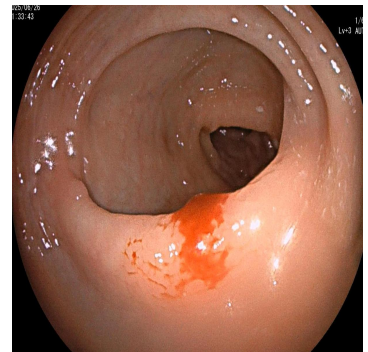

[6]Rectum
small sessile at upper rectum 20 cm from AV



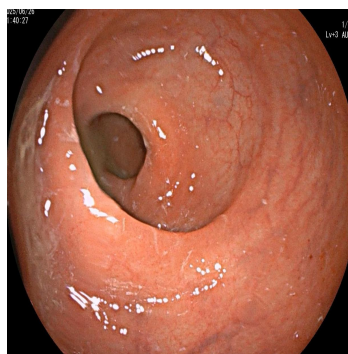

[7]

Signature _____ นพ.วัชรพงษ์ พิมพ์

Reported by EndoCAPTURE