



โรงพยาบาลคง

2 หมู่ 1 ถนนเมืองคง-บ้านวัด ตำบลเมืองคง อำเภอลำทะเมนชัย จังหวัดนครราชสีมา 30260

HN : 000078216

Name : นายบรรจง ชัยจันทิก

Gender : ชาย

Age : 54 ปี

Operation Date : 26-06-2568 (10:47:11)

โครงการคัดกรองมะเร็งลำไส้ (Colonoscopy Screening)

Screening Report (Colonoscopy)

ENDOSCOPIST

พญ.วรัณพร สุภัทรกิจ

ASSISTANTS

N/A

ATTENDENT

PATIENT IN: 10:47:11

OPERATION TIME : 10:47:11 - 11:04:43 (17 Minutes)

WITHDRAWAL TIME :

INSERTION TIME :

PLACE : Station02

ENDOSCOPE USED : medica SN 00000 [medica]

BRIEF HISTORY : Screening colonoscopy

INDICATION : CRC screening

ANESTHESIA : IV sedation

MEDICATION : N/A

PRE-DIAGNOSTIC : Screening colonoscopy

Boston Bowel Prep Score : -

BOWEL PREPARATION : Good

TECHNIQUE : None

FINDINGS:

Anal canal:	Normal
Rectum:	Normal
Sigmoid Colon:	Normal
Descending Colon:	40 cm from AV polyp -> polypectomy
Splenic flexure:	Normal
Transverse Colon:	Normal
Hepatic flexure:	Normal
Ascending Colon:	Normal
Appendiceal Orifice:	Normal
Cecum:	Normal
Terminal ileum:	N/A

POST-DIAGNOSTIC

K635 Colonic polyp

PROCEDURE

4523 Colonoscopy

4542 Polypectomy

COMPLICATION : No Immediate Complication

ESTIMATED BLOOD LOSS : 0 ml.

BLOOD TRANSFUSION : N/A

PLAN : N/A



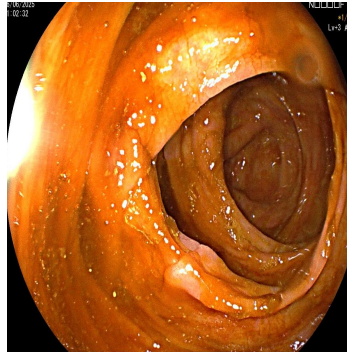

[1]



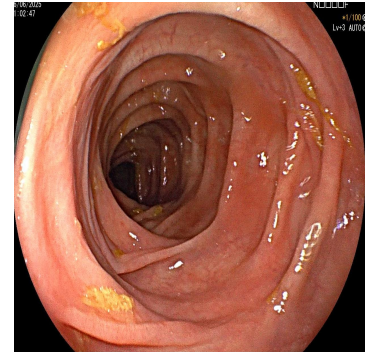

[2]



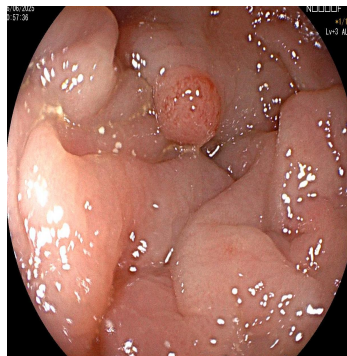

[3]



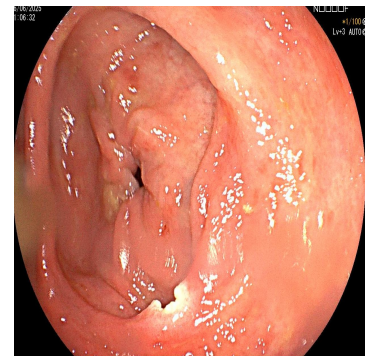

[4]



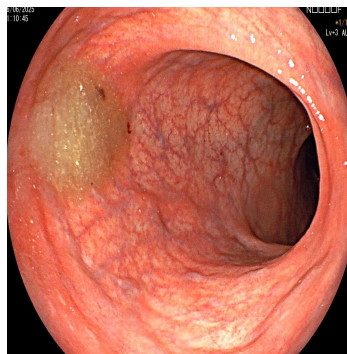

[5]

Signature

พญ.วรัณพร สุภัทรกิจ

Reported by EndoCAPTURE