



โรงพยาบาลคง

2 หมู่ 1 ถนนเมืองคง-บ้านวัด ตำบลเมืองคง อำเภอลำทะเมนชัย จังหวัดนครราชสีมา 30260

HN : 680000301

Name : นายแดง ศิริบุร

Gender : ชาย

Age : 67 ปี

Operation Date : 26-06-2568 (11:19:10)

## โครงการคัดกรองมะเร็งลำไส้ (Colonoscopy Screening)

### Screening Report (Colonoscopy)

#### ENDOSCOPIST

พ.ญ.วิษชุดา กลมอ่อน

#### ASSISTANTS

N/A

#### ATTENDENT

PATIENT IN: 11:19:10

OPERATION TIME : 11:19:10 - 11:25:24 ( 6 Minutes )

WITHDRAWAL TIME :

INSERTION TIME :

PLACE : Station 1

ENDOSCOPE USED : medica SN 00000 [medica]

BRIEF HISTORY : FIT test positive

INDICATION : Fit Positive

ANESTHESIA : IV sedation

MEDICATION : Dormicum  
Fentanyl

PRE-DIAGNOSTIC : LGIB

Boston Bowel Prep Score : -

BOWEL PREPARATION : Fair

TECHNIQUE : None

#### FINDINGS:

|                      |                |
|----------------------|----------------|
| Anal canal:          | Normal         |
| Rectum:              | Normal         |
| Sigmoid Colon:       | Diverticulosis |
| Descending Colon:    | Normal         |
| Splenic flexure:     | Normal         |
| Transverse Colon:    | Diverticulosis |
| Hepatic flexure:     | Normal         |
| Ascending Colon:     | Normal         |
| Appendiceal Orifice: | Normal         |
| Cecum:               | Normal         |
| Terminal ileum:      | Normal         |

#### POST-DIAGNOSTIC

Diverticulosis

#### PROCEDURE

4523 Colonoscopy

COMPLICATION : No Immediate Complication

ESTIMATED BLOOD LOSS : N/A

BLOOD TRANSFUSION : N/A

PLAN : N/A



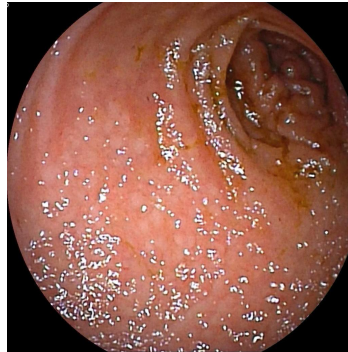

[1]Terminal ileum



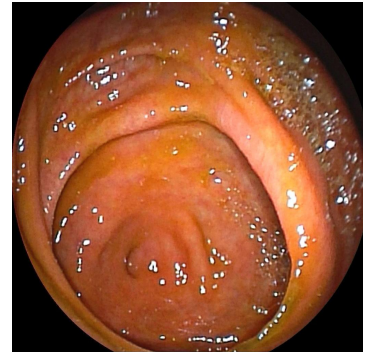

[2]Ascending Colon



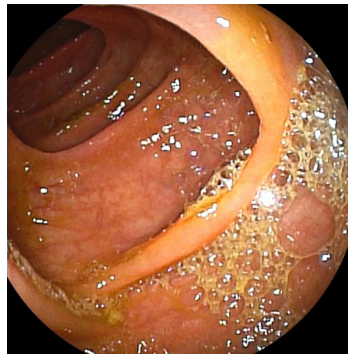

[3]Ascending Colon



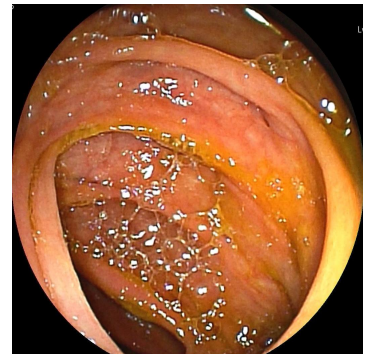

[4]Transverse Colon



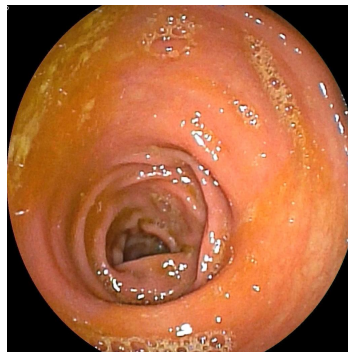

[5]Descending Colon



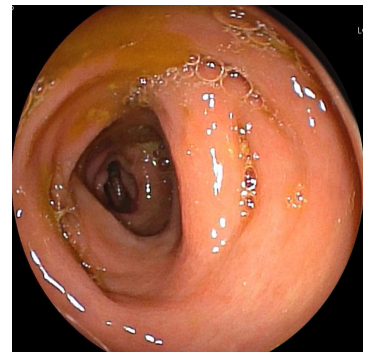

[6]Sigmoid Colon



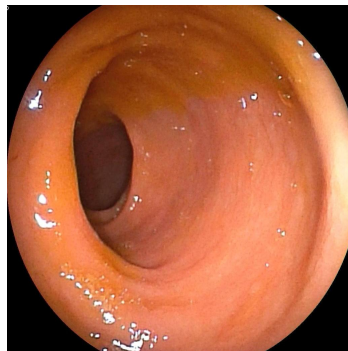

[7]Rectum



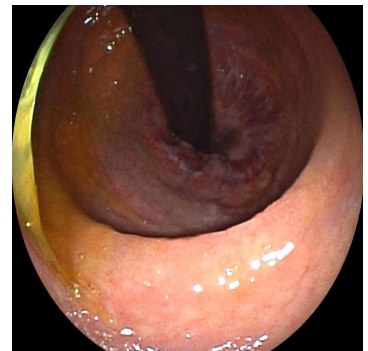

[8]Anal canal

Signature

พ.ญ.วิษชุดา กลมอ่อน

Reported by EndoCAPTURE