



โรงพยาบาลโนนไทย

707 ถ. สุรนารายณ์ ตำบล โนนไทย
อำเภอ โนนไทย นครราชสีมา 30220

HN : 0025291

Name : นายพยอม เดชช้าง
Age : 01-01-1961 (64 ปี)

AN :

Gender: Male
Location :

โครงการคัดกรองมะเร็งลำไส้
(Colonoscopy Screening)

Operation Date : 17-03-2568 11:45:13
Treatment Coverage :

Screening Report (Colonoscopy)

ENDOSCOPIST

นพ.กฤษฎาญ์ วีระเสถียร

ASSISTANTS

N/A

ATTENDENT

PATIENT IN: 11:45:13

OPERATION TIME : 11:45:13 - 12:02:07 (16 Minutes)

WITHDRAWAL TIME : - 12:02:07 (722 Minutes)

INSERTION TIME : 11:45:13 - 00000000 (705 Minutes)

PLACE :

ENDOSCOPE USED : medica SN 00000 [medica]

BRIEF HISTORY : FOT+

INDICATION : CRC screening

ANESTHESIA : IV sedation

MEDICATION : N/A

PRE-DIAGNOSTIC :

BOWEL PREPARATION : Excellent

TECHNIQUE : None

FINDINGS:

Anal canal:	Normal
Rectum:	Normal
Sigmoid Colon:	pedunculate polyp 4 cm at sigmoid NICE2B
Descending Colon:	Normal
Splenic flexure:	Normal
Transverse Colon:	Normal
Hepatic flexure:	Normal
Ascending Colon:	Normal
Appendiceal Orifice:	Normal
Cecum:	Normal
Terminal ileum:	Normal

POST-DIAGNOSTIC

K635 Colonic polyp

PROCEDURE

4523 Colonoscopy

4542 Polypectomy

Hemoclip 1 pcs. basket removal

COMPLICATION : None Complication

ESTIMATED BLOOD LOSS : N/A

BLOOD TRANSFUSION : N/A

PLAN : N/A



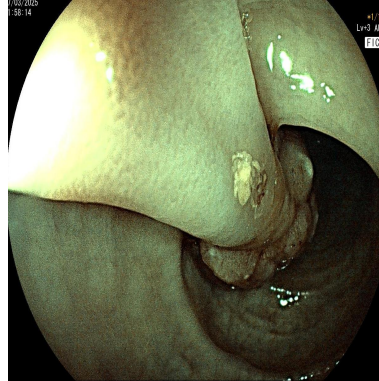

[1]



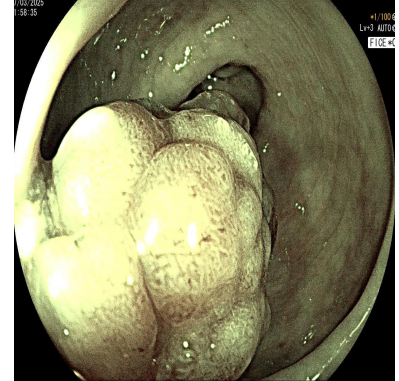

[2]



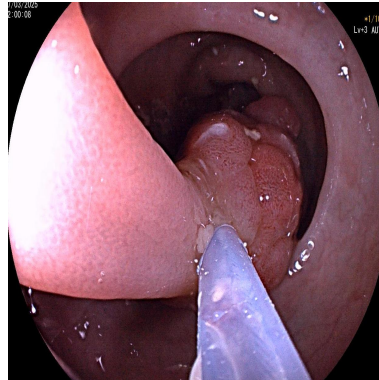

[3]



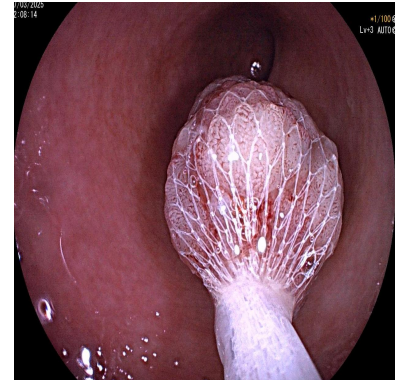

[4]



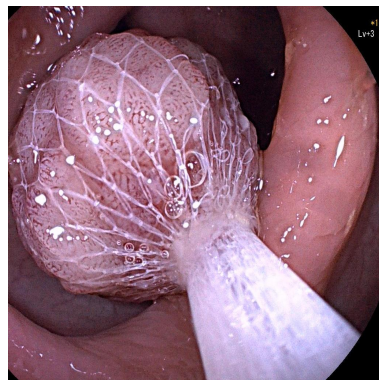

[5]



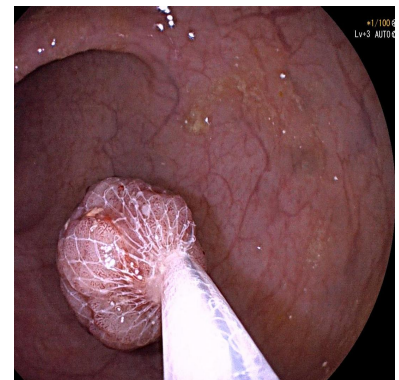

[6]



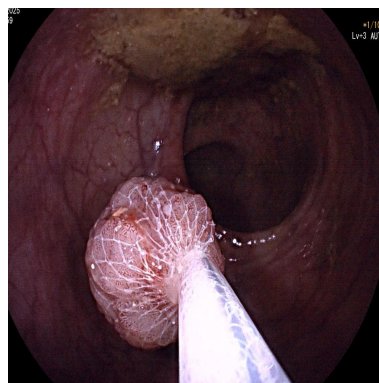

[7]

Signature

นพ.กฤษฎาญ์ วีระเสถียร

Reported by EndoCAPTURE