



โรงพยาบาลไทย

707 ถ. สุรนารายณ์ ตำบล ไทย
อำเภอ ไทย นครราชสีมา 30220

HN : 0025868

Name : นางลัดดา เพ็ชรหมื่นไวย

Age : 01-01-1966 (59 ปี)

Operation Date : 17-03-2568 11:45:07

Treatment Coverage :

AN :

Gender: Female

Location :

โครงการคัดกรองมะเร็งลำไส้

(Colonoscopy Screening)

Screening Report (Colonoscopy)

ENDOSCOPIST

พ.ญ.วิษุตา กลมอ่อน

ASSISTANTS

N/A

ATTENDENT

PATIENT IN: 11:45:07

OPERATION TIME : 11:45:07 - 11:59:05 (13 Minutes)

WITHDRAWAL TIME : - 11:59:05 (719 Minutes)

INSERTION TIME : 11:45:07 - 00000000 (705 Minutes)

PLACE :

ENDOSCOPE USED : medica SN 00000 [medica]

BRIEF HISTORY : FOBT positive

INDICATION : CRC screening

ANESTHESIA : Topical

MEDICATION : Dormicum
Pethidine

PRE-DIAGNOSTIC : FOBT positive

BOWEL PREPARATION : Good

TECHNIQUE : None

FINDINGS:

Anal canal:	Normal
Rectum:	Normal
Sigmoid Colon:	Normal
Descending Colon:	polypoid mass about 20% circumferential --> biopsy
Splenic flexure:	Normal
Transverse Colon:	Normal
Hepatic flexure:	Normal
Ascending Colon:	Normal
Appendiceal Orifice:	Normal
Cecum:	Normal
Terminal ileum:	Normal

POST-DIAGNOSTIC

C189 CA colon

PROCEDURE

4523 Colonoscopy

4525 Biopsy

SPECIMEN : Colonic mass 1 Bottle

COMPLICATION : No Immediate Complication

ESTIMATED BLOOD LOSS : N/A

BLOOD TRANSFUSION : N/A

PLAN : N/A



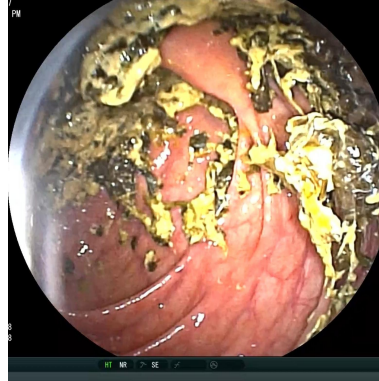

[1]Cecum



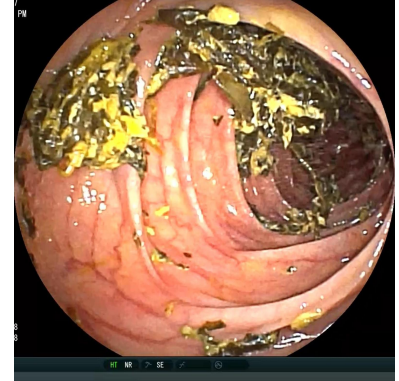

[2]Ascending Colon



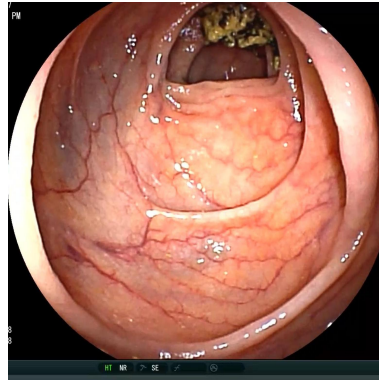

[3]Transverse Colon



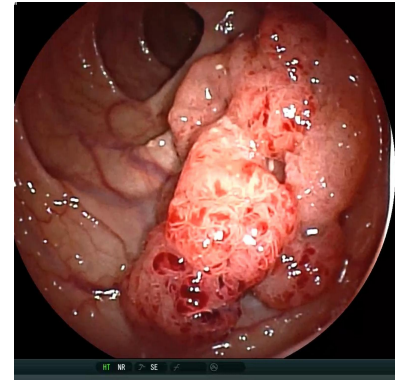

[4]Descending Colon



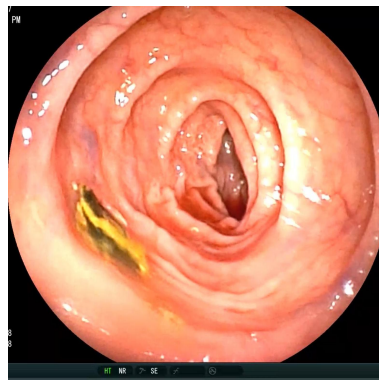

[5]Sigmoid Colon



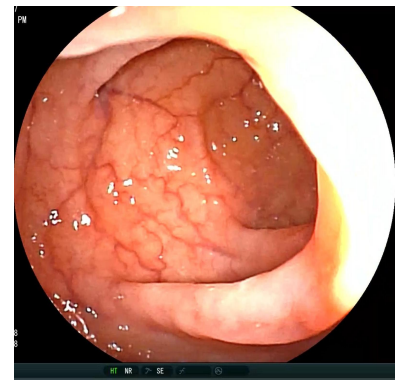

[6]Rectum



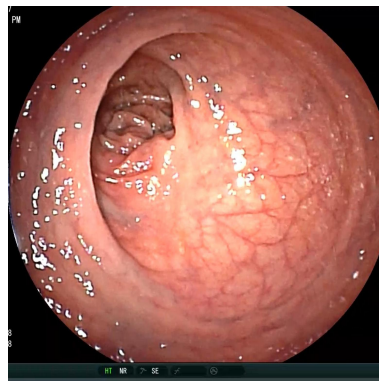

[7]Rectum



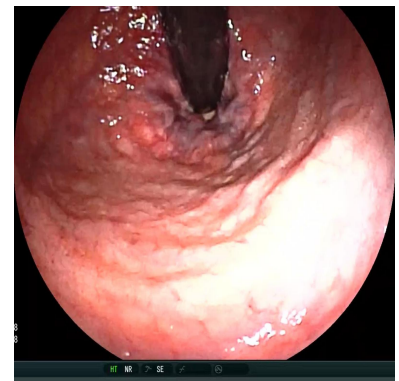

[8]Anal canal

Signature

พ.ญ.วิษุตา กลมอ่อน

Reported by EndoCAPTURE