



โรงพยาบาลไทย

707 ถ. สุรนารายณ์ ตำบล ไทย  
อำเภอ ไทย นครราชสีมา 30220

HN : 0049010

Name : นางศิริรา มัส  
Age : 01-01-1974 ( 51 ปี )

AN :

Gender: Female  
Location :

โครงการคัดกรองมะเร็งลำไส้  
(Colonoscopy Screening)

Operation Date : 17-03-2568 09:44:14  
Treatment Coverage :

Screening Report (Colonoscopy)

ENDOSCOPIST

พ.ท.กฤษฎา วิระเสถียร

ASSISTANTS

N/A

ATTENDENT

PATIENT IN: 09:44:14  
OPERATION TIME : 09:44:14 - 09:53:06 ( 8 Minutes )  
WITHDRAWAL TIME : - 09:53:06 (593 Minutes)  
INSERTION TIME : 09:44:14 - 00000000 ( 584 Minutes )  
PLACE :  
ENDOSCOPE USED : medica SN 00000 [medica]  
BRIEF HISTORY : FOT+  
INDICATION : CRC screening  
ANESTHESIA : IV sedation  
MEDICATION : N/A  
PRE-DIAGNOSTIC :  
BOWEL PREPARATION : Excellent  
TECHNIQUE : None  
FINDINGS:

Anal canal: Normal  
Rectum: angiodysplasia  
Sigmoid Colon: diverticulosis  
Descending Colon: Normal  
Splenic flexure: Normal  
Transverse Colon: Normal  
Hepatic flexure: Normal  
Ascending Colon: Normal  
Appendiceal Orifice: Normal  
Cecum: Normal  
Terminal ileum: Normal

POST-DIAGNOSTIC

K552 Angiodysplasia of Colon  
K573 Diverticulitis/Diverticulosis/Diverticulum

PROCEDURE

4523 Colonoscopy

COMPLICATION : None Complication

ESTIMATED BLOOD LOSS : N/A

BLOOD TRANSFUSION : N/A

PLAN : N/A

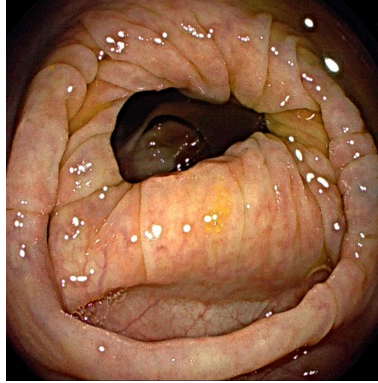

[1]

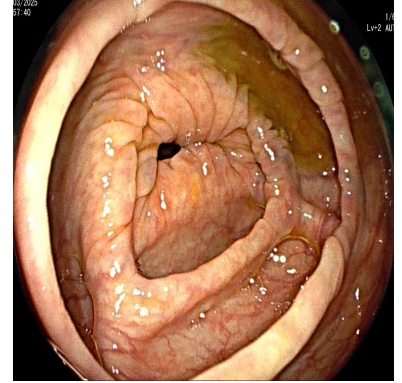

[2]

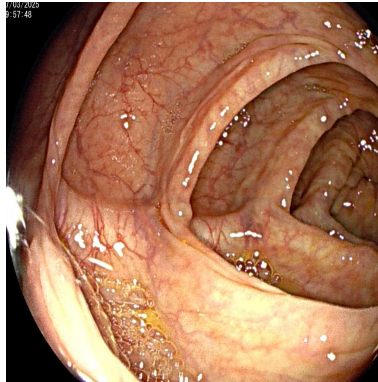

[3]

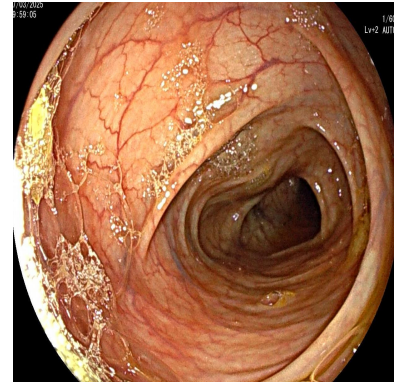

[4]

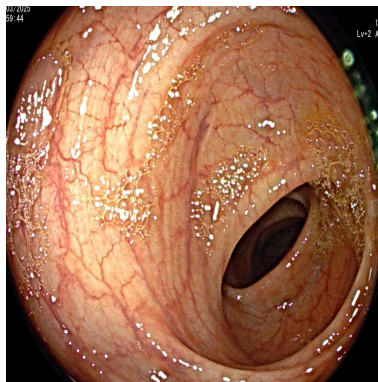

[5]

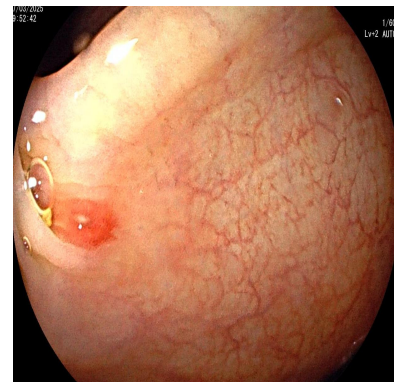

[6]

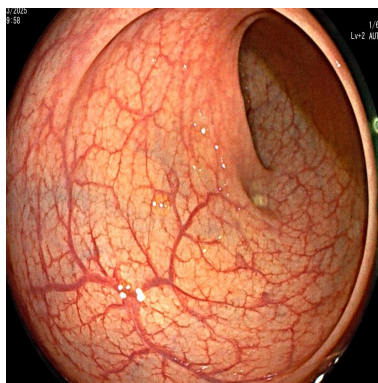

[7]

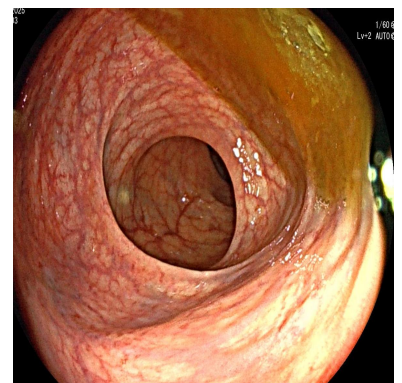

[8]

Signature

พ.ท.กฤษฎา วิระเสถียร

Reported by EndoCAPTURE