



โรงพยาบาลไทย

707 ถ. สุรนารายณ์ ตำบล ไทย
อำเภอ ไทย นครราชสีมา 30220

HN : 0065358

Name : นางจวน ทิวสันเทียะ

Age : 01-01-1965 (60 ปี)

Operation Date : 17-03-2568 10:59:16

Treatment Coverage :

AN :

Gender: Female

Location :

โครงการคัดกรองมะเร็งลำไส้

(Colonoscopy Screening)

Screening Report (Colonoscopy)

ENDOSCOPIST

พ.ญ.วิษุตา กลมอ่อน

ASSISTANTS

N/A

ATTENDENT

PATIENT IN: 10:59:16

OPERATION TIME : 10:59:16 - 11:08:36 (9 Minutes)

WITHDRAWAL TIME : - 11:08:36 (668 Minutes)

INSERTION TIME : 10:59:16 - 00000000 (659 Minutes)

PLACE :

ENDOSCOPE USED : medica SN 00000 [medica]

BRIEF HISTORY : FOBT positive

INDICATION : CRC screening

ANESTHESIA : Topical

MEDICATION : Dormicum
Pethidine

PRE-DIAGNOSTIC : LGIB

BOWEL PREPARATION : Excellent

TECHNIQUE : None

FINDINGS:

Anal canal:	Normal
Rectum:	Normal
Sigmoid Colon:	Normal
Descending Colon:	Normal
Splenic flexure:	Normal
Transverse Colon:	Normal
Hepatic flexure:	Normal
Ascending Colon:	Normal
Appendiceal Orifice:	Normal
Cecum:	Normal
Terminal ileum:	Normal

POST-DIAGNOSTIC

Normal Colonoscopy

PROCEDURE

4523 Colonoscopy

COMPLICATION : None Complication

ESTIMATED BLOOD LOSS : N/A

BLOOD TRANSFUSION : N/A

PLAN : N/A



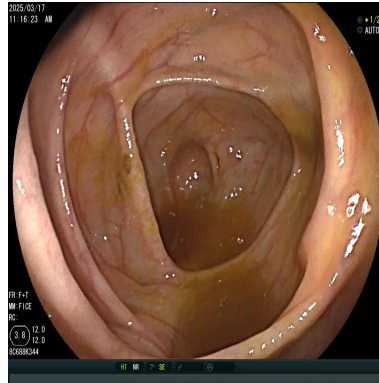

[1]Cecum



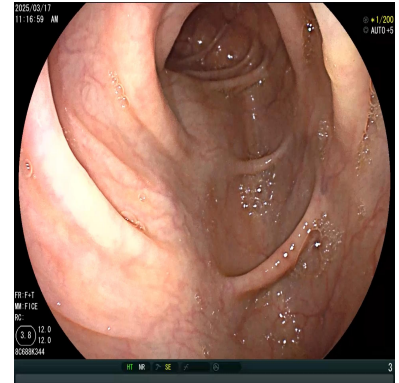

[2]Ascending Colon



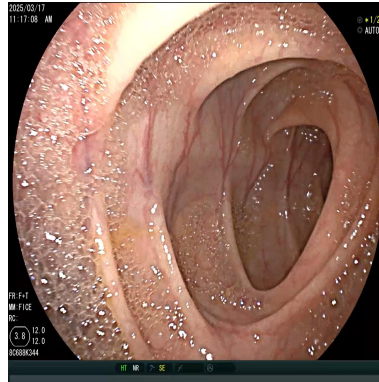

[3]Transverse Colon



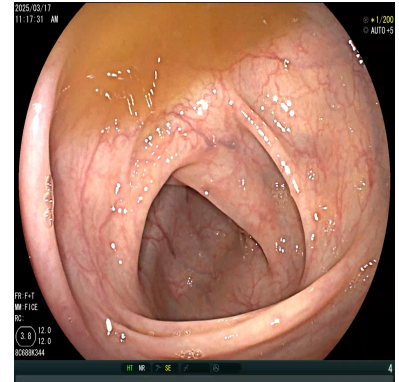

[4]Descending Colon



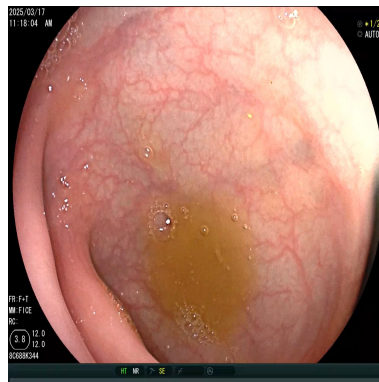

[5]Sigmoid Colon



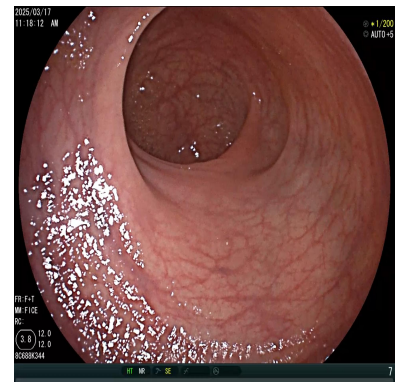

[6]Rectum



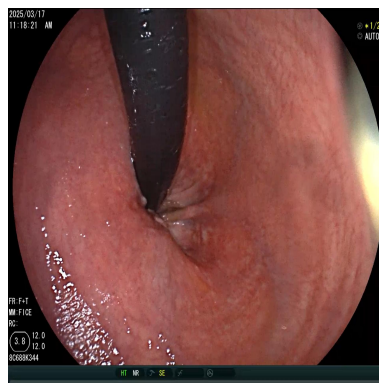

[7]Anal canal

Signature

พ.ญ.วิษุตา กลมอ่อน

Reported by EndoCAPTURE