



โรงพยาบาลไทย

707 ถ. สุนทรายน ตำบล ไทย
อำเภอ ไทย นครราชสีมา 30220

HN : 0065647

Name : นางสมหวัง เจริญสันเทียะ
Age : 01-01-1905 (120 ปี)

AN :

Gender: Female
Location :

โครงการคัดกรองมะเร็งลำไส้
(Colonoscopy Screening)

Operation Date : 17-03-2568 12:11:16
Treatment Coverage :

Screening Report (Colonoscopy)

ENDOSCOPIST

พ.ศพล อิมหมั่นงาน

ASSISTANTS

N/A

ATTENDENT

PATIENT IN: 12:11:16

OPERATION TIME : 12:11:16 - 12:23:45 (12 Minutes)

WITHDRAWAL TIME : - 12:23:45 (743 Minutes)

INSERTION TIME : 12:11:16 - 00000000 (731 Minutes)

PLACE :

ENDOSCOPE USED : medica SN 00000 [medica]

BRIEF HISTORY :

INDICATION : CRC screening

ANESTHESIA : IV sedation

MEDICATION : N/A

PRE-DIAGNOSTIC : None Pre-Diagnosis

BOWEL PREPARATION : Good

TECHNIQUE : None

FINDINGS:

Anal canal:	Normal
Rectum:	Normal
Sigmoid Colon:	Normal
Descending Colon:	Normal
Splenic flexure:	Normal
Transverse Colon:	Normal
Hepatic flexure:	Normal
Ascending Colon:	Normal
Appendiceal Orifice:	Normal
Cecum:	Normal
Terminal ileum:	Normal

POST-DIAGNOSTIC

Normal Colonoscopy

PROCEDURE

4523 Colonoscopy

COMPLICATION : No Immediate Complication

ESTIMATED BLOOD LOSS : N/A

BLOOD TRANSFUSION : N/A

PLAN : N/A

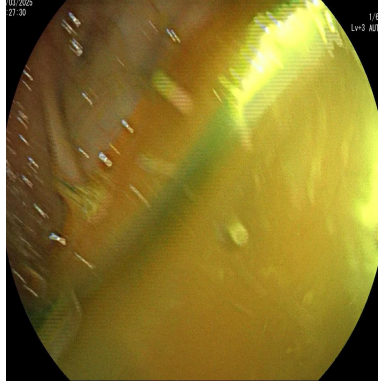

[1]Cecum

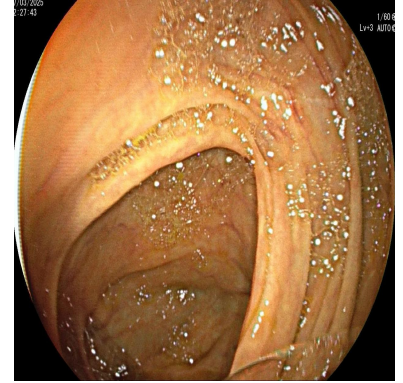

[2]Appendiceal Orifice

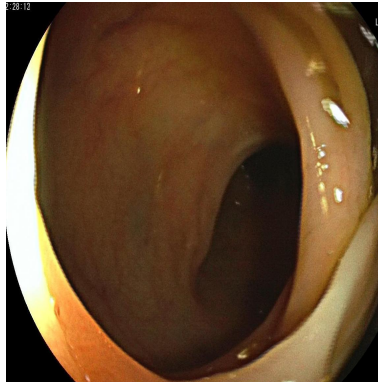

[3]Transverse Colon

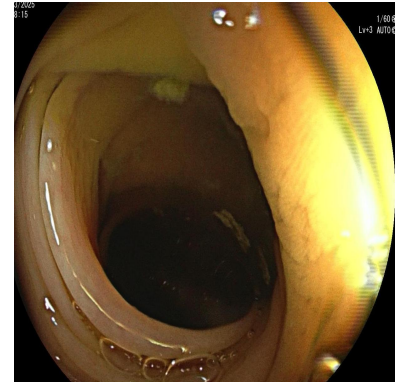

[4]Descending Colon

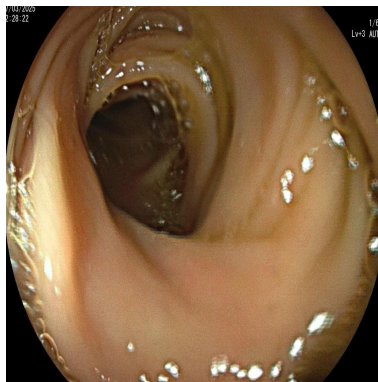

[5]Sigmoid Colon

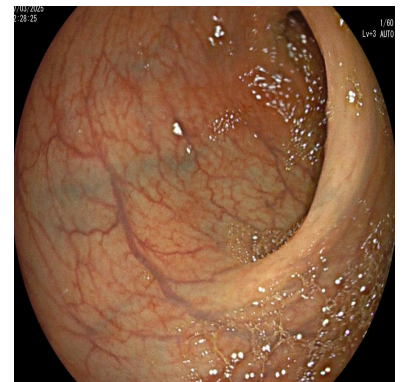

[6]Rectum

Signature _____ พ.ศพล อิมหมั่นงาน

Reported by EndoCAPTURE