



โรงพยาบาลไทย

707 ถ. สุนทรายน ตำบล ไทย  
อำเภอ ไทย นครราชสีมา 30220

HN : 0065647

Name : นางสมหวัง เจริญสันเทียะ  
Age : 01-01-1905 ( 120 ปี )

AN :

Gender: Female  
Location :

โครงการคัดกรองมะเร็งลำไส้  
(Colonoscopy Screening)

Operation Date : 17-03-2568 12:11:16  
Treatment Coverage :

Screening Report (Colonoscopy)

**ENDOSCOPIST**

พ.ศพ. อิมหมื่นงาม

**ASSISTANTS**

N/A

**ATTENDENT**

**PATIENT IN:** 12:11:16

**OPERATION TIME :** 12:11:16 - 12:23:45 ( 12 Minutes )

**WITHDRAWAL TIME :** - 12:23:45 (743 Minutes)

**INSERTION TIME :** 12:11:16 - 00000000 ( 731 Minutes )

**PLACE :**

**ENDOSCOPE USED :** medica SN 00000 [medica]

**BRIEF HISTORY :**

**INDICATION :** CRC screening

**ANESTHESIA :** IV sedation

**MEDICATION :** N/A

**PRE-DIAGNOSTIC :** None Pre-Diagnosis

**BOWEL PREPARATION :** Good

**TECHNIQUE :** None

**FINDINGS:**

Anal canal:	Normal
Rectum:	Normal
Sigmoid Colon:	Normal
Descending Colon:	Normal
Splenic flexure:	Normal
Transverse Colon:	Normal
Hepatic flexure:	Normal
Ascending Colon:	Normal
Appendiceal Orifice:	Normal
Cecum:	Normal
Terminal ileum:	Normal

**POST-DIAGNOSTIC**

Normal Colonoscopy

**PROCEDURE**

4523 Colonoscopy

**COMPLICATION :** No Immediate Complication

**ESTIMATED BLOOD LOSS :** N/A

**BLOOD TRANSFUSION :** N/A

**PLAN :** N/A

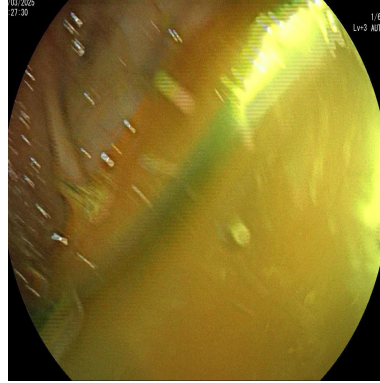

[1]Cecum

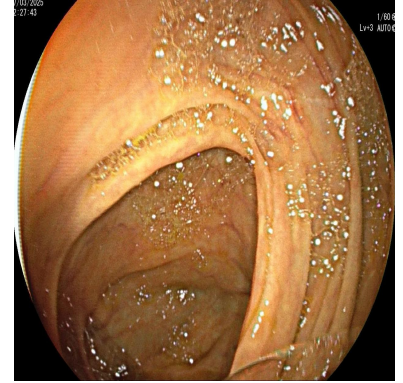

[2]Appendiceal Orifice

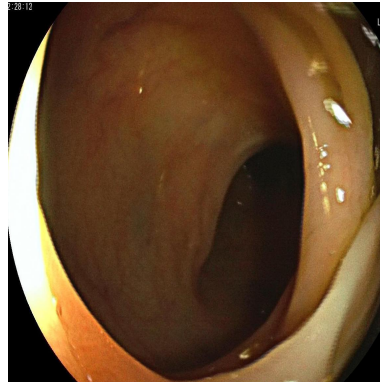

[3]Transverse Colon

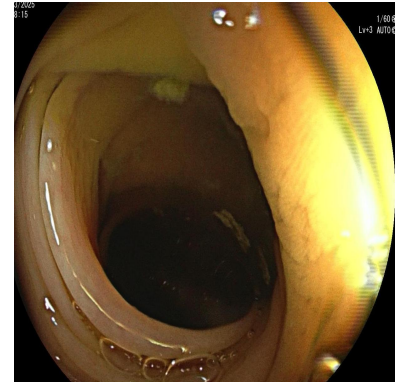

[4]Descending Colon

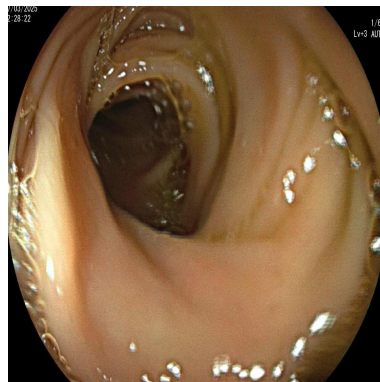

[5]Sigmoid Colon

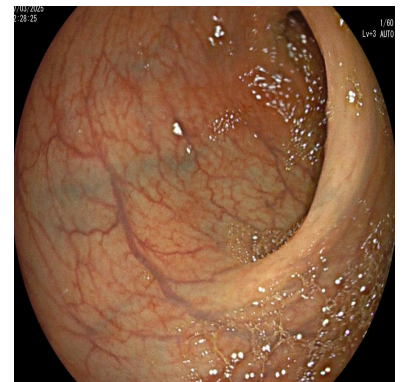

[6]Rectum

Signature

พ.ศพ. อิมหมื่นงาม

Reported by EndoCAPTURE