



โรงพยาบาลในไทย

707 ถ. สุรนารายณ์ ตำบล ในไทย
อำเภอ ในไทย นครราชสีมา 30220

HN : 0066693

Name : นายธำรง ศิริวัฒน์
Age : 01-01-1968 (57 ปี)

Operation Date : 17-03-2568 10:17:25

Treatment Coverage :

AN :

Gender: Male
Location :

โครงการคัดกรองมะเร็งลำไส้
(Colonoscopy Screening)

Screening Report (Colonoscopy)

ENDOSCOPIST

นพ.ทศพล อิมหมั่นงาน

ASSISTANTS

N/A

ATTENDENT

พ.ญ.วิษุตา กลมอ่อน

PATIENT IN: 10:17:25

OPERATION TIME : 10:17:25 - 10:30:54 (13
Minutes)

WITHDRAWAL TIME : - 10:30:54 (630 Minutes)

INSERTION TIME : 10:17:25 - 00000000 (617
Minutes)

PLACE :

ENDOSCOPE USED : medica SN 00000 [medica]

BRIEF HISTORY :

INDICATION : Bowel Habit Change

ANESTHESIA : IV sedation

MEDICATION : N/A

BOWEL PREPARATION : Good

TECHNIQUE : None

FINDINGS:

Rectum: polyp 15 cm from AV

POST-DIAGNOSTIC

K621 Rectal polyp

PROCEDURE

4523 Colonoscopy

COMPLICATION : None Complication

ESTIMATED BLOOD LOSS : N/A

BLOOD TRANSFUSION : N/A

PLAN : N/A



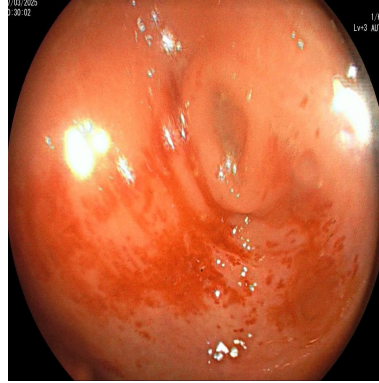

[1]



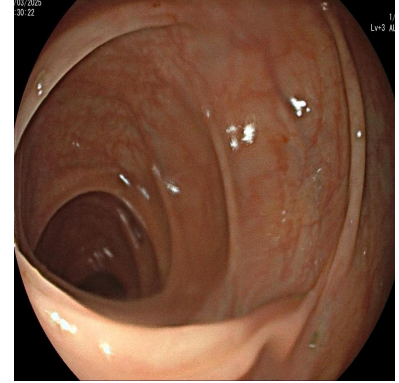

[2]



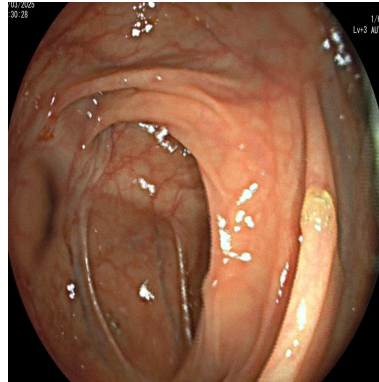

[3]



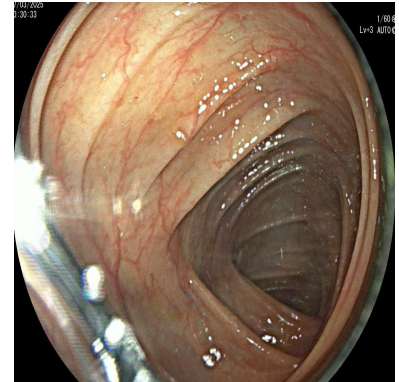

[4]



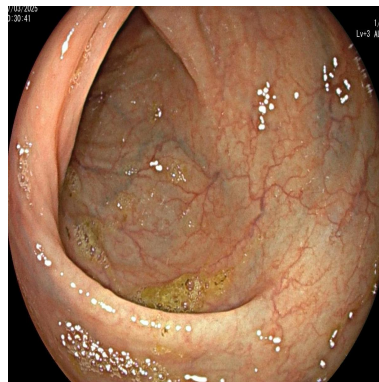

[5]



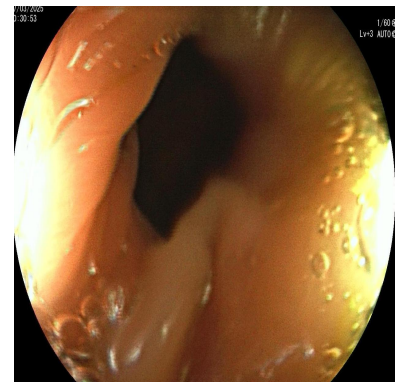

[6]



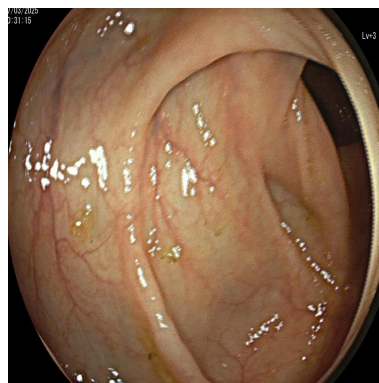

[7]



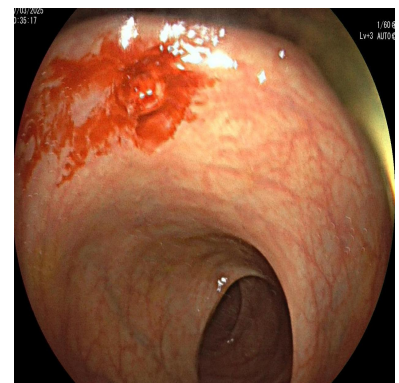

[8]

Signature

นพ.ทศพล อิมหมั่นงาน

Reported by EndoCAPTURE