



โรงพยาบาลโนนไทย

707 ถ. สุรนารายณ์ ตำบล โนนไทย
อำเภอ โนนไทย นครราชสีมา 30220

HN : 0081992

Name : นายเทียง เปิงขุนทด

Age : 01-01-1962 (63 ปี)

Operation Date : 17-03-2568 10:38:24

Treatment Coverage :

AN :

Gender: Male

Location :

โครงการคัดกรองมะเร็งลำไส้

(Colonoscopy Screening)

Screening Report (Colonoscopy)

ENDOSCOPIST

นพ.ศพว อิมหมั่นงาน

ASSISTANTS

N/A

ATTENDENT

PATIENT IN: 10:38:24

OPERATION TIME : 10:38:24 - 10:49:54 (11
Minutes)

WITHDRAWAL TIME : - 10:49:54 (649 Minutes)

INSERTION TIME : 10:38:24 - 00000000 (638
Minutes)

PLACE :

ENDOSCOPE USED : medica SN 00000 [medica]

BRIEF HISTORY :

INDICATION : CRC screening

ANESTHESIA : IV sedation

MEDICATION : N/A

BOWEL PREPARATION : Excellent

TECHNIQUE : None

FINDINGS:

Anal canal:	Normal
Rectum:	Normal
Sigmoid Colon:	Normal
Descending Colon:	Normal
Splenic flexure:	Normal
Transverse Colon:	Normal
Hepatic flexure:	Normal
Ascending Colon:	Normal
Appendiceal Orifice:	Normal
Cecum:	Normal
Terminal ileum:	Normal

POST-DIAGNOSTIC
PROCEDURE

4523 Colonoscopy

COMPLICATION : None Complication

ESTIMATED BLOOD LOSS : N/A

BLOOD TRANSFUSION : N/A

PLAN : N/A



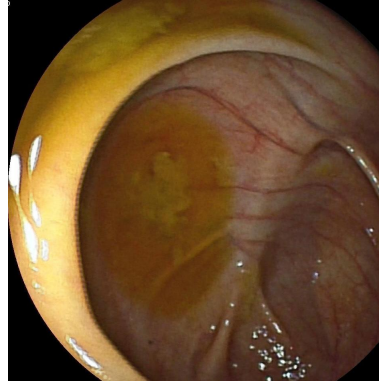

[1]



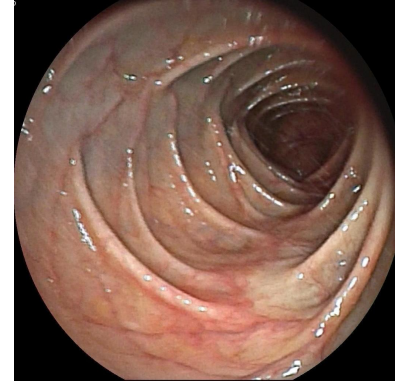

[2]



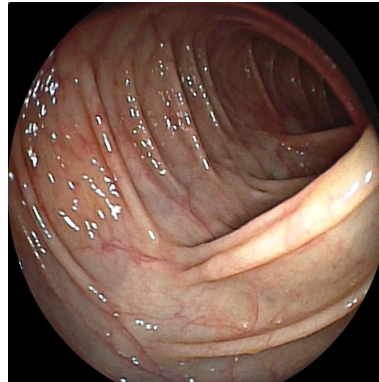

[3]



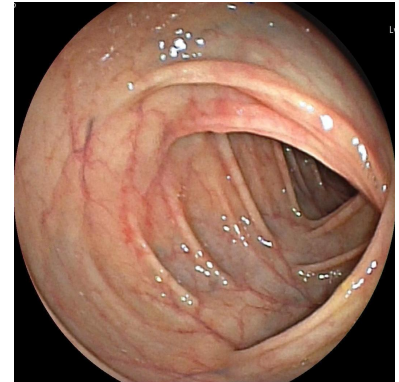

[4]



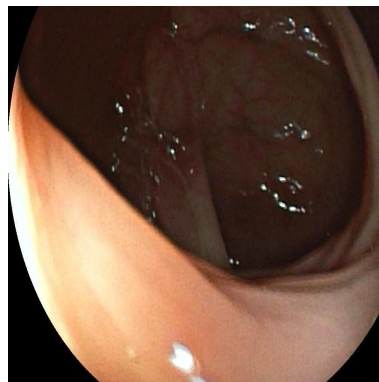

[5]



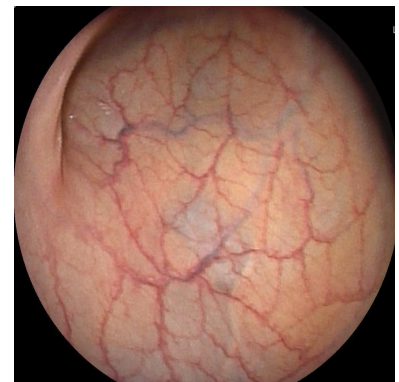

[6]

Signature

นพ.ศพว อิมหมั่นงาน

Reported by EndoCAPTURE