



โรงพยาบาลโนนไทย

707 ถ. สุรนารายณ์ ตำบล โนนไทย  
อำเภอ โนนไทย นครราชสีมา 30220

HN : 0112571

Name : นางสมหมาย อินอ่อน

Age : 01-01-1960 ( 65 ปี )

Operation Date : 17-03-2568 11:13:00

Treatment Coverage :

AN :

Gender: Female

Location :

โครงการคัดกรองมะเร็งลำไส้

(Colonoscopy Screening)

Screening Report (Colonoscopy)

#### ENDOSCOPIST

พ.ญ.วิษชุดา กลมอ่อน

#### ASSISTANTS

N/A

#### ATTENDENT

PATIENT IN: 11:13:00

OPERATION TIME : 11:13:00 - 11:25:24 ( 12 Minutes )

WITHDRAWAL TIME : - 11:25:24 (685 Minutes)

INSERTION TIME : 11:13:00 - 00000000 ( 673 Minutes )

PLACE :

ENDOSCOPE USED : medica SN 00000 [medica]

BRIEF HISTORY : FOBT positive

INDICATION : CRC screening

ANESTHESIA : Topical

MEDICATION : Dormicum  
Pethidine

PRE-DIAGNOSTIC : FOBT positive

BOWEL PREPARATION : Excellent

TECHNIQUE : None

#### FINDINGS:

|                      |             |
|----------------------|-------------|
| Anal canal:          | Normal      |
| Rectum:              | Normal      |
| Sigmoid Colon:       | Normal      |
| Descending Colon:    | Normal      |
| Splenic flexure:     | Normal      |
| Transverse Colon:    | Normal      |
| Hepatic flexure:     | Normal      |
| Ascending Colon:     | Normal      |
| Appendiceal Orifice: | Diverticula |
| Cecum:               | Diverticula |
| Terminal ileum:      | Normal      |

#### POST-DIAGNOSTIC

K573 Diverticulitis/Diverticulosis/Diverticulum  
PROCEDURE

4523 Colonoscopy

COMPLICATION : No Immediate Complication

ESTIMATED BLOOD LOSS : N/A

BLOOD TRANSFUSION : N/A

PLAN : N/A



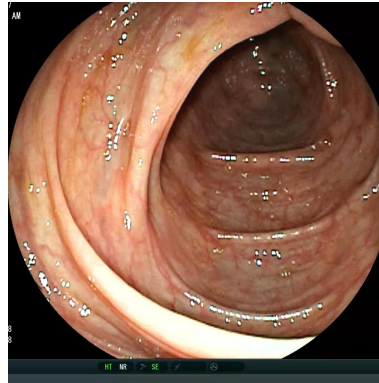

[1]Cecum



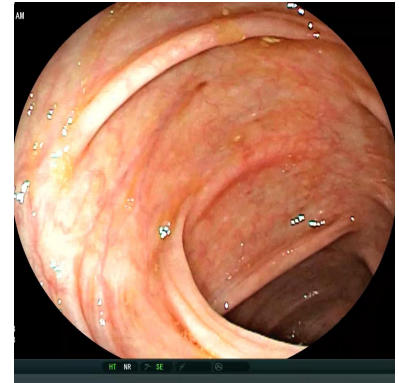

[2]Ascending Colon



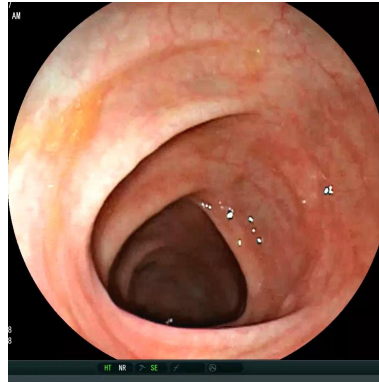

[3]Transverse Colon



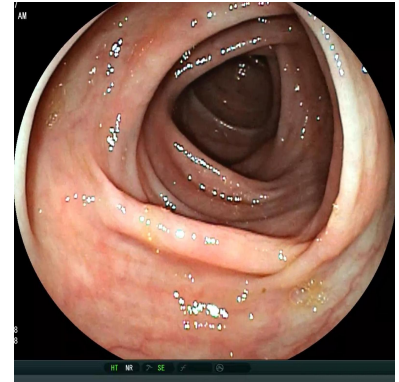

[4]Transverse Colon



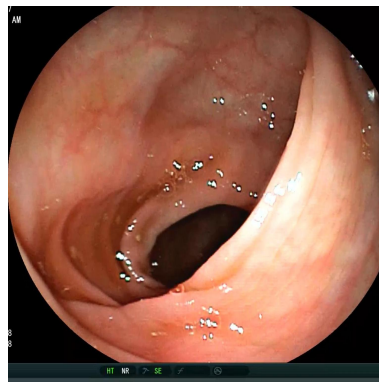

[5]Descending Colon



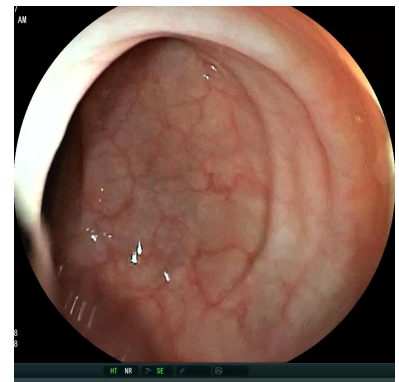

[6]Sigmoid Colon



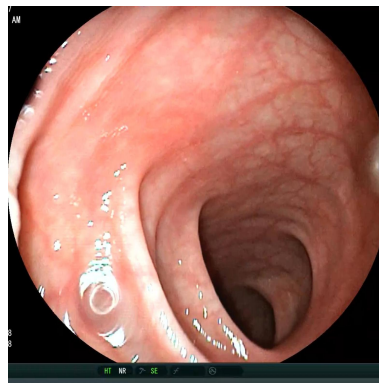

[7]Rectum

Signature

พ.ญ.วิษชุดา กลมอ่อน

Reported by EndoCAPTURE