



โรงพยาบาลโนนไทย

707 ถ. สุรนารายณ์ ตำบล โนนไทย
อำเภอ โนนไทย นครราชสีมา 30220

HN : 0116506

Name : นายทองพูน ชนม์สูงเนิน

Age : 01-01-1968 (57 ปี)

Operation Date : 17-03-2568 09:52:52

Treatment Coverage :

AN :

Gender: Male

Location :

โครงการคัดกรองมะเร็งลำไส้

(Colonoscopy Screening)

Screening Report (Colonoscopy)

ENDOSCOPIST

พ.ญ.วิษชุดา กลมอ่อน

ASSISTANTS

N/A

ATTENDENT

PATIENT IN: 09:52:52

OPERATION TIME : 09:52:52 - 10:01:17 (8 Minutes)

WITHDRAWAL TIME : - 10:01:17 (601 Minutes)

INSERTION TIME : 09:52:52 - 00000000 (592 Minutes)

PLACE :

ENDOSCOPE USED : medica SN 00000 [medica]

BRIEF HISTORY : FOBT positive

INDICATION : CRC screening

ANESTHESIA : Topical

MEDICATION : Dormicum
Pethidine

PRE-DIAGNOSTIC : LGIB

BOWEL PREPARATION : Good

TECHNIQUE : None

FINDINGS:

Anal canal:

Internal hemorrhoid gr 2

Rectum:

Normal

Sigmoid Colon:

Pedunculated polyp size 1 cm at 40 cm from AV --> snare polypectomy

Descending Colon:

Normal

Splenic flexure:

Normal

Transverse Colon:

Normal

Hepatic flexure:

Normal

Ascending Colon:

Normal

Appendiceal Orifice:

Normal

Cecum:

Normal

Terminal ileum:

Normal

POST-DIAGNOSTIC

K635 Colonic polyp

PROCEDURE

4523 Colonoscopy

4542 Polypectomy

SPECIMEN : polyp at 40 cm from AV 1 Bottle

COMPLICATION : No Immediate Complication

ESTIMATED BLOOD LOSS : N/A

BLOOD TRANSFUSION : N/A

PLAN : N/A



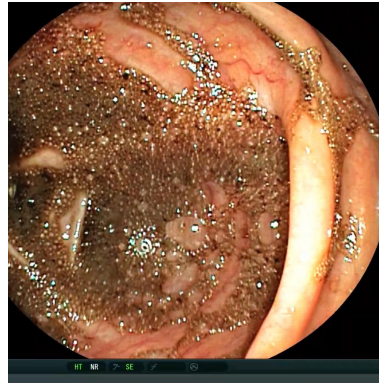

[1]Cecum



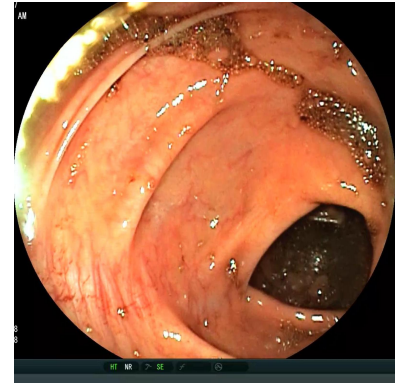

[2]Ascending Colon



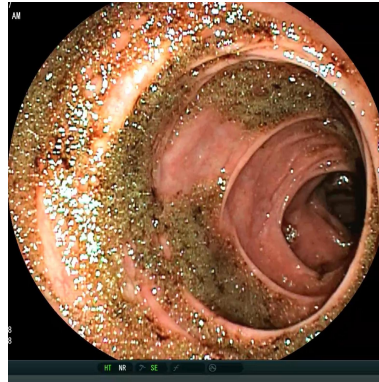

[3]Transverse Colon



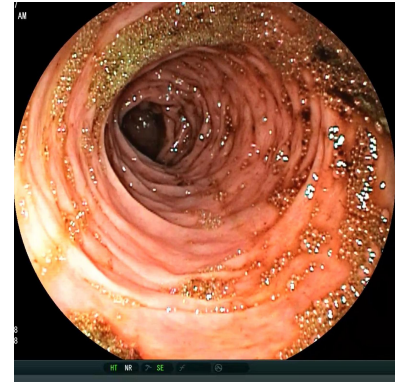

[4]Descending Colon



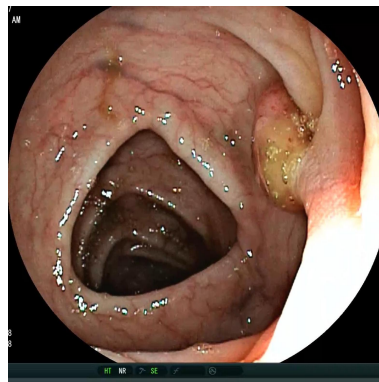

[5]Sigmoid Colon



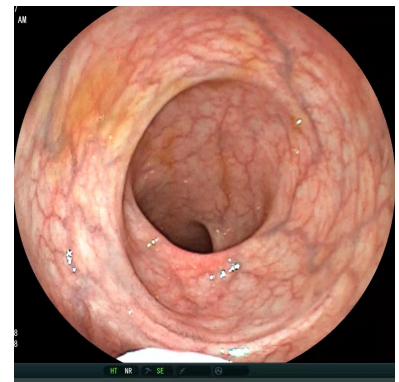

[6]Rectum



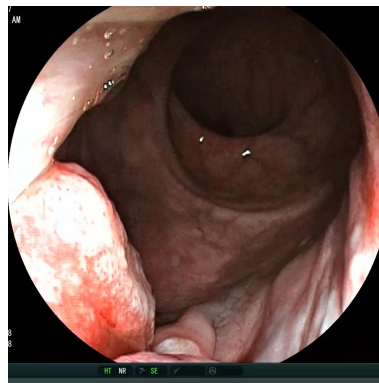

[7]Anal canal

Signature _____ พ.ญ.วิษชุดา กลมอ่อน

Reported by EndoCAPTURE