โรงพยาบาลโนนไทย

707 ถ. สุรนารายณ์ ตำบล โนนไทย
อำเภอ โนนไทย นครราชสีมา 30220

HN : 0116506

Name : นายทองพูน ชนม์สูงเนิน
Age : 01-01-1968 ( 57 ปี )
Operation Date : 17-03-2568 09:52:52
Treatment Coverage :

AN :

Gender: Male
Location :

โครงการคัดกรองมะเร็งลำไส้
(Colonoscopy Screening)
Screening Report (Colonoscopy)

**ENDOSCOPIST**
พ.ญ.วิชชุตา กลมอ่อน

**ASSISTANTS**
N/A

**ATTENDENT**

**PATIENT IN:** 09:52:52
**OPERATION TIME :** 09:52:52 - 10:01:17 ( 8 Minutes )
**WITHDRAWAL TIME :** - 10:01:17 (601 Minutes)
**INSERTION TIME :** 09:52:52 - 00000000 ( 592 Minutes )
**PLACE :**
**ENDOSCOPE USED :** medica SN 00000 [medica]
**BRIEF HISTORY :** FOBT positive
**INDICATION :** CRC screening
**ANESTHESIA :** Topical
**MEDICATION :** Dormicum
Pethidine
**PRE-DIAGNOSTIC :** LGIB
**BOWEL PREPARATION :** Good
**TECHNIQUE :** None
**FINDINGS:**

| | |
|---|---|
| Anal canal: | **Internal hemorrhoid gr 2** |
| Rectum: | **Normal** |
| Sigmoid Colon: | **Pedunculated polyp size 1 cm at 40 cm from AV --> snare polypectomy** |
| Descending Colon: | **Normal** |
| Splenic flexure: | **Normal** |
| Transverse Colon: | **Normal** |
| Hepatic flexure: | **Normal** |
| Ascending Colon: | **Normal** |
| Appendiceal Orifice: | **Normal** |
| Cecum: | **Normal** |
| Terminal ileum: | **Normal** |

**POST-DIAGNOSTIC**
K635 Colonic polyp
**PROCEDURE**
4523 Colonoscopy
4542 Polypectomy
**SPECIMEN :** polyp at 40 cm from AV 1 Bottle
**COMPLICATION :** No Immediate Complication
**ESTIMATED BLOOD LOSS :** N/A
**BLOOD TRANSFUSION :** N/A
**PLAN :** N/A

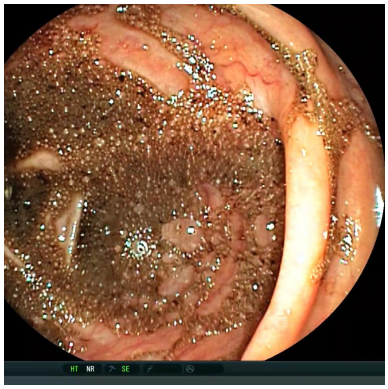
**[1]Cecum**

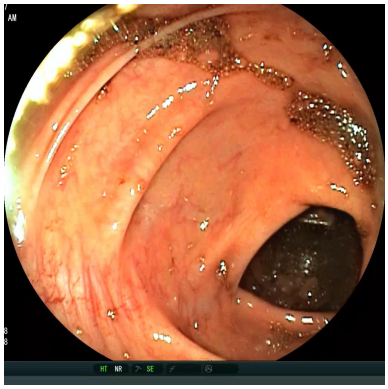
**[2]Ascending Colon**

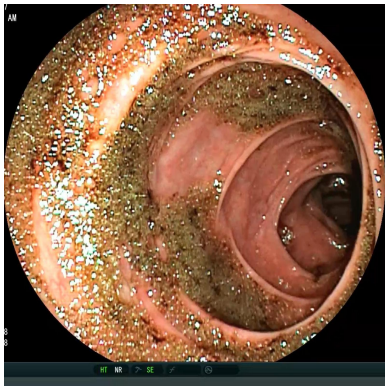
**[3]Transverse Colon**

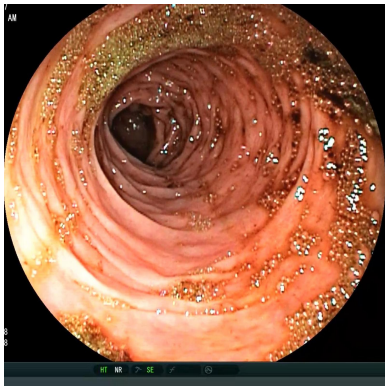
**[4]Descending Colon**

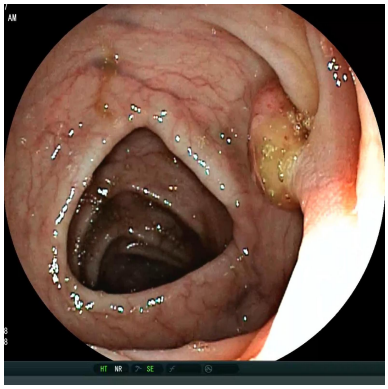
**[5]Sigmoid Colon**

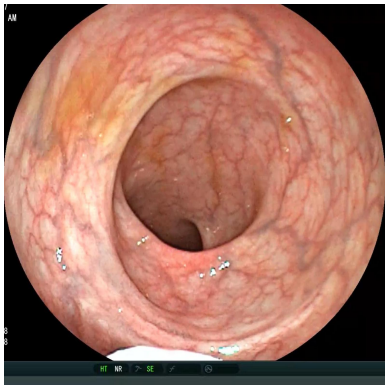
**[6]Rectum**

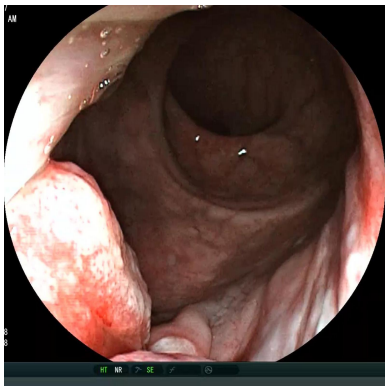
**[7]Anal canal**

**Signature** พ.ญ.วิชชุตา กลมอ่อน **Reported by EndoCAPTURE**