



โรงพยาบาลโนนไทย

707 ถ. สุรนารายณ์ ตำบล โนนไทย
อำเภอ โนนไทย นครราชสีมา 30220

HN : 0145073

Name : น.ส.พิ่ง กวดสันเทียะ

Age : 01-01-1957 (68 ปี)

Operation Date : 17-03-2568 12:39:35

Treatment Coverage :

AN :

Gender: Female

Location :

โครงการคัดกรองมะเร็งลำไส้

(Colonoscopy Screening)

Screening Report (Colonoscopy)

ENDOSCOPIST

พ.ญ.วิษชุดา กลมอ่อน

ASSISTANTS

N/A

ATTENDENT

PATIENT IN: 12:39:35

OPERATION TIME : 12:39:35 - 13:00:51 (21
Minutes)

WITHDRAWAL TIME : - 13:00:51 (780 Minutes)

INSERTION TIME : 12:39:35 - 00000000 (759
Minutes)

PLACE :

ENDOSCOPE USED : medica SN 00000 [medica]

BRIEF HISTORY : FOBT positive

INDICATION : CRC screening

ANESTHESIA : Topical

MEDICATION : Dormicum
Pethidine

PRE-DIAGNOSTIC : FOBT positive

BOWEL PREPARATION : Excellent

TECHNIQUE : None

FINDINGS:

Anal canal: Normal

Rectum: Normal

Sigmoid Colon: Pedunculate polyp size
1.5 cm at 20 cm from AV

Descending Colon: Normal

Splenic flexure: Normal

Transverse Colon: N/A

Hepatic flexure: N/A

Ascending Colon: N/A

Appendiceal Orifice: N/A

Cecum: N/A

Terminal ileum: N/A

Incomplete colono due to colonic redundancy

POST-DIAGNOSTIC

K635 Colonic polyp

PROCEDURE

4523 Colonoscopy

4542 Polypectomy

SPECIMEN : Polyp at 20 cm from AV Bottle

COMPLICATION : None Complication

ESTIMATED BLOOD LOSS : N/A

BLOOD TRANSFUSION : N/A

PLAN : N/A



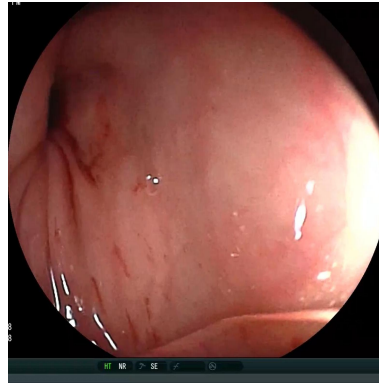

[1]Splenic flexure



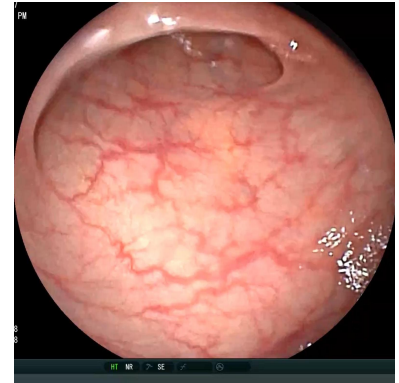

[2]Descending Colon



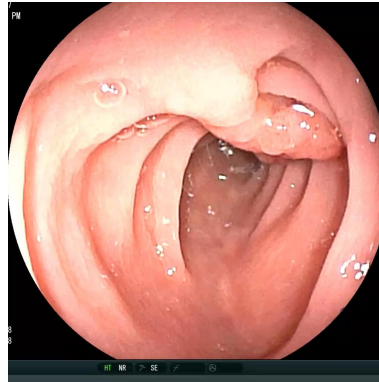

[3]Sigmoid Colon



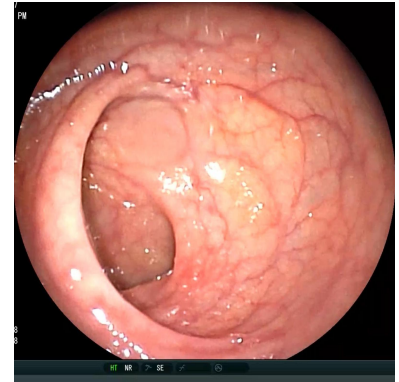

[4]Rectum



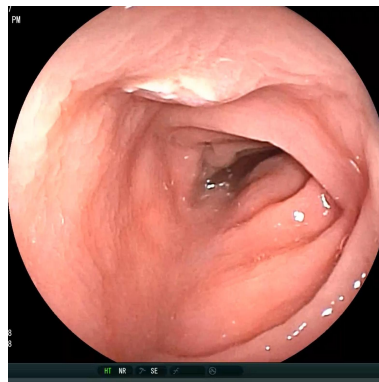

[5]Sigmoid Colon
post polypectomy

Signature

พ.ญ.วิษชุดา กลมอ่อน

Reported by EndoCAPTURE