



โรงพยาบาลสามแฉก

459 หมู่ 13 บ้านหนองมะคำ ตำบลสามแฉก อำเภอลำดวน จังหวัดสุรินทร์ 30290

HN : 500003097

Name : นางสาวสมหมาย มุ่งกลาง

Gender : หญิง

Age : 74 ปี

Operation Date : 09-06-2568 (09:57:06)

โครงการคัดกรองมะเร็งลำไส้ (Colonoscopy Screening)

Screening Report (Colonoscopy)

ENDOSCOPIST

พญ.พนิดา เพียรซ์

ASSISTANTS

N/A

ATTENDENT

PATIENT IN: 09:57:06

OPERATION TIME : 09:57:06 - 10:05:49 (8 Minutes)

WITHDRAWAL TIME :

INSERTION TIME :

PLACE :

ENDOSCOPE USED : medica SN 00000 [medica]

BRIEF HISTORY :

INDICATION : Fit Positive

ANESTHESIA : IV sedation

MEDICATION : N/A

BOWEL PREPARATION : Good

TECHNIQUE : None

FINDINGS:

Anal canal:

Unremarkable

Rectum:

Unremarkable

Sigmoid Colon:

polyp 5 mm , 20 cm from AV s/p polypectomy

Descending Colon:

Unremarkable

Splenic flexure:

Unremarkable

Transverse Colon:

Unremarkable

Hepatic flexure:

Unremarkable

Ascending Colon:

Unremarkable

Appendiceal Orifice:

Unremarkable

Cecum:

Unremarkable

Terminal ileum:

Unremarkable

POST-DIAGNOSTIC

K635 Colonic polyp

PROCEDURE

4523 Colonoscopy

4542 Polypectomy

COMPLICATION : None Complication

ESTIMATED BLOOD LOSS : N/A

BLOOD TRANSFUSION : N/A

PLAN : N/A



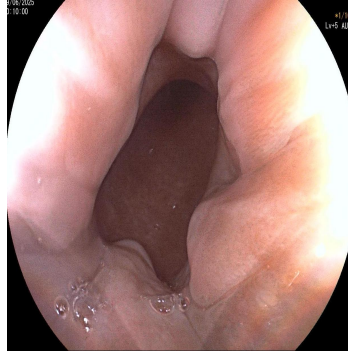

[1]Anal canal



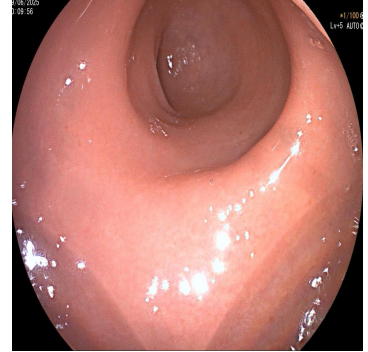

[2]Rectum



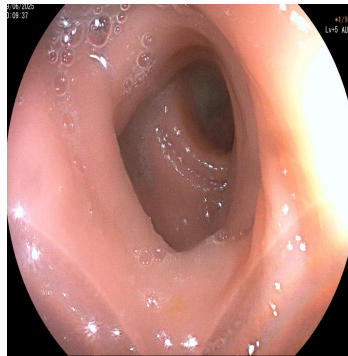

[3]Sigmoid Colon



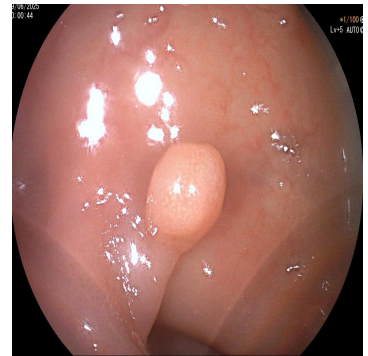

[4]Sigmoid Colon



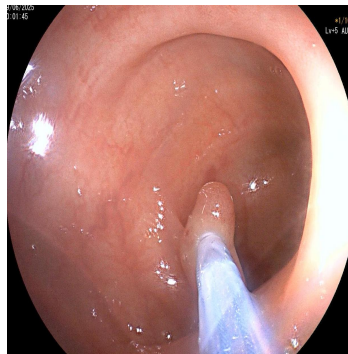

[5]Sigmoid Colon



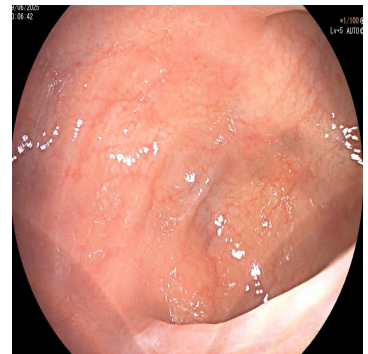

[6]Splenic flexure



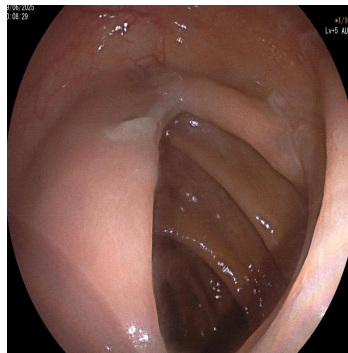

[7]Transverse Colon



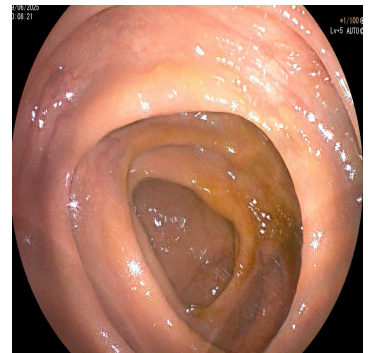

[8]Cecum

Signature

พญ.พนิดา เพียรซ์

Reported by EndoCAPTURE