



โรงพยาบาลสามแสง

459 หมู่ 13 บ้านหนองมะคำ ตำบลสามแสง อำเภอลำดวน
นครศรีธรรมราช 80290

HN : 500004796

Name : นางสาวสมหมาย เกิดกลาง

Gender : หญิง

Age : 68 ปี

Operation Date : 10-06-2568 (11:35:00)

โครงการคัดกรองมะเร็งลำไส้ (Colonoscopy Screening)

Screening Report (Colonoscopy)

ENDOSCOPIST

พญ.พณิตา เพียรรัช

ASSISTANTS

N/A

ATTENDENT

PATIENT IN: 11:35:00

OPERATION TIME : 11:35:00 - 11:44:34 (9 Minutes)

WITHDRAWAL TIME :

INSERTION TIME :

PLACE :

ENDOSCOPE USED : medica SN 00000 [medica]

BRIEF HISTORY :

INDICATION : Fit Positive

ANESTHESIA : IV sedation

MEDICATION : N/A

BOWEL PREPARATION : None

TECHNIQUE : None

FINDINGS:

Anal canal:

Unremarkable

Rectum:

Unremarkable

Sigmoid Colon:

Unremarkable

Descending Colon:

Unremarkable

Splenic flexure:

Unremarkable

Transverse Colon:

Unremarkable

Hepatic flexure:

Unremarkable

Ascending Colon:

Unremarkable

Appendiceal Orifice:

Unremarkable

Cecum:

Unremarkable

Terminal ileum:

Unremarkable

POST-DIAGNOSTIC

Normal Colonoscopy

PROCEDURE

4523 Colonoscopy

COMPLICATION : None Complication

ESTIMATED BLOOD LOSS : N/A

BLOOD TRANSFUSION : N/A

PLAN : N/A



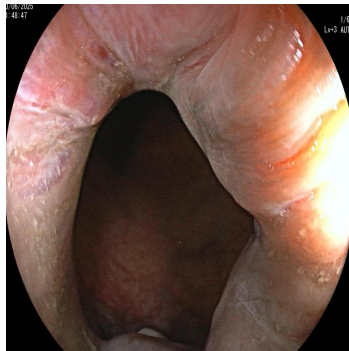

[1]Anal canal



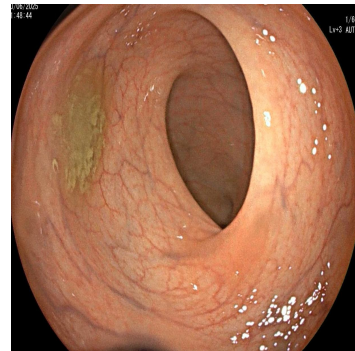

[2]Rectum



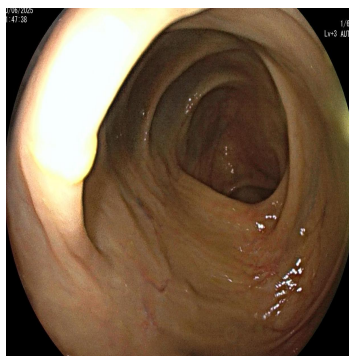

[3]Sigmoid Colon



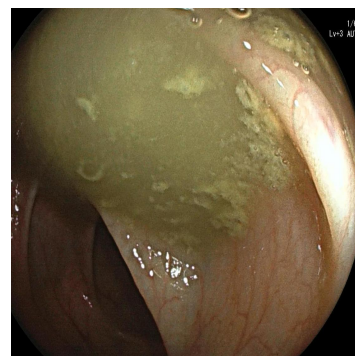

[4]Descending Colon



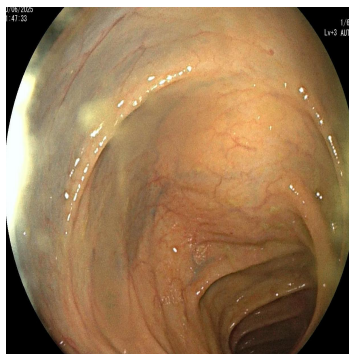

[5]Splenic flexure



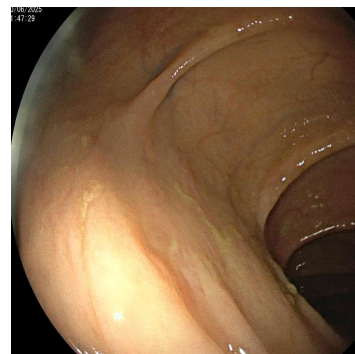

[6]Transverse Colon



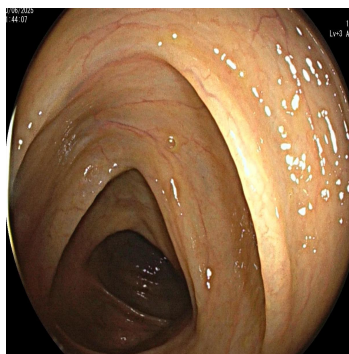

[7]Hepatic flexure



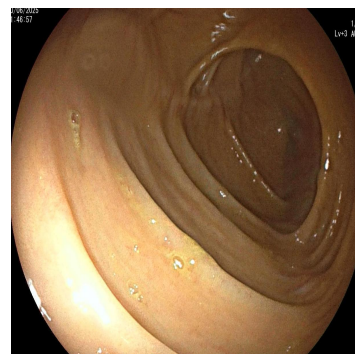

[8]Cecum

Signature

พญ.พณิตา เพียรรัช

Reported by EndoCAPTURE