



โรงพยาบาลสามแฉกแสง

459 หมู่ 13 บ้านหนองมะคำ ตำบลสามแฉกแสง อำเภอลำดวน
นครศรีธรรมราช 90290

HN : 500005597

Name : นางละมัย จงเย็นกลาง

Gender : หญิง

Age : 56 ปี

Operation Date : 09-06-2568 (09:45:00)

โครงการคัดกรองมะเร็งลำไส้ (Colonoscopy Screening)

Screening Report (Colonoscopy)

ENDOSCOPIST

พ.ญ.วิษชุดา กลมอ่อน

ASSISTANTS

N/A

ATTENDENT

PATIENT IN: 09:45:00

OPERATION TIME : 09:45:00 - 09:54:00 (9 Minutes)

WITHDRAWAL TIME :

INSERTION TIME :

PLACE : Station 1

ENDOSCOPE USED : medica SN 00000 [medica]

BRIEF HISTORY : FOBT positive

INDICATION : CRC screening

ANESTHESIA : Topical

MEDICATION : Dormicum
Fentanyl

PRE-DIAGNOSTIC : LGIB

BOWEL PREPARATION : Excellent

TECHNIQUE : None

FINDINGS:

Anal canal:	Mixed hemorrhoid
Rectum:	Normal
Sigmoid Colon:	Normal
Descending Colon:	Normal
Splenic flexure:	Normal
Transverse Colon:	Normal
Hepatic flexure:	Normal
Ascending Colon:	Normal
Appendiceal Orifice:	Normal
Cecum:	Normal
Terminal ileum:	Normal

POST-DIAGNOSTIC

I841 External hemorrhoids without complication

PROCEDURE

4523 Colonoscopy

COMPLICATION : No Immediate Complication

ESTIMATED BLOOD LOSS : N/A

BLOOD TRANSFUSION : N/A

PLAN : N/A



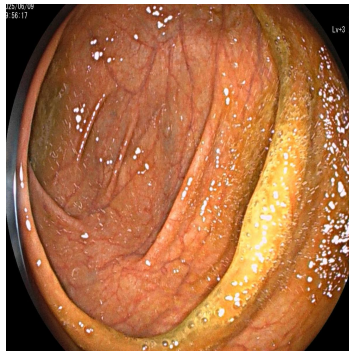

[1]Cecum



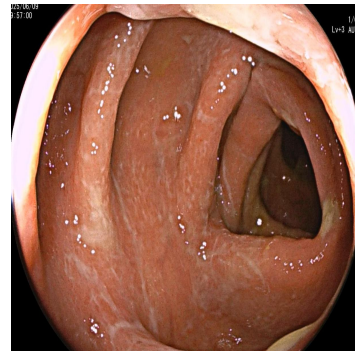

[2]Ascending Colon



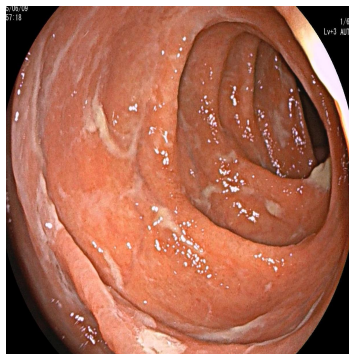

[3]Transverse Colon



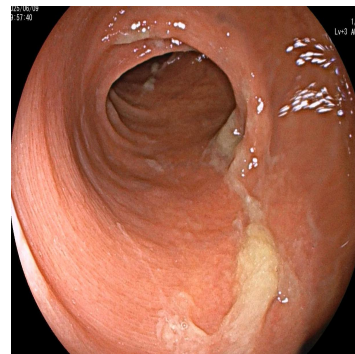

[4]Descending Colon



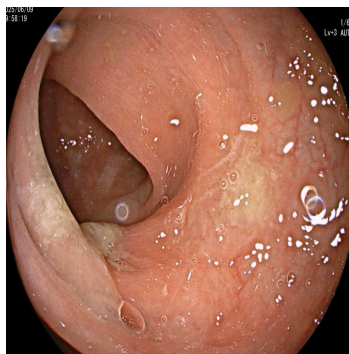

[5]Sigmoid Colon



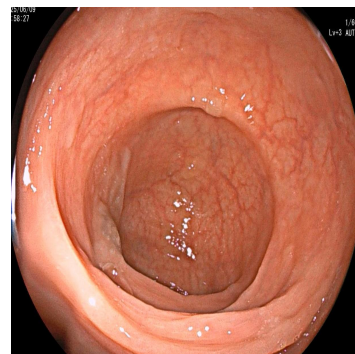

[6]Sigmoid Colon



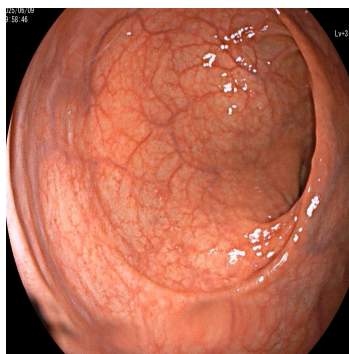

[7]Rectum



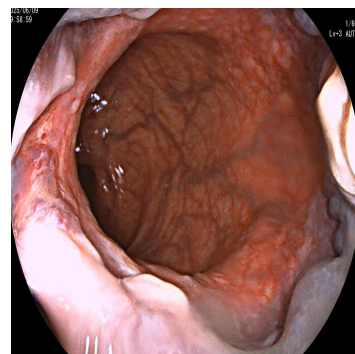

[8]Anal canal

Signature

พ.ญ.วิษชุดา กลมอ่อน

Reported by EndoCAPTURE