



โรงพยาบาลสามเสง

459 หมู่ 13 บ้านหนองมะคำ ตำบลสามเสง อำเภอลำทะเมนชัย
นครราชสีมา 30290

HN : 500005811

Name : นายอภัย ผลกลาง

Gender : ชาย

Age : 63 ปี

Operation Date : 09-06-2568 (13:08:52)

โครงการคัดกรองมะเร็งลำไส้ (Colonoscopy Screening)

Screening Report (Colonoscopy)

ENDOSCOPIST

นพ.อรรถพร ปฏินวงศ์ไพศาล

ASSISTANTS

N/A

ATTENDENT

PATIENT IN: 13:08:52

OPERATION TIME : 13:08:52 - 13:15:36 (6 Minutes)

WITHDRAWAL TIME :

INSERTION TIME :

PLACE :

ENDOSCOPE USED : medica SN 00000 [medica]

BRIEF HISTORY : FIT+

INDICATION : Fit Positive

ANESTHESIA : IV sedation

MEDICATION : N/A

PRE-DIAGNOSTIC : FIT+

BOWEL PREPARATION : Excellent

TECHNIQUE : None

FINDINGS:

Anal canal:	Normal
Rectum:	Normal
Sigmoid Colon:	Normal
Descending Colon:	Normal
Splenic flexure:	Normal
Transverse Colon:	Normal
Hepatic flexure:	Normal
Ascending Colon:	Normal
Appendiceal Orifice:	Normal
Cecum:	Normal
Terminal ileum:	Normal

POST-DIAGNOSTIC

Normal Colonoscopy

PROCEDURE

4523 Colonoscopy

COMPLICATION : No Immediate Complication

ESTIMATED BLOOD LOSS : N/A

BLOOD TRANSFUSION : N/A

PLAN : N/A



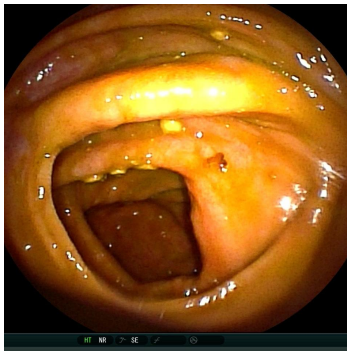

[1]Cecum



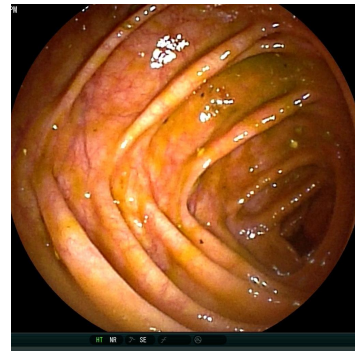

[2]Hepatic flexure



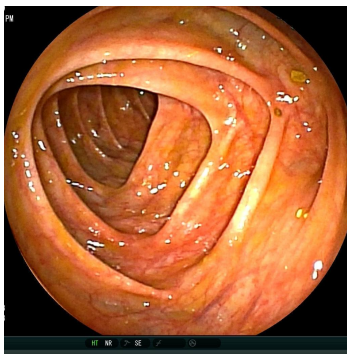

[3]Transverse Colon



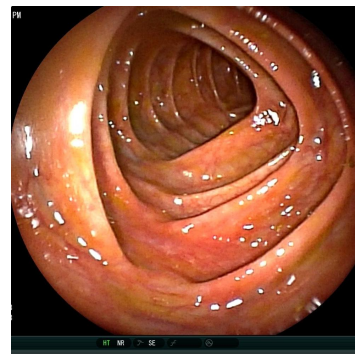

[4]Transverse Colon



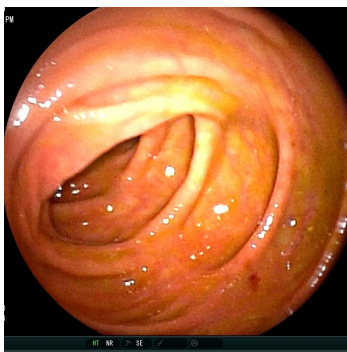

[5]Splenic flexure



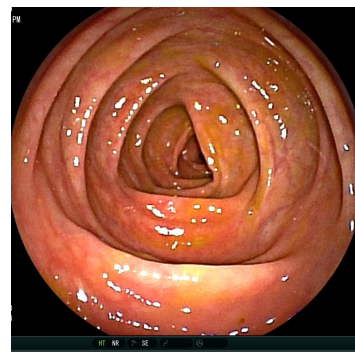

[6]Descending Colon



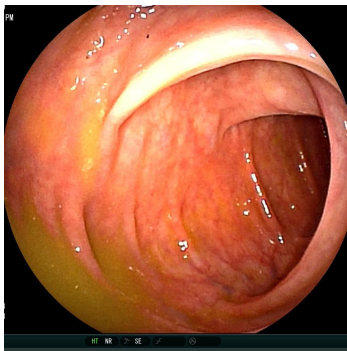

[7]Sigmoid Colon



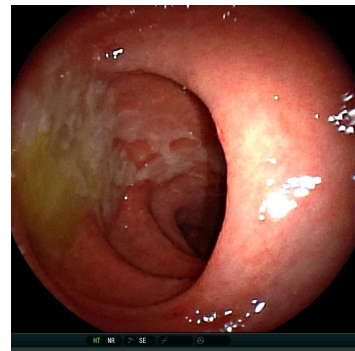

[8]Rectum

Signature

นพ.อรรถพร ปฏินวงศ์ไพศาล

Reported by EndoCAPTURE