



โรงพยาบาลวชิรพยาบาล

459 หมู่ 13 บ้านหนองมะคำ ตำบลวชิรพยาบาล อำเภอวชิรพยาบาล
นครราชสีมา 30290

HN : 50005859

Name : นางสาวพร เอนสิทธิ์

Gender : หญิง

Age : 70 ปี

Operation Date : 10-06-2568 (09:24:06)

โครงการคัดกรองมะเร็งลำไส้ (Colonoscopy Screening)

Screening Report (Colonoscopy)

ENDOSCOPIST

พญ.วรัณพร ศุภกรกิจ

ASSISTANTS

N/A

ATTENDENT

PATIENT IN: 09:24:06

OPERATION TIME : 09:24:06 - 09:44:12 (20 Minutes)

WITHDRAWAL TIME :

INSERTION TIME :

PLACE :

ENDOSCOPE USED : medica SN 00000 [medica]

BRIEF HISTORY : Screening colonoscope

INDICATION : CRC screening

ANESTHESIA : Topical

MEDICATION : N/A

PRE-DIAGNOSTIC : Screening colonoscope

BOWEL PREPARATION : Excellent

TECHNIQUE : None

FINDINGS:

Anal canal:

Normal

Rectum:

Normal

Sigmoid Colon:

1 polyp at 20 cm from AV -
> polypectomy

Descending Colon:

Normal

Splenic flexure:

Normal

Transverse Colon:

Normal

Hepatic flexure:

Normal

Ascending Colon:

Normal

Appendiceal Orifice:

Normal

Cecum:

Normal

Terminal ileum:

Normal

POST-DIAGNOSTIC

K635 Colonic polyp

PROCEDURE

4523 Colonoscopy

4542 Polypectomy

COMPLICATION : No Immediate Complication

ESTIMATED BLOOD LOSS : 0 ml.

BLOOD TRANSFUSION : N/A

PLAN : N/A

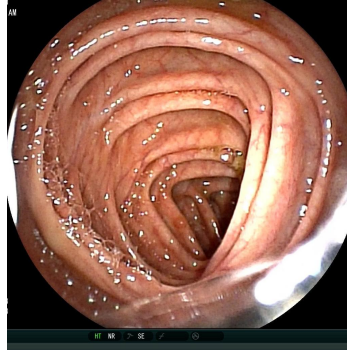

[1]

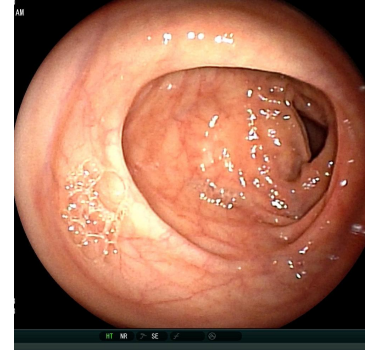

[2]

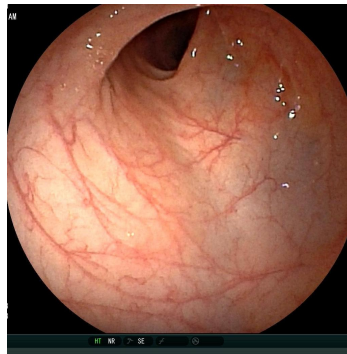

[3]

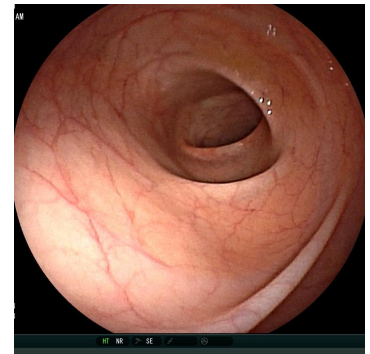

[4]

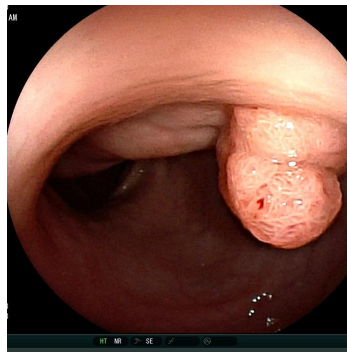

[5]

Signature

พญ.วรัณพร ศุภกรกิจ

Reported by EndoCAPTURE