



โรงพยาบาลสามแสน

459 หมู่ 13 บ้านหนองมะค่า ตำบลสามแสน อำเภอสามแสน  
นครราชสีมา 30290

HN : 500011107

Name : น.ส.สิริพร พิมพ์บุรุษ

Gender : หญิง

Age : 29 ปี

Operation Date : 09-06-2568 (12:23:53)

## โครงการคัดกรองมะเร็งลำไส้ (Colonoscopy Screening)

### Screening Report (Colonoscopy)

#### ENDOSCOPIST

พ.ญ.วิษุตา กลมอ่อน

#### ASSISTANTS

N/A

#### ATTENDENT

PATIENT IN: 12:23:53

OPERATION TIME : 12:23:53 - 12:30:33 ( 6 Minutes )

WITHDRAWAL TIME :

INSERTION TIME :

PLACE : Station 1

ENDOSCOPE USED : medica SN 00000 [medica]

BRIEF HISTORY : FOBT positive

INDICATION : CRC screening

ANESTHESIA : IV sedation

MEDICATION : Diazepam

Pethidine

PRE-DIAGNOSTIC : LGIB

BOWEL PREPARATION : Excellent

TECHNIQUE : None

#### FINDINGS:

|                      |        |
|----------------------|--------|
| Anal canal:          | Normal |
| Rectum:              | Normal |
| Sigmoid Colon:       | Normal |
| Descending Colon:    | Normal |
| Splenic flexure:     | Normal |
| Transverse Colon:    | Normal |
| Hepatic flexure:     | Normal |
| Ascending Colon:     | Normal |
| Appendiceal Orifice: | Normal |
| Cecum:               | Normal |
| Terminal ileum:      | Normal |

#### POST-DIAGNOSTIC

Normal Colonoscopy

#### PROCEDURE

4523 Colonoscopy

COMPLICATION : No Immediate Complication

ESTIMATED BLOOD LOSS : N/A

BLOOD TRANSFUSION : N/A

PLAN : N/A



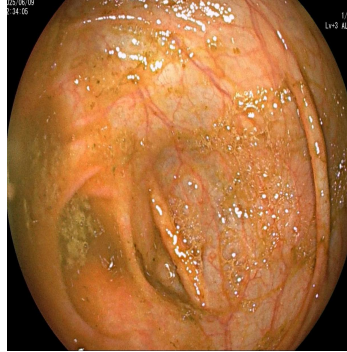

[1]Cecum



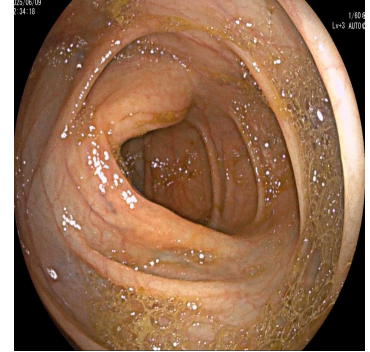

[2]Ascending Colon



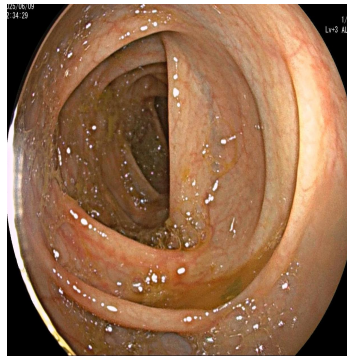

[3]Transverse Colon



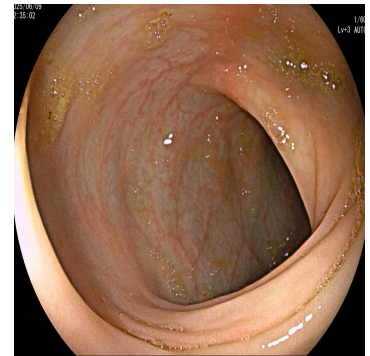

[4]Descending Colon



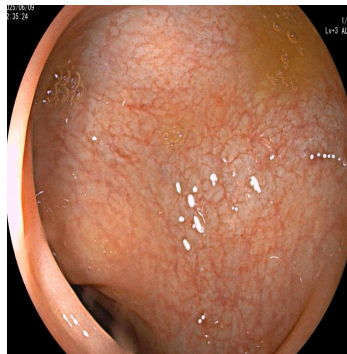

[5]Sigmoid Colon



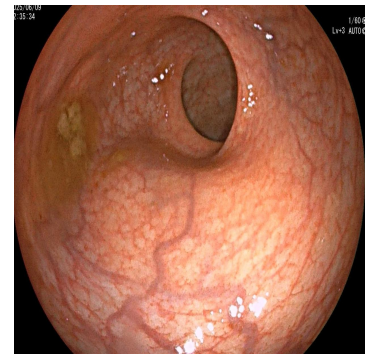

[6]Rectum

Signature

พ.ญ.วิษุตา กลมอ่อน

Reported by EndoCAPTURE