



โรงพยาบาลสามแฉกแสง

459 หมู่ 13 บ้านหนองมะคำ ตำบลสามแฉกแสง อำเภอลำดวน
นครศรีธรรมราช 80290

HN : 500015284

Name : นายสวงศ์ จันทร์กลาง

Gender : ชาย

Age : 57 ปี

Operation Date : 09-06-2568 (11:55:37)

โครงการคัดกรองมะเร็งลำไส้ (Colonoscopy Screening)

Screening Report (Colonoscopy)

ENDOSCOPIST

พ.ญ.วิษุตา กลมอ่อน

ASSISTANTS

N/A

ATTENDENT

PATIENT IN: 11:55:37

OPERATION TIME : 11:55:37 - 12:01:13 (5 Minutes)

WITHDRAWAL TIME :

INSERTION TIME :

PLACE : Station 1

ENDOSCOPE USED : medica SN 00000 [medica]

BRIEF HISTORY : FOBT positive

INDICATION : CRC screening

ANESTHESIA : IV sedation

MEDICATION : Diazepam

Pethidine

PRE-DIAGNOSTIC : LGIB

BOWEL PREPARATION : Good

TECHNIQUE : None

FINDINGS:

Anal canal:	Normal
Rectum:	Normal
Sigmoid Colon:	Normal
Descending Colon:	Normal
Splenic flexure:	Normal
Transverse Colon:	Diverticula
Hepatic flexure:	Normal
Ascending Colon:	Normal
Appendiceal Orifice:	Normal
Cecum:	Normal
Terminal ileum:	Normal

POST-DIAGNOSTIC

Diverticulum

PROCEDURE

4523 Colonoscopy

COMPLICATION : No Immediate Complication

ESTIMATED BLOOD LOSS : N/A

BLOOD TRANSFUSION : N/A

PLAN : N/A



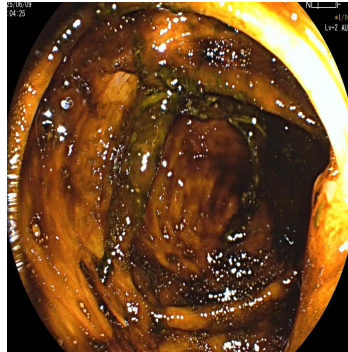

[1]Cecum



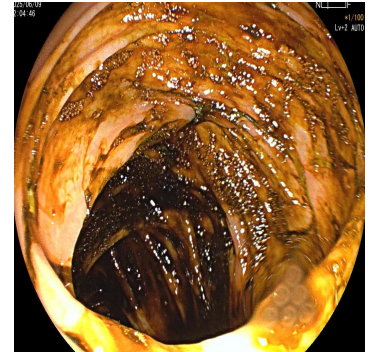

[2]Ascending Colon



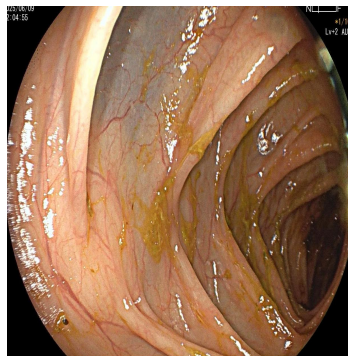

[3]Hepatic flexure



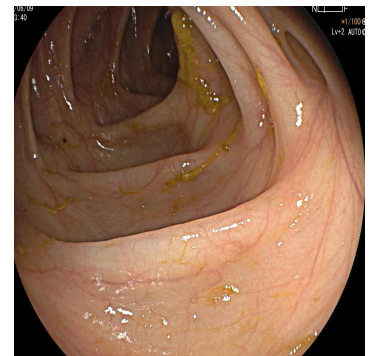

[4]Transverse Colon



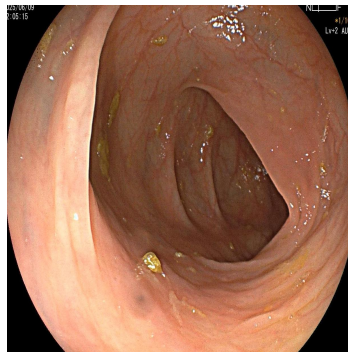

[5]Descending Colon



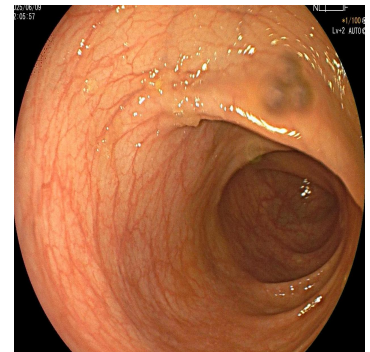

[6]Sigmoid Colon



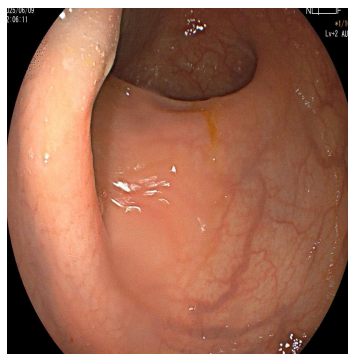

[7]Rectum



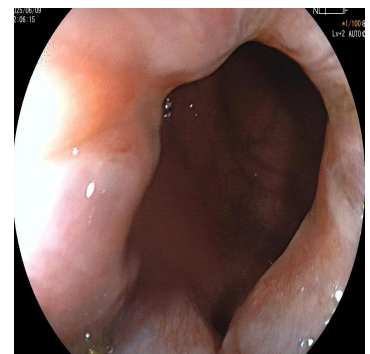

[8]Anal canal

Signature _____ พ.ญ.วิษุตา กลมอ่อน

Reported by EndoCAPTURE