



โรงพยาบาลสามแฉกแสง

459 หมู่ 13 บ้านหนองมะคำ ตำบลสามแฉกแสง อำเภอลำดวน
นครศรีธรรมราช 80290

HN : 500019758

Name : นางหนูนาง เขียวนอก

Gender : หญิง

Age : 63 ปี

Operation Date : 09-06-2568 (13:19:48)

โครงการคัดกรองมะเร็งลำไส้ (Colonoscopy Screening)

Screening Report (Colonoscopy)

ENDOSCOPIST

พญ.พณิตา เพียรรัช

ASSISTANTS

N/A

ATTENDENT

PATIENT IN: 13:19:48

OPERATION TIME : 13:19:48 - 13:48:32 (28
Minutes)

WITHDRAWAL TIME :

INSERTION TIME :

PLACE :

ENDOSCOPE USED : medica SN 00000 [medica]

BRIEF HISTORY :

INDICATION : Fit Positive

ANESTHESIA : IV sedation

MEDICATION : N/A

BOWEL PREPARATION : Fair

TECHNIQUE : None

FINDINGS:

Anal canal:

Unremarkable

Rectum:

Unremarkable

Sigmoid Colon:

Unremarkable

Descending Colon:

Unremarkable

Splenic flexure:

Unremarkable

Transverse Colon:

Unremarkable

Hepatic flexure:

polyp 5 mm , 60cm from
AV s/p polypectomy

Ascending Colon:

polyp 5 mm , 80 cm from
AV s/p polypectomy

Appendiceal Orifice:

Unremarkable

Cecum:

Unremarkable

Terminal ileum:

Unremarkable

POST-DIAGNOSTIC

K635 Colonic polyp

PROCEDURE

4523 Colonoscopy

4542 Polypectomy

Hemoclip 1 pcs.

COMPLICATION : None Complication

ESTIMATED BLOOD LOSS : N/A

BLOOD TRANSFUSION : N/A

PLAN : N/A



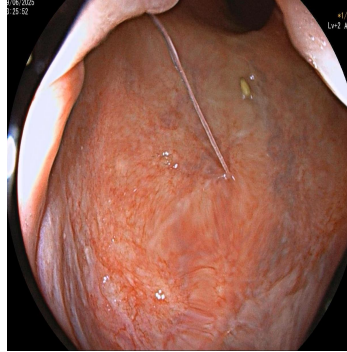

[1]Anal canal



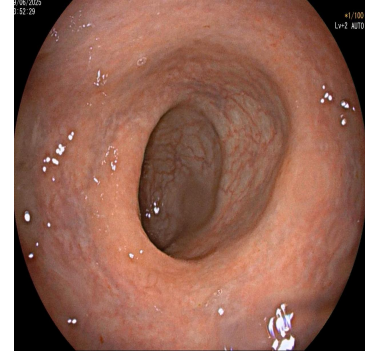

[2]Rectum



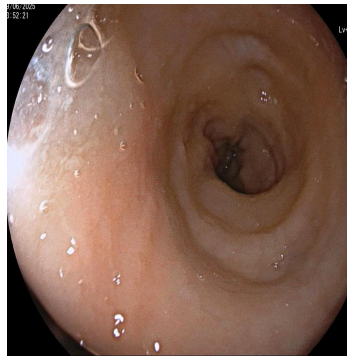

[3]Sigmoid Colon



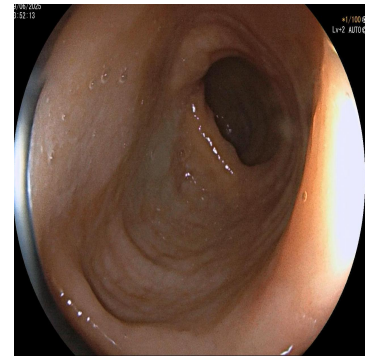

[4]Descending Colon



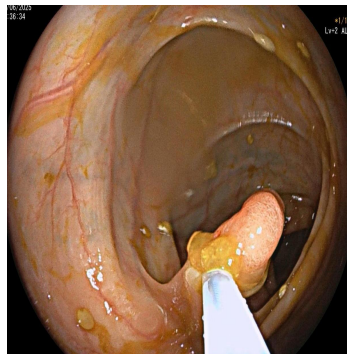

[5]Hepatic flexure
60 cm from AV



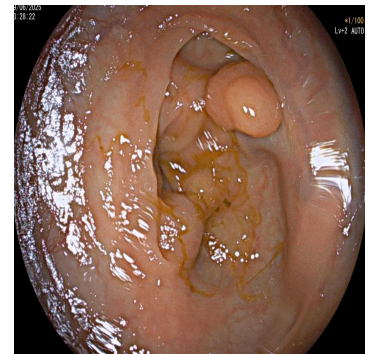

[6]Ascending Colon
80 cm from AV



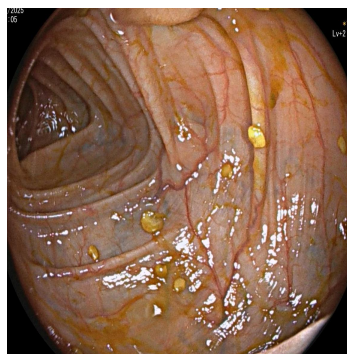

[7]Ascending Colon



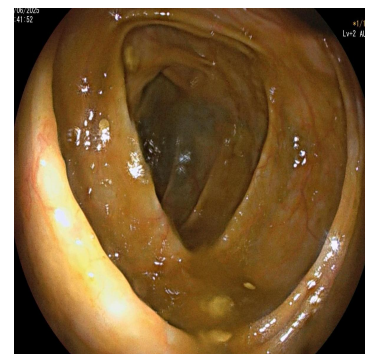

[8]Ascending Colon

Signature _____ พญ.พณิตา เพียรรัช

Reported by EndoCAPTURE