



โรงพยาบาลขามสะแกแสง

459 หมู่ 13 บ้านหนองมะคำ ตำบลขามสะแกแสง อำเภอขามสะแกแสง
นครราชสีมา 30290

HN : 500044962

Name : นายชัยมงคล หวังข้อกลาง

Gender : ชาย

Age : 52 ปี

Operation Date : 09-06-2568 (10:40:03)

โครงการคัดกรองมะเร็งลำไส้ (Colonoscopy Screening)

Screening Report (Colonoscopy)

ENDOSCOPIST

พญ.พณิตา เพียรรัช

ASSISTANTS

N/A

ATTENDENT

PATIENT IN: 10:40:03

OPERATION TIME : 10:40:03 - 10:47:50 (7 Minutes)

WITHDRAWAL TIME :

INSERTION TIME :

PLACE :

ENDOSCOPE USED : medica SN 00000 [medica]

BRIEF HISTORY :

INDICATION : Fit Positive

ANESTHESIA : IV sedation

MEDICATION : N/A

BOWEL PREPARATION : None

TECHNIQUE : CO2 Sufflation

Water Infusion

FINDINGS:

Anal canal:	Unremarkable
Rectum:	Unremarkable
Sigmoid Colon:	Unremarkable
Descending Colon:	Unremarkable
Splenic flexure:	Unremarkable
Transverse Colon:	Unremarkable
Hepatic flexure:	Unremarkable
Ascending Colon:	Unremarkable
Appendiceal Orifice:	Unremarkable
Cecum:	Unremarkable
Terminal ileum:	Unremarkable

POST-DIAGNOSTIC

Normal Colonoscopy

PROCEDURE

4523 Colonoscopy

COMPLICATION : None Complication

ESTIMATED BLOOD LOSS : N/A

BLOOD TRANSFUSION : N/A

PLAN : N/A



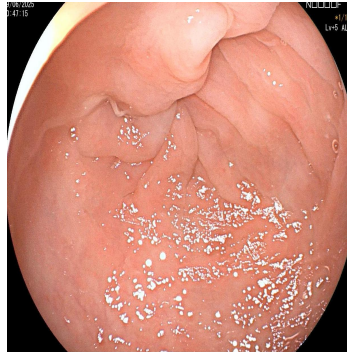

[1]Rectum



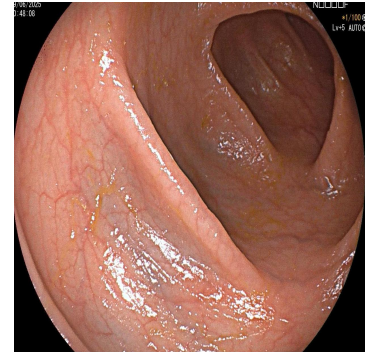

[2]Splenic flexure



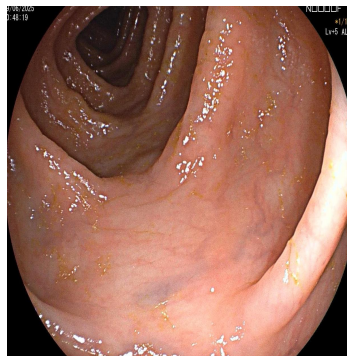

[3]Transverse Colon



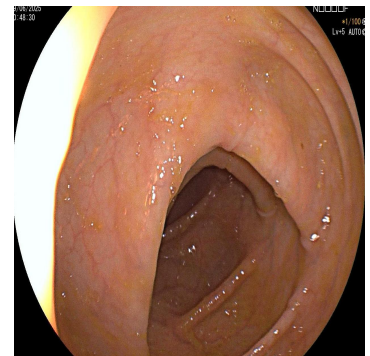

[4]Splenic flexure



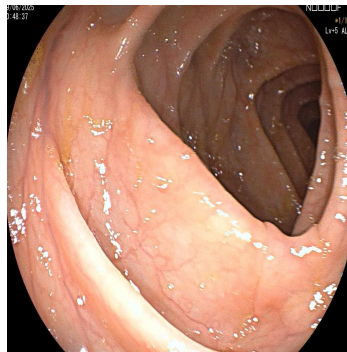

[5]Transverse Colon



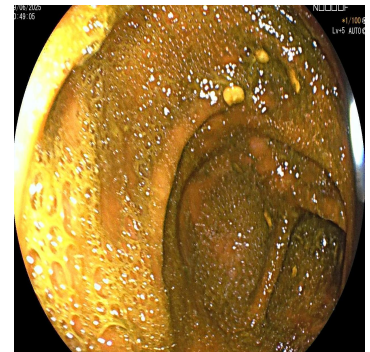

[6]Cecum



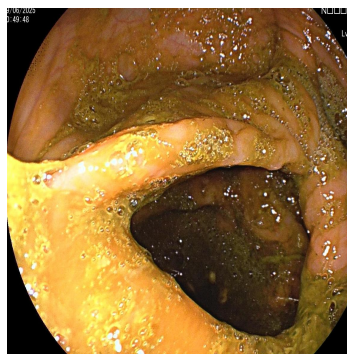

[7]Ascending Colon



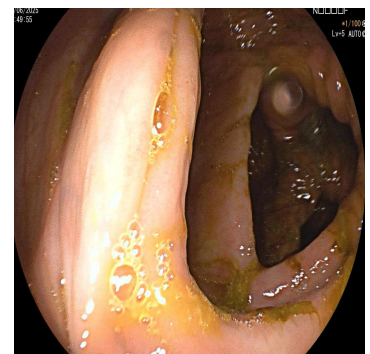

[8]Ascending Colon

Signature _____ พญ.พณิตา เพียรรัช

Reported by EndoCAPTURE



โรงพยาบาลขามสะแกแสง

459 หมู่ 13 บ้านหนองมะคำ ตำบลขามสะแกแสง อำเภอขามสะแกแสง
นครราชสีมา 30290

HN : 500044962

Name : นายชัยมงคล หวังข้อกลาง

Gender : ชาย

Age : 52 ปี

Operation Date : 09-06-2568 (10:40:03)

โครงการคัดกรองมะเร็งลำไส้ (Colonoscopy Screening)

Screening Report (Colonoscopy)



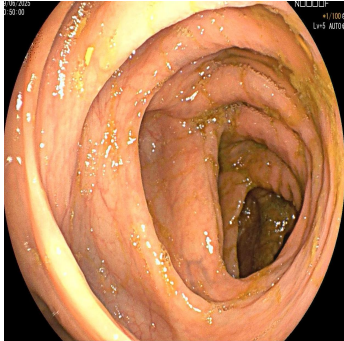

[9] Ascending Colon



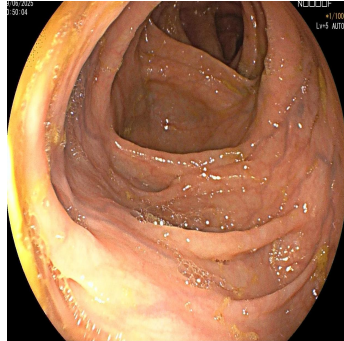

[10] Hepatic flexure



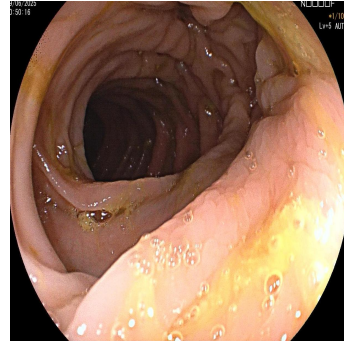

[11] Descending Colon



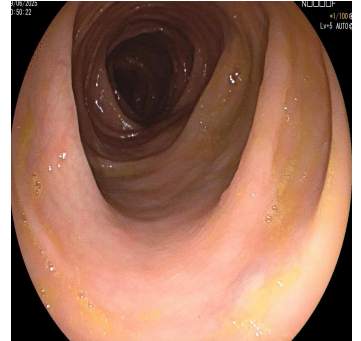

[12] Descending Colon



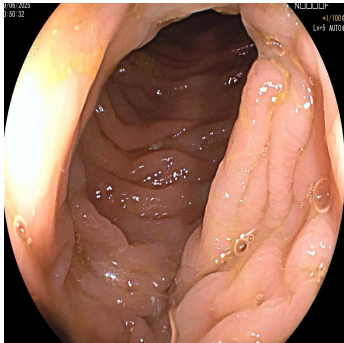

[13] Sigmoid Colon



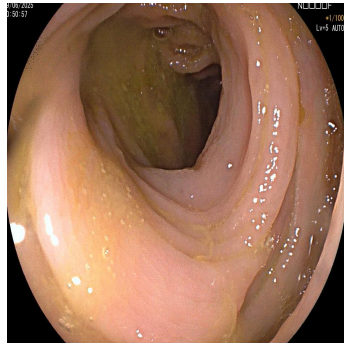

[14] Sigmoid Colon



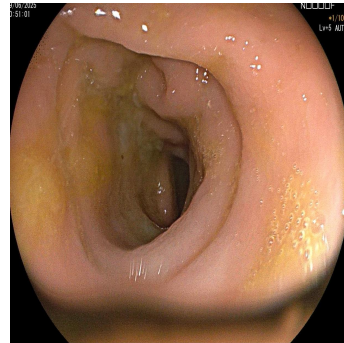

[15] Sigmoid Colon



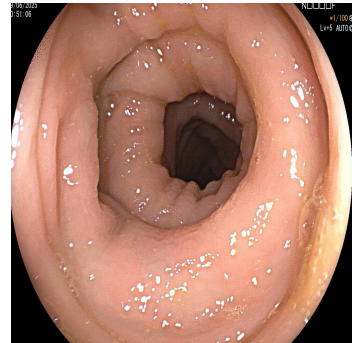

[16] Sigmoid Colon



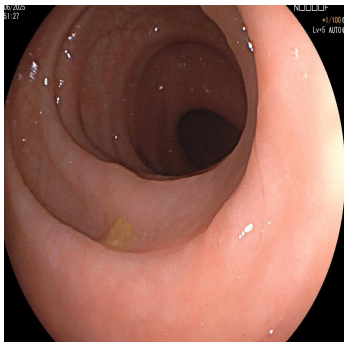

[17] Sigmoid Colon



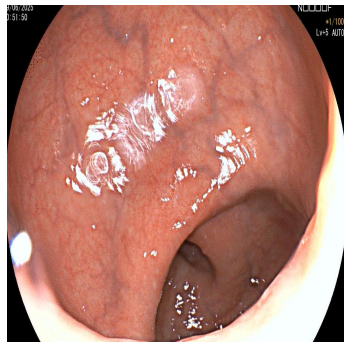

[18] Rectum



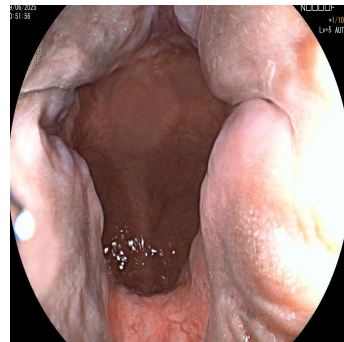

[19] Anal canal

Signature _____ พญ.พณิตา เพ็ชร

Reported by EndoCAPTURE