



โรงพยาบาลขามสะแกแสง

459 หมู่ 13 บ้านหนองมะคำ ตำบลขามสะแกแสง อำเภอขามสะแกแสง
นครราชสีมา 30290

HN : 590081026

Name : น.ส.วลัยพร พุทธา

Gender : หญิง

Age : 51 ปี

Operation Date : 09-06-2568 (12:56:49)

โครงการคัดกรองมะเร็งลำไส้ (Colonoscopy Screening)

Screening Report (Colonoscopy)

ENDOSCOPIST

พญ.พนิตา เพียรซ์

ASSISTANTS

N/A

ATTENDENT

PATIENT IN: 12:56:49

OPERATION TIME : 12:56:49 - 13:15:35 (18
Minutes)

WITHDRAWAL TIME :

INSERTION TIME :

PLACE :

ENDOSCOPE USED : medica SN 00000 [medica]

BRIEF HISTORY :

INDICATION : Fit Positive

ANESTHESIA : IV sedation

MEDICATION : N/A

BOWEL PREPARATION : Good

TECHNIQUE : None

FINDINGS:

Anal canal:

Unremarkable

Rectum:

Unremarkable

Sigmoid Colon:

upper rectum polyp 10
mm , 100 cm from AV s/p
polypectomy

Descending Colon:

Unremarkable

Splenic flexure:

Unremarkable

Transverse Colon:

Unremarkable

Hepatic flexure:

Unremarkable

Ascending Colon:

Unremarkable

Appendiceal Orifice:

Unremarkable

Cecum:

Unremarkable

Terminal ileum:

Unremarkable

POST-DIAGNOSTIC

K621 Rectal polyp

PROCEDURE

4523 Colonoscopy

4542 Polypectomy

Hemoclip 1 pcs.

COMPLICATION : None Complication

ESTIMATED BLOOD LOSS : N/A

BLOOD TRANSFUSION : N/A

PLAN : N/A



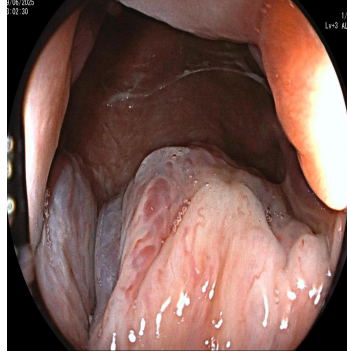

[1]Anal canal



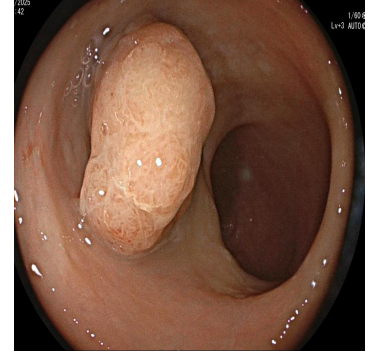

[2]Rectum



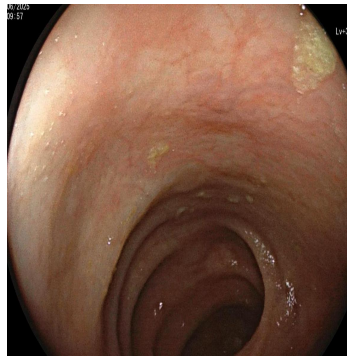

[3]Sigmoid Colon



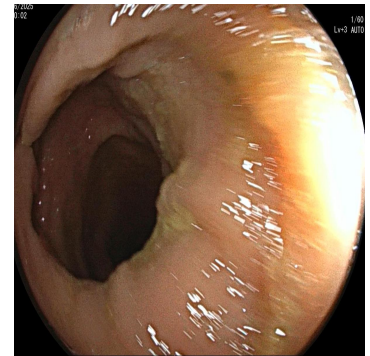

[4]Descending Colon



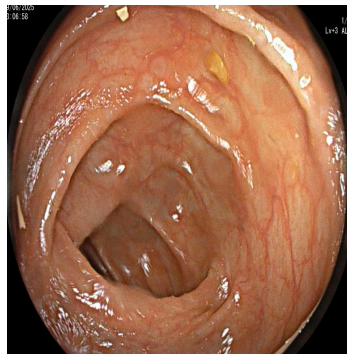

[5]Splenic flexure



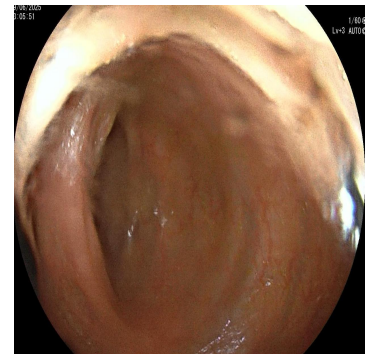

[6]Hepatic flexure



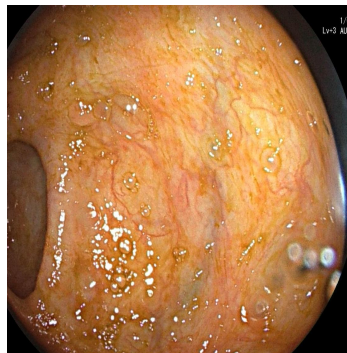

[7]Cecum

Signature _____ พญ.พนิตา เพียรซ์

Reported by EndoCAPTURE