



โรงพยาบาลประทาย

5 หมู่ 13 อ.ประทาย จ.นครราชสีมา โรงพยาบาลประทาย 30180

HN : 000005856

Name : นางติว แพงสาย

Gender : หญิง

Age : 55 ปี

Operation Date : 01-05-2568 (11:39:54)

โครงการคัดกรองมะเร็งลำไส้ (Colonoscopy Screening)

Screening Report (Colonoscopy)

ENDOSCOPIST

พญ.วรัณพร ศุภกรกิจ

ASSISTANTS

N/A

ATTENDENT

PATIENT IN: 11:39:54

OPERATION TIME : 11:39:54 - 12:09:49 (29 Minutes)

WITHDRAWAL TIME :

INSERTION TIME :

PLACE :

ENDOSCOPE USED : medica SN 00000 [medica]

BRIEF HISTORY : Screening colonoscopy

INDICATION : Fit Positive

ANESTHESIA : IV sedation

MEDICATION : N/A

PRE-DIAGNOSTIC : Screening colonoscope

BOWEL PREPARATION : Good

TECHNIQUE : None

FINDINGS:

Anal canal:

Normal

Rectum:

Normal

Sigmoid Colon:

Normal

Descending Colon:

1 polyp size 1 cm ->
polypectomy, clipping
stop bleed

Splenic flexure:

Normal

Transverse Colon:

Normal

Hepatic flexure:

Normal

Ascending Colon:

Normal

Appendiceal Orifice:

Normal

Cecum:

Normal

Terminal ileum:

N/A

POST-DIAGNOSTIC

K635 Colonic polyp

PROCEDURE

4523 Colonoscopy

4542 Polypectomy

COMPLICATION : Bleeding

ESTIMATED BLOOD LOSS : 10 ml.

BLOOD TRANSFUSION : N/A

PLAN : N/A



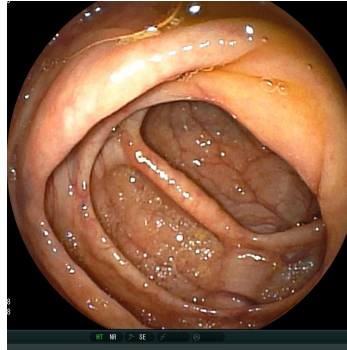

[1]



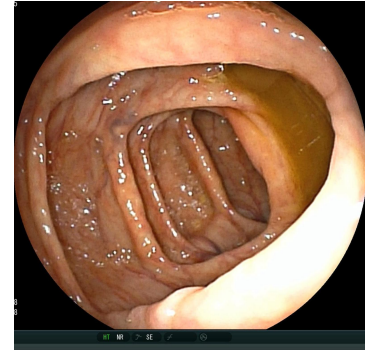

[2]



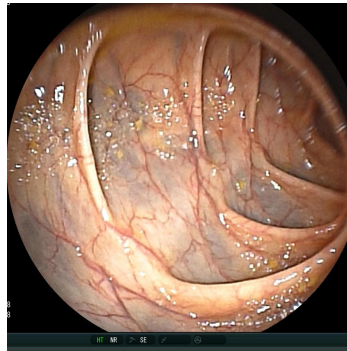

[3]



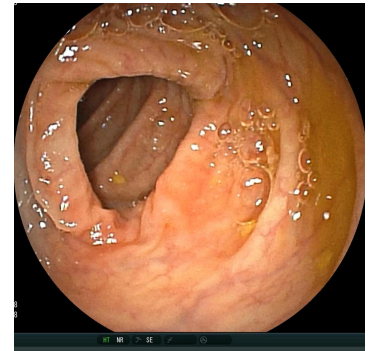

[4]



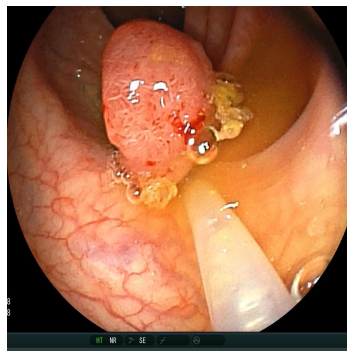

[5]Descending Colon



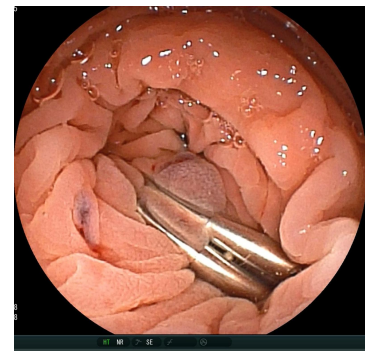

[6]Descending Colon



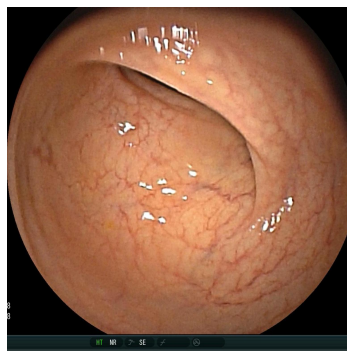

[7]



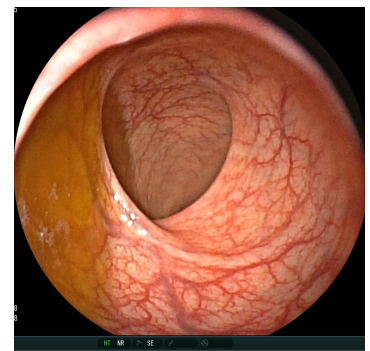

[8]

Signature

พญ.วรัณพร ศุภกรกิจ

Reported by EndoCAPTURE