



โรงพยาบาลประทาย

5 หมู่ 13 อ.ประทาย จ.นครราชสีมา โรงพยาบาลประทาย 30180

HN : 000018219

Name : นางต่อม คณาทอง

Gender : หญิง

Age : 58 ปี

Operation Date : 01-05-2568 (12:26:10)

## โครงการคัดกรองมะเร็งลำไส้ (Colonoscopy Screening) Screening Report (Colonoscopy)

### ENDOSCOPIST

นพ.กฤษฎาญ์ วีระเสถียร

### ASSISTANTS

N/A

### ATTENDENT

PATIENT IN: 12:26:10

OPERATION TIME : 12:26:10 - 12:28:08 ( 1 Minutes )

WITHDRAWAL TIME :

INSERTION TIME :

PLACE :

ENDOSCOPE USED : medica SN 00000 [medica]

BRIEF HISTORY : FOT +

INDICATION : CRC screening

ANESTHESIA : IV sedation

MEDICATION : N/A

PRE-DIAGNOSTIC :

BOWEL PREPARATION : Excellent

TECHNIQUE : None

FINDINGS:

|                      |        |
|----------------------|--------|
| Anal canal:          | Normal |
| Rectum:              | Normal |
| Sigmoid Colon:       | Normal |
| Descending Colon:    | Normal |
| Splenic flexure:     | Normal |
| Transverse Colon:    | Normal |
| Hepatic flexure:     | Normal |
| Ascending Colon:     | Normal |
| Appendiceal Orifice: | Normal |
| Cecum:               | Normal |
| Terminal ileum:      | Normal |

POST-DIAGNOSTIC

Normal Colonoscopy

PROCEDURE

4523 Colonoscopy

COMPLICATION : None Complication

ESTIMATED BLOOD LOSS : N/A

BLOOD TRANSFUSION : N/A

PLAN : N/A



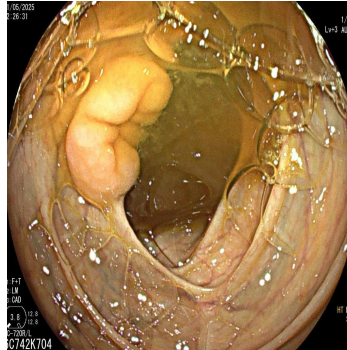

[1]



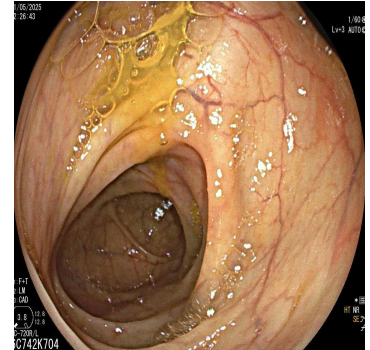

[2]



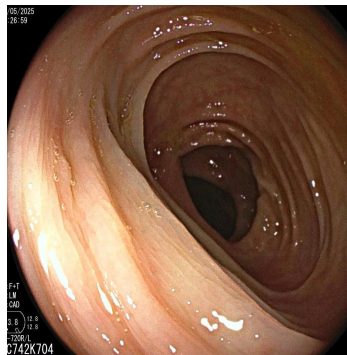

[3]



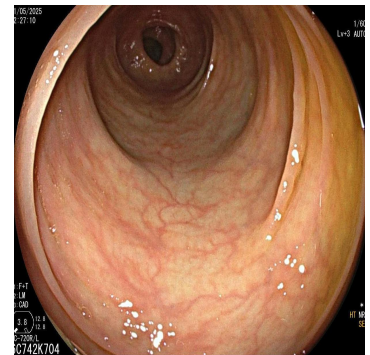

[4]



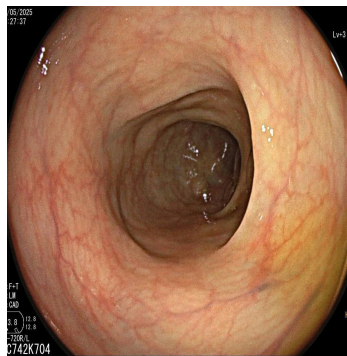

[5]



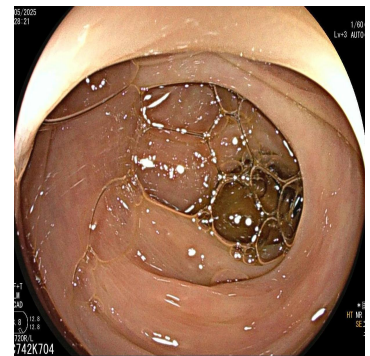

[6]



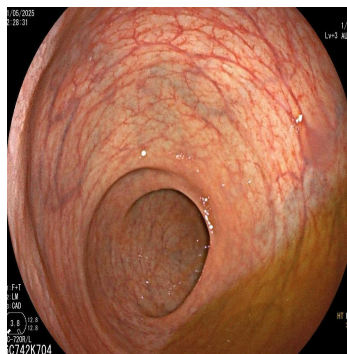

[7]

Signature \_\_\_\_\_ นพ.กฤษฎาญ์ วีระเสถียร

Reported by EndoCAPTURE