



โรงพยาบาลประทาย

5 หมู่ 13 อ.ประทาย จ.นครราชสีมา โรงพยาบาลประทาย 30180

HN : 000018219

Name : นางต่อม คณาทอง

Gender : หญิง

Age : 58 ปี

Operation Date : 01-05-2568 (12:26:10)

โครงการคัดกรองมะเร็งลำไส้ (Colonoscopy Screening)

Screening Report (Colonoscopy)

ENDOSCOPIST

นพ.กฤษฎาญ์ วีระเสถียร

ASSISTANTS

N/A

ATTENDENT

PATIENT IN: 12:26:10

OPERATION TIME : 12:26:10 - 12:28:08 (1 Minutes)

WITHDRAWAL TIME :

INSERTION TIME :

PLACE :

ENDOSCOPE USED : medica SN 00000 [medica]

BRIEF HISTORY : FOT +

INDICATION : CRC screening

ANESTHESIA : IV sedation

MEDICATION : N/A

PRE-DIAGNOSTIC :

BOWEL PREPARATION : Excellent

TECHNIQUE : None

FINDINGS:

Anal canal:	Normal
Rectum:	Normal
Sigmoid Colon:	Normal
Descending Colon:	Normal
Splenic flexure:	Normal
Transverse Colon:	Normal
Hepatic flexure:	Normal
Ascending Colon:	Normal
Appendiceal Orifice:	Normal
Cecum:	Normal
Terminal ileum:	Normal

POST-DIAGNOSTIC

Normal Colonoscopy

PROCEDURE

4523 Colonoscopy

COMPLICATION : None Complication

ESTIMATED BLOOD LOSS : N/A

BLOOD TRANSFUSION : N/A

PLAN : N/A



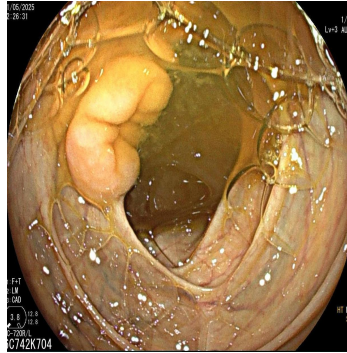

[1]



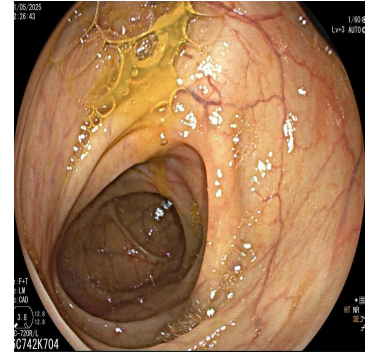

[2]



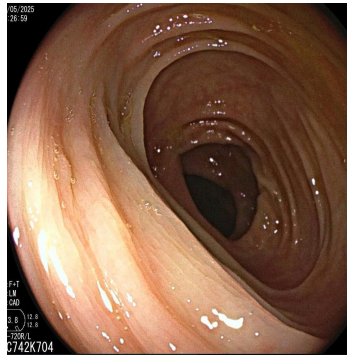

[3]



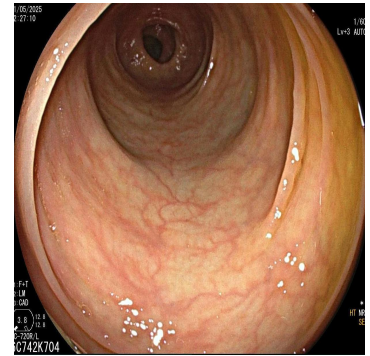

[4]



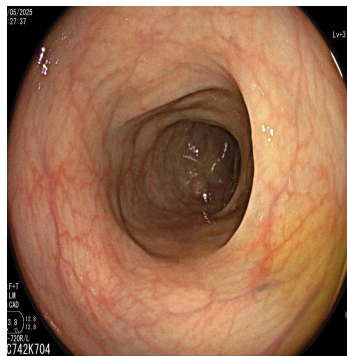

[5]



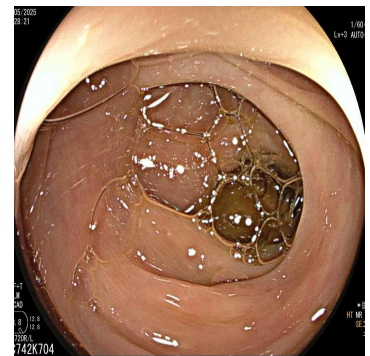

[6]



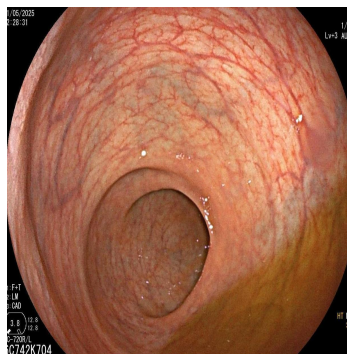

[7]

Signature

นพ.กฤษฎาญ์ วีระเสถียร

Reported by EndoCAPTURE