



โรงพยาบาลประทาย

5 หมู่ 13 อ.ประทาย จ.นครราชสีมา โรงพยาบาลประทาย 30180

HN : 000038046

Name : นายวินัย ไสโรย

Gender : ชาย

Age : 58 ปี

Operation Date : 01-05-2568 (11:29:50)

โครงการคัดกรองมะเร็งลำไส้ (Colonoscopy Screening)

Screening Report (Colonoscopy)

ENDOSCOPIST

พญ.วรัณพร ศุภกรกิจ

ASSISTANTS

N/A

ATTENDENT

PATIENT IN: 11:29:50

OPERATION TIME : 11:29:50 - 11:35:42 (5 Minutes)

WITHDRAWAL TIME :

INSERTION TIME :

PLACE :

ENDOSCOPE USED : medica SN 00000 [medica]

BRIEF HISTORY : Screening colonoscopy

INDICATION :

ANESTHESIA : IV sedation

MEDICATION : N/A

PRE-DIAGNOSTIC : Screening colonoscope

BOWEL PREPARATION : Good

TECHNIQUE : None

FINDINGS:

Anal canal: Normal

Rectum: Normal

Sigmoid Colon: Normal

Descending Colon: Normal

Splenic flexure: Normal

Transverse Colon: Normal

Hepatic flexure: Normal

Ascending Colon: few diverticulosis

Appendiceal Orifice: Normal

Cecum: Normal

Terminal ileum: N/A

POST-DIAGNOSTIC

K573 Diverticulitis/Diverticulosis/Diverticulum

PROCEDURE

4523 Colonoscopy

COMPLICATION : No Immediate Complication

ESTIMATED BLOOD LOSS : 0 ml.

BLOOD TRANSFUSION : N/A

PLAN : N/A



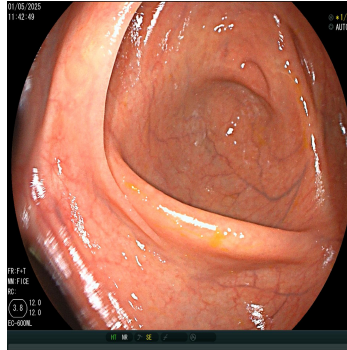

[1]



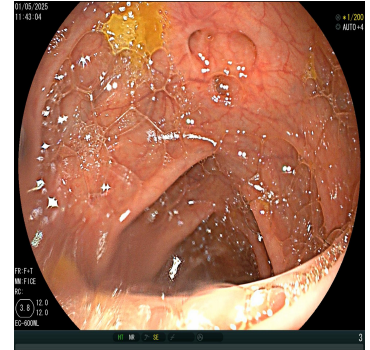

[2]Ascending Colon



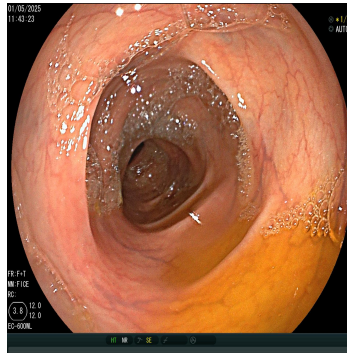

[3]



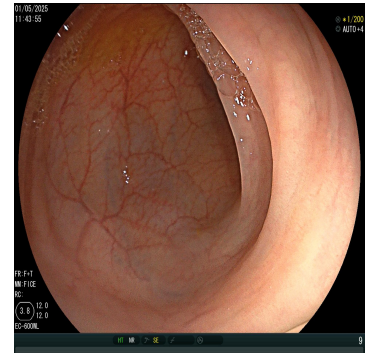

[4]



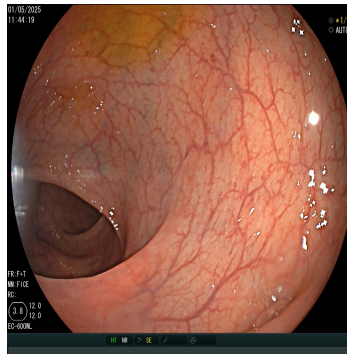

[5]

Signature

พญ.วรัณพร ศุภกรกิจ

Reported by EndoCAPTURE