



โรงพยาบาลปราชญ์

5 หมู่ 13 อ.ปราชญ์ จ.นครราชสีมา โรงพยาบาลปราชญ์ 30180

HN : 000055879

Name : นางแฉล้ม แสงสารวัตร

Gender : หญิง

Age : 57 ปี

Operation Date : 02-05-2568 (10:05:15)

โครงการคัดกรองมะเร็งลำไส้ (Colonoscopy Screening)

Screening Report (Colonoscopy)

ENDOSCOPIST

นพ.ศพล อิมหมั่นงาน

ASSISTANTS

N/A

ATTENDENT

PATIENT IN: 10:05:15

OPERATION TIME : 10:05:15 - 10:22:44 (17 Minutes)

WITHDRAWAL TIME :

INSERTION TIME :

PLACE :

ENDOSCOPE USED : medica SN 00000 [medica]

BRIEF HISTORY :

INDICATION : CRC screening

Constipation

Fit Positive

ANESTHESIA : N/A

MEDICATION : N/A

BOWEL PREPARATION : Excellent

TECHNIQUE : None

FINDINGS:

Anal canal:	Normal
Rectum:	Normal
Sigmoid Colon:	Normal
Descending Colon:	Normal
Splenic flexure:	Normal
Transverse Colon:	Normal
Hepatic flexure:	Normal
Ascending Colon:	Normal
Appendiceal Orifice:	Normal
Cecum:	Normal
Terminal ileum:	Normal

POST-DIAGNOSTIC
PROCEDURE

4523 Colonoscopy

COMPLICATION : No Immediate Complication

ESTIMATED BLOOD LOSS : N/A

BLOOD TRANSFUSION : N/A

PLAN : N/A



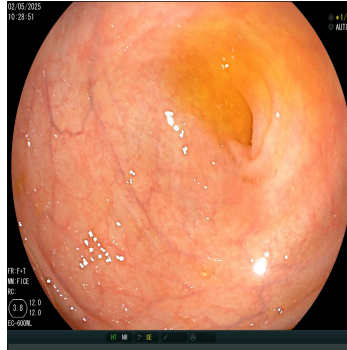

[1]Cecum



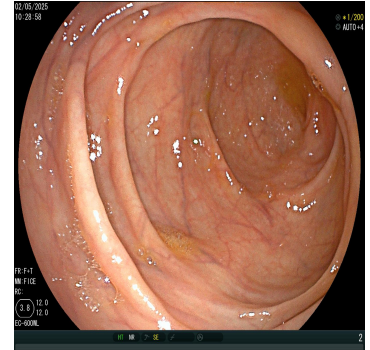

[2]Ascending Colon



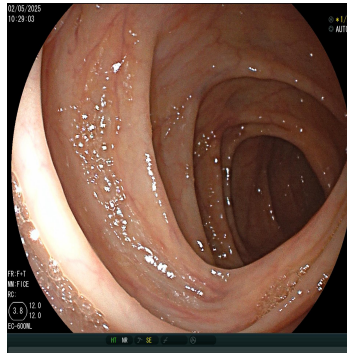

[3]Hepatic flexure



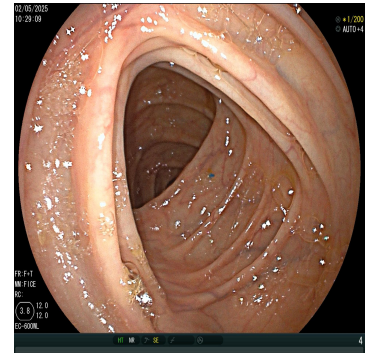

[4]Transverse Colon



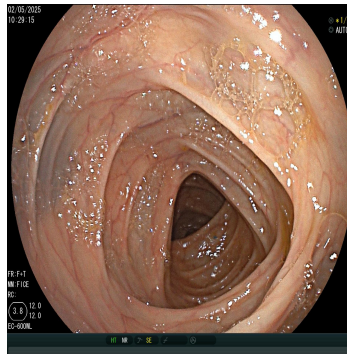

[5]Splenic flexure



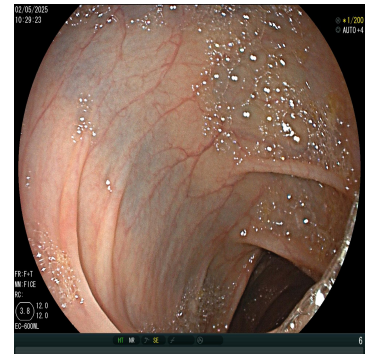

[6]Descending Colon



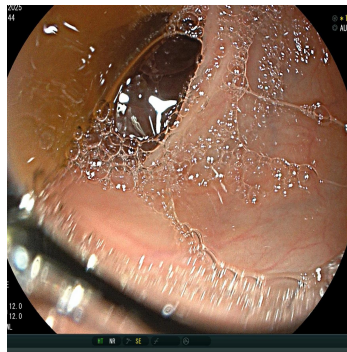

[7]Sigmoid Colon



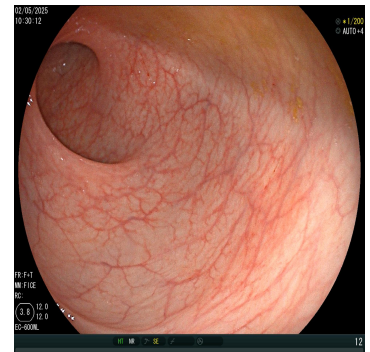

[8]Rectum

Signature _____ นพ.ศพล อิมหมั่นงาน

Reported by EndoCAPTURE