



โรงพยาบาลปทุม

5 หมู่ 13 อ.ปทุม จ.นครราชสีมา โรงพยาบาลปทุม 30180

HN : 000062595

Name : นายสกลพร นามารุง

Gender : ชาย

Age : 55 ปี

Operation Date : 01-05-2568 (11:38:13)

โครงการคัดกรองมะเร็งลำไส้ (Colonoscopy Screening)

Screening Report (Colonoscopy)

ENDOSCOPIST

พ.ญ.วิษชุดา กลมอ่อน

ASSISTANTS

N/A

ATTENDENT

PATIENT IN: 11:38:13

OPERATION TIME : 11:38:13 - 11:50:29 (12 Minutes)

WITHDRAWAL TIME :

INSERTION TIME :

PLACE :

ENDOSCOPE USED : medica SN 00000 [medica]

BRIEF HISTORY : FOBT positive

INDICATION : CRC screening

ANESTHESIA : IV sedation

None Anesthesia

MEDICATION : N/A

PRE-DIAGNOSTIC : FOBT positive

BOWEL PREPARATION : Excellent

TECHNIQUE : None

FINDINGS:

Anal canal:	Normal
Rectum:	Normal
Sigmoid Colon:	Normal
Descending Colon:	Normal
Splenic flexure:	Normal
Transverse Colon:	Normal
Hepatic flexure:	Normal
Ascending Colon:	Normal
Appendiceal Orifice:	Normal
Cecum:	Normal
Terminal ileum:	Normal

POST-DIAGNOSTIC

Normal Colonoscopy

PROCEDURE

4523 Colonoscopy

COMPLICATION : No Immediate Complication

ESTIMATED BLOOD LOSS : N/A

BLOOD TRANSFUSION : N/A

PLAN : N/A



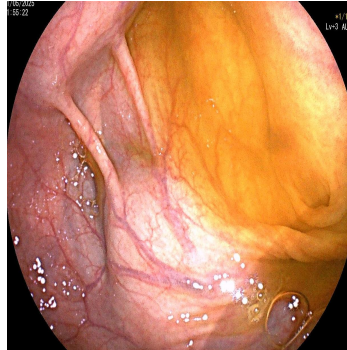

[1]Cecum



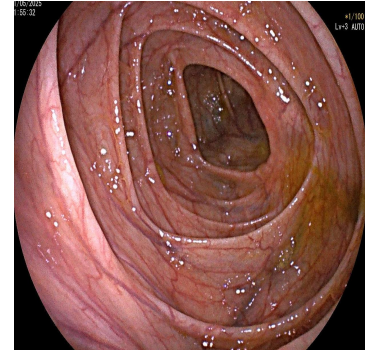

[2]Ascending Colon



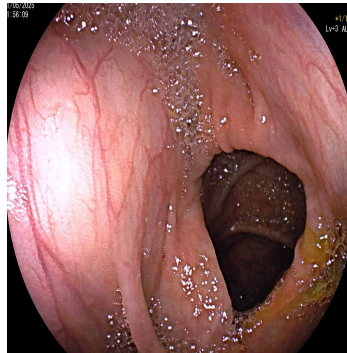

[3]Transverse Colon



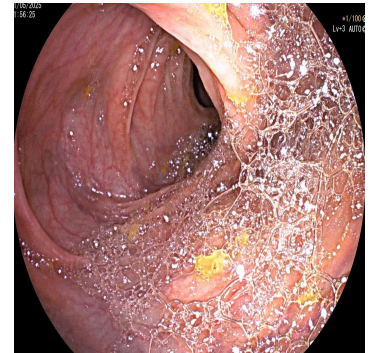

[4]Descending Colon



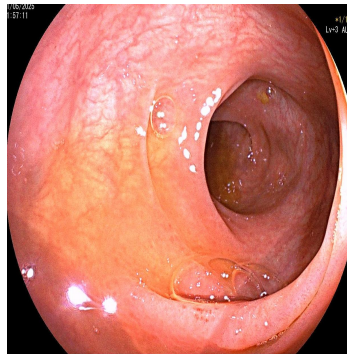

[5]Sigmoid Colon



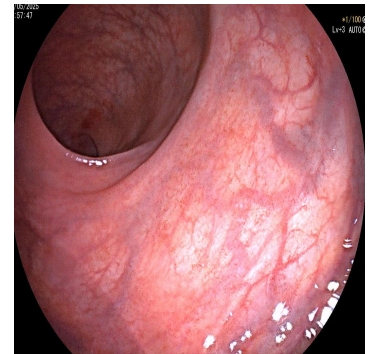

[6]Rectum

Signature _____ พ.ญ.วิษชุดา กลมอ่อน

Reported by EndoCAPTURE