



โรงพยาบาลปทุม

5 หมู่ 13 อ.ปทุม จ.นครราชสีมา โรงพยาบาลปทุม 30180

HN : 000064258

Name : นายนำชัย ปุระชา

Gender : ชาย

Age : 56 ปี

Operation Date : 01-05-2568 (11:51:50)

โครงการคัดกรองมะเร็งลำไส้ (Colonoscopy Screening)

Screening Report (Colonoscopy)

ENDOSCOPIST

พ.ว.พัชร สอหรินทร์

ASSISTANTS

N/A

ATTENDENT

PATIENT IN: 11:51:50

OPERATION TIME : 11:51:50 - 11:56:45 (4 Minutes)

WITHDRAWAL TIME :

INSERTION TIME :

PLACE :

ENDOSCOPE USED : medica SN 00000 [medica]

BRIEF HISTORY :

INDICATION :

ANESTHESIA : N/A

MEDICATION : N/A

BOWEL PREPARATION : None

TECHNIQUE : None

FINDINGS:

Anal canal:	Normal
Rectum:	Normal
Sigmoid Colon:	Normal
Descending Colon:	Normal
Splenic flexure:	Normal
Transverse Colon:	Normal
Hepatic flexure:	Normal
Ascending Colon:	Normal
Appendiceal Orifice:	Normal
Cecum:	Normal
Terminal ileum:	N/A

POST-DIAGNOSTIC

Normal Colonoscopy

PROCEDURE

COMPLICATION : None Complication

ESTIMATED BLOOD LOSS : N/A

BLOOD TRANSFUSION : N/A

PLAN : N/A



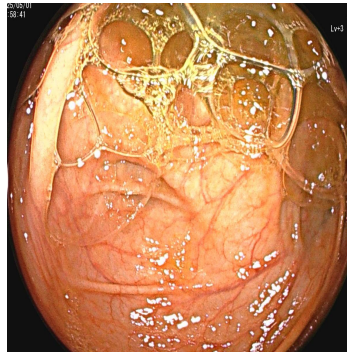

[1]



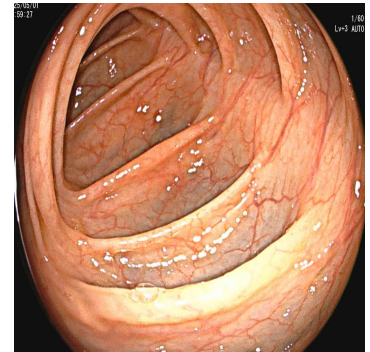

[2]



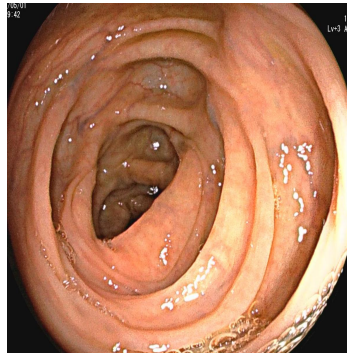

[3]



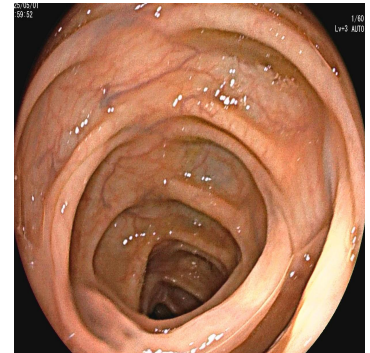

[4]



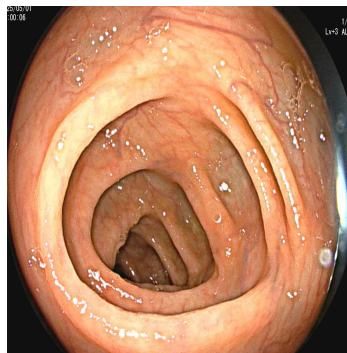

[5]



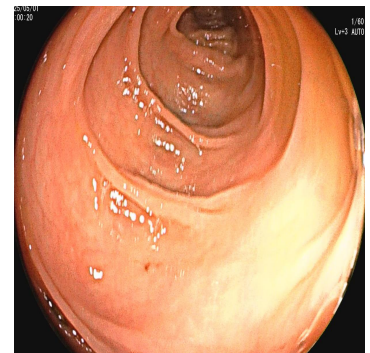

[6]



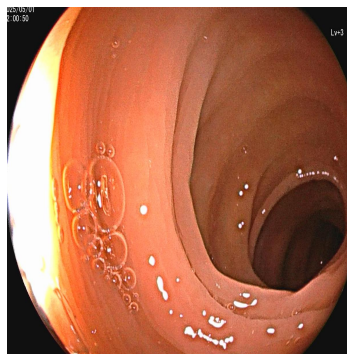

[7]



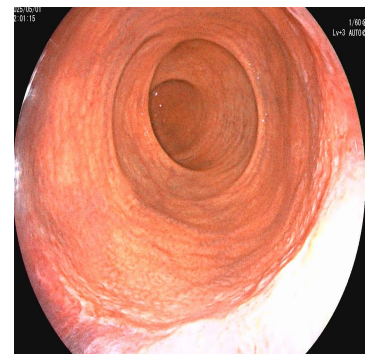

[8]

Signature

พ.ว.พัชร สอหรินทร์

Reported by EndoCAPTURE