



โรงพยาบาลปทุม

5 หมู่ 13 อ.ปทุม จ.นครราชสีมา โรงพยาบาลปทุม 30180

HN : 000096371

Name : นายมงคล ทิจกา

Gender : ชาย

Age : 63 ปี

Operation Date : 01-05-2568 (10:45:00)

## โครงการคัดกรองมะเร็งลำไส้ (Colonoscopy Screening)

### Screening Report (Colonoscopy)

#### ENDOSCOPIST

นพ.พัชร สอหรินทร์

#### ASSISTANTS

N/A

#### ATTENDENT

PATIENT IN: 10:45:00

OPERATION TIME : 10:45:00 - 10:53:14 ( 8 Minutes )

WITHDRAWAL TIME :

INSERTION TIME :

PLACE :

ENDOSCOPE USED : medica SN 00000 [medica]

BRIEF HISTORY :

INDICATION : CRC screening

ANESTHESIA : N/A

MEDICATION : N/A

BOWEL PREPARATION : None

TECHNIQUE : None

#### FINDINGS:

|                      |        |
|----------------------|--------|
| Anal canal:          | Normal |
| Rectum:              | Normal |
| Sigmoid Colon:       | Normal |
| Descending Colon:    | Normal |
| Splenic flexure:     | Normal |
| Transverse Colon:    | Normal |
| Hepatic flexure:     | Normal |
| Ascending Colon:     | Normal |
| Appendiceal Orifice: | Normal |
| Cecum:               | Normal |
| Terminal ileum:      | N/A    |

#### POST-DIAGNOSTIC

Normal Colonoscopy

#### PROCEDURE

COMPLICATION : None Complication

ESTIMATED BLOOD LOSS : N/A

BLOOD TRANSFUSION : N/A

PLAN : N/A



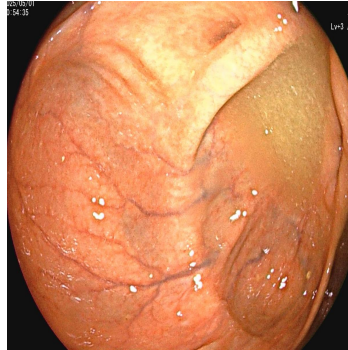

[1]



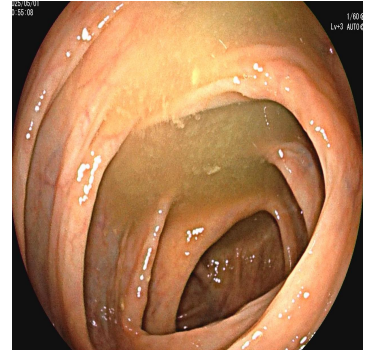

[2]



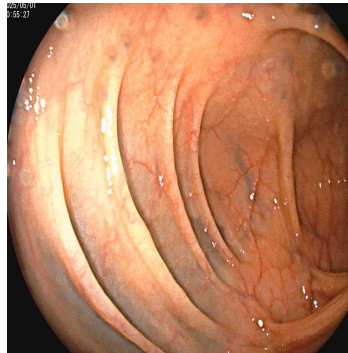

[3]



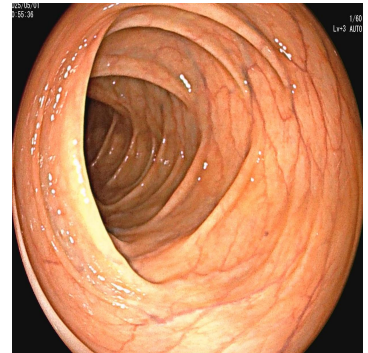

[4]



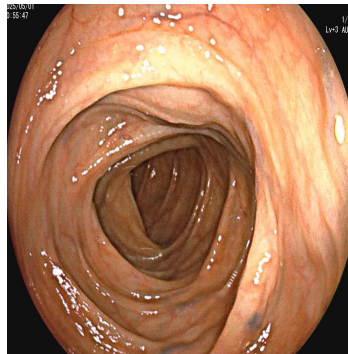

[5]



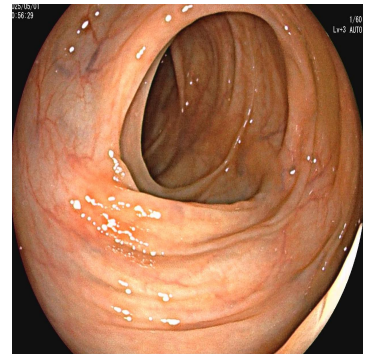

[6]



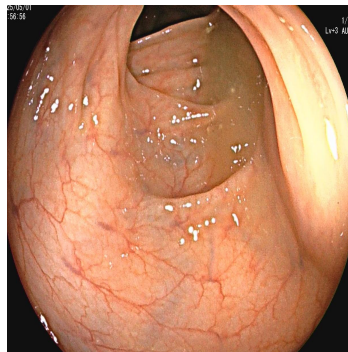

[7]



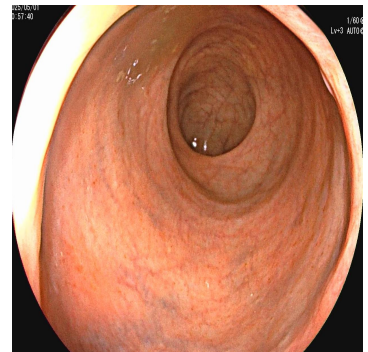

[8]

Signature

นพ.พัชร สอหรินทร์

Reported by EndoCAPTURE