



โรงพยาบาลประทาย

5 หมู่ 13 อ.ประทาย จ.นครราชสีมา โรงพยาบาลประทาย 30180

HN : 000099873

Name : นายคำพลอย มีถี

Gender : ชาย

Age : 60 ปี

Operation Date : 02-05-2568 (12:44:07)

โครงการคัดกรองมะเร็งลำไส้ (Colonoscopy Screening)

Screening Report (Colonoscopy)

ENDOSCOPIST

นพ.ศพล อิมหมั่นงาน

ASSISTANTS

N/A

ATTENDENT

PATIENT IN: 12:44:07

OPERATION TIME : 12:44:07 - 12:56:17 (12 Minutes)

WITHDRAWAL TIME :

INSERTION TIME :

PLACE :

ENDOSCOPE USED : medica SN 00000 [medica]

BRIEF HISTORY :

INDICATION : CRC screening

Constipation

Fit Positive

Bowel Habit Change

ANESTHESIA : IV sedation

MEDICATION : N/A

PRE-DIAGNOSTIC : None Pre-Diagnosis

BOWEL PREPARATION : Excellent

TECHNIQUE : None

FINDINGS:

Hepatic flexure: colonic polyp 80 cm from AV

POST-DIAGNOSTIC

K635 Colonic polyp

PROCEDURE

4523 Colonoscopy

4542 Polypectomy

COMPLICATION : None Complication

ESTIMATED BLOOD LOSS : N/A

BLOOD TRANSFUSION : N/A

PLAN : N/A



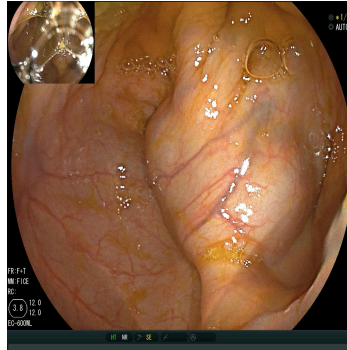

[1]Cecum



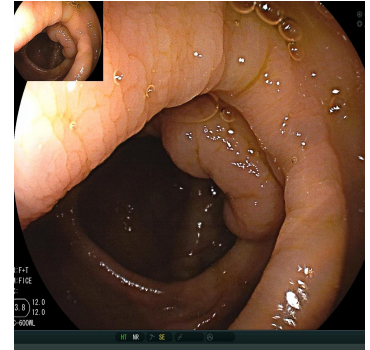

[2]Ascending Colon



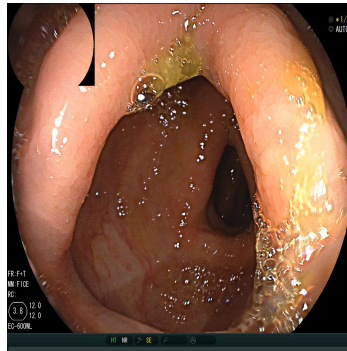

[3]Hepatic flexure



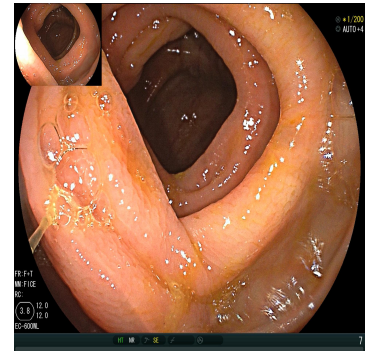

[4]Transverse Colon



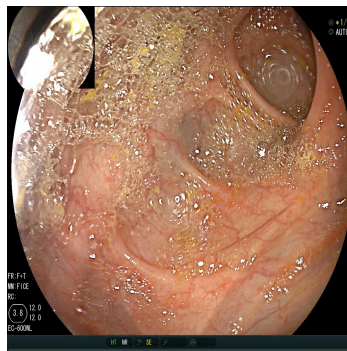

[5]Splenic flexure



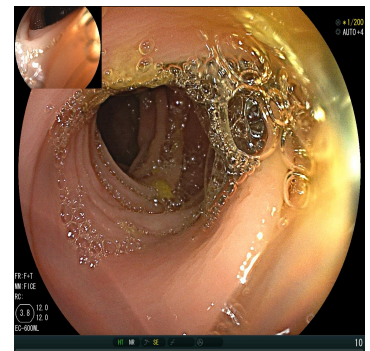

[6]Descending Colon



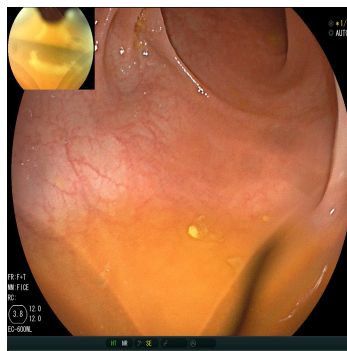

[7]Sigmoid Colon



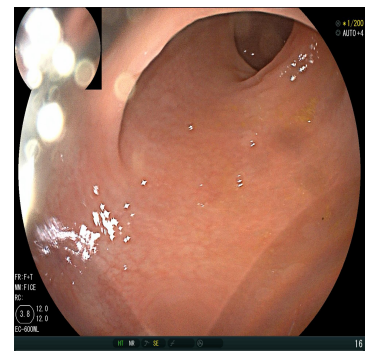

[8]Rectum

Signature

นพ.ศพล อิมหมั่นงาน

Reported by EndoCAPTURE