



โรงพยาบาลปทุม

5 หมู่ 13 อ.ปทุม จ.นครราชสีมา โรงพยาบาลปทุม 30180

HN : 000154188

Name : นายมงคล อภัยนอก

Gender : ชาย

Age : 54 ปี

Operation Date : 02-05-2568 (12:05:56)

## โครงการคัดกรองมะเร็งลำไส้ (Colonoscopy Screening)

### Screening Report (Colonoscopy)

#### ENDOSCOPIST

นพ.กฤษฎา วิระเสถียร

#### ASSISTANTS

N/A

#### ATTENDENT

PATIENT IN: 12:05:56

OPERATION TIME : 12:05:56 - 12:33:25 ( 27 Minutes )

WITHDRAWAL TIME :

INSERTION TIME :

PLACE :

ENDOSCOPE USED : medica SN 00000 [medica]

BRIEF HISTORY :

INDICATION : CRC screening

ANESTHESIA : N/A

MEDICATION : N/A

BOWEL PREPARATION : Excellent

TECHNIQUE : None

FINDINGS:

Rectum: pedunculate polyp 1 cm NICE 2A

Sigmoid Colon: pedunculate polyp 1.5 cm + 2 cm NICE 2 A

POST-DIAGNOSTIC

K635 Colonic polyp

K621 Rectal polyp

PROCEDURE

4523 Colonoscopy

4542 Polypectomy

COMPLICATION : None Complication

ESTIMATED BLOOD LOSS : N/A

BLOOD TRANSFUSION : N/A

PLAN : N/A



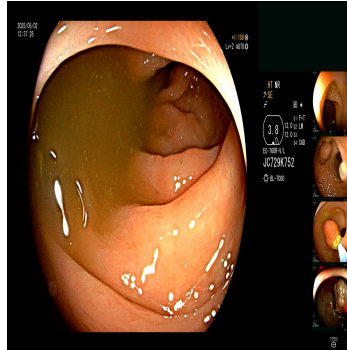

[1]



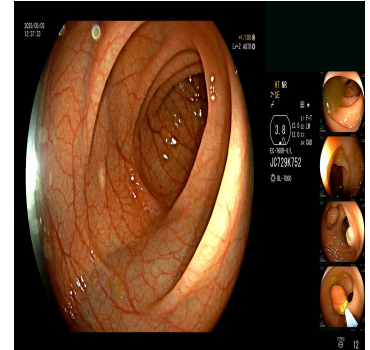

[2]



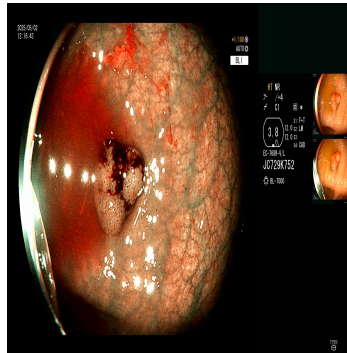

[3]



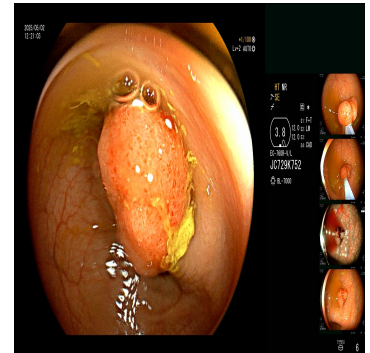

[4]



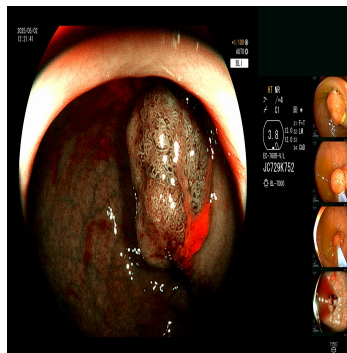

[5]



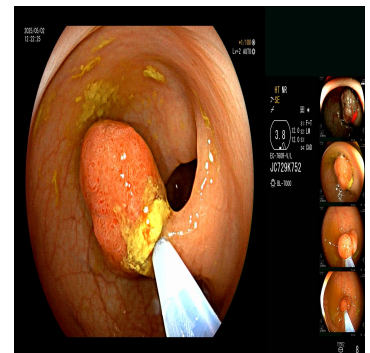

[6]



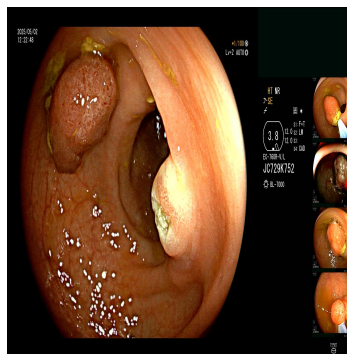

[7]



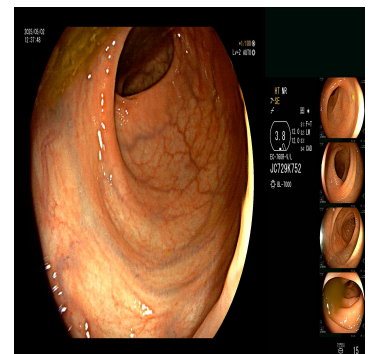

[8]

Signature \_\_\_\_\_ นพ.กฤษฎา วิระเสถียร

Reported by EndoCAPTURE