



โรงพยาบาลประทาย

5 หมู่ 13 อ.ประทาย จ.นครราชสีมา โรงพยาบาลประทาย 30180

HN : 000172309

Name : นายสุบรรณ วรรณปะเต

Gender : ชาย

Age : 52 ปี

Operation Date : 01-05-2568 (12:00:46)

## โครงการคัดกรองมะเร็งลำไส้ (Colonoscopy Screening)

### Screening Report (Colonoscopy)

#### ENDOSCOPIST

นพ.กฤษฎาญ์ วีระเสถียร

#### ASSISTANTS

N/A

#### ATTENDENT

PATIENT IN: 12:00:46

OPERATION TIME : 12:00:46 - 12:11:50 ( 11 Minutes )

WITHDRAWAL TIME :

INSERTION TIME :

PLACE :

ENDOSCOPE USED : medica SN 00000 [medica]

BRIEF HISTORY : CRC

INDICATION : CRC screening

ANESTHESIA : IV sedation

MEDICATION : N/A

PRE-DIAGNOSTIC :

BOWEL PREPARATION : Excellent

TECHNIQUE : None

FINDINGS:

|                      |                    |
|----------------------|--------------------|
| Anal canal:          | Normal             |
| Rectum:              | Normal             |
| Sigmoid Colon:       | sessile polyp 1 mm |
| Descending Colon:    | Normal             |
| Splenic flexure:     | Normal             |
| Transverse Colon:    | Normal             |
| Hepatic flexure:     | Normal             |
| Ascending Colon:     | Normal             |
| Appendiceal Orifice: | Normal             |
| Cecum:               | Normal             |
| Terminal ileum:      | Normal             |

POST-DIAGNOSTIC

K635 Colonic polyp

PROCEDURE

4523 Colonoscopy

4542 Polypectomy

COMPLICATION : None Complication

ESTIMATED BLOOD LOSS : N/A

BLOOD TRANSFUSION : N/A

PLAN : N/A



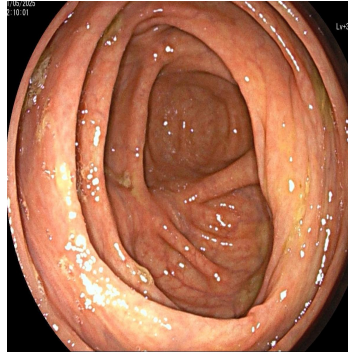

[1]



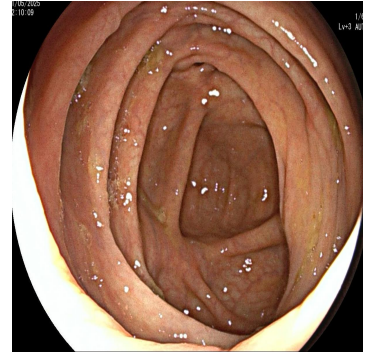

[2]



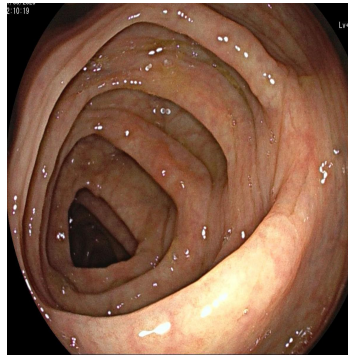

[3]



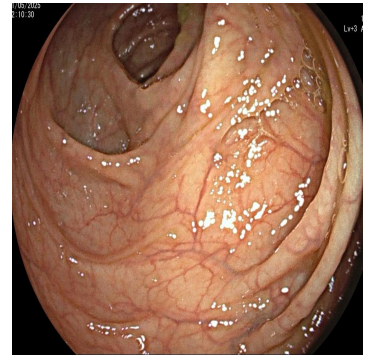

[4]



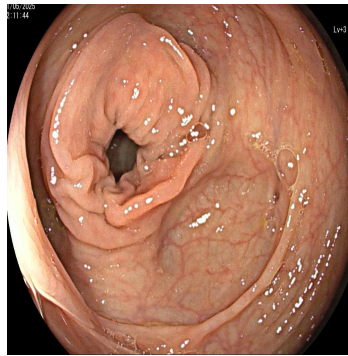

[5]



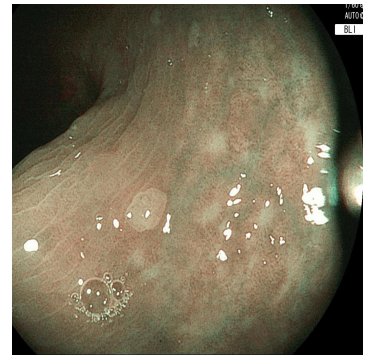

[6]



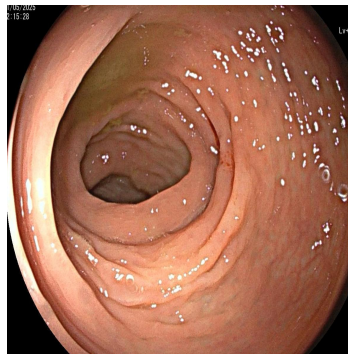

[7]



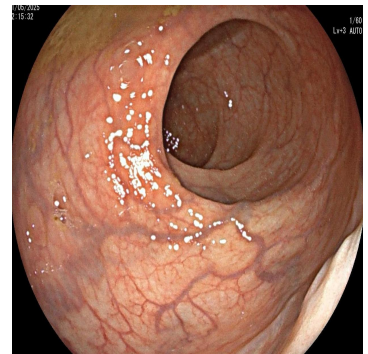

[8]

Signature \_\_\_\_\_ นพ.กฤษฎาญ์ วีระเสถียร

Reported by EndoCAPTURE