



โรงพยาบาลปราชัย

5 หมู่ 13 อ.ปราชัย จ.นครราชสีมา โรงพยาบาลปราชัย 30180

HN : 000172319

Name : นางนงคราญ สดสี

Gender : หญิง

Age : 56 ปี

Operation Date : 01-05-2568 (10:12:49)

โครงการคัดกรองมะเร็งลำไส้ (Colonoscopy Screening)

Screening Report (Colonoscopy)

ENDOSCOPIST

พญ.วรัณพร สุภัทรกิจ

ASSISTANTS

N/A

ATTENDENT

PATIENT IN: 10:12:49

OPERATION TIME : 10:12:49 - 10:24:49 (12 Minutes)

WITHDRAWAL TIME :

INSERTION TIME :

PLACE :

ENDOSCOPE USED : medica SN 00000 [medica]

BRIEF HISTORY : Screening colonoscopy

INDICATION : Fit Positive

ANESTHESIA : IV sedation

MEDICATION : N/A

PRE-DIAGNOSTIC : Screening colonoscope

BOWEL PREPARATION : Good

TECHNIQUE : None

FINDINGS:

Anal canal:	Normal
Rectum:	Normal
Sigmoid Colon:	Normal
Descending Colon:	Normal
Splenic flexure:	Normal
Transverse Colon:	Normal
Hepatic flexure:	Normal
Ascending Colon:	Normal
Appendiceal Orifice:	Normal
Cecum:	Normal
Terminal ileum:	N/A

POST-DIAGNOSTIC

Normal Colonoscopy

PROCEDURE

4523 Colonoscopy

COMPLICATION : No Immediate Complication

ESTIMATED BLOOD LOSS : 0 ml.

BLOOD TRANSFUSION : N/A

PLAN : N/A



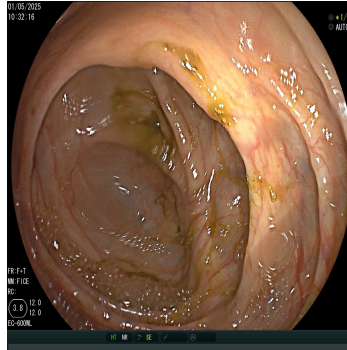

[1]



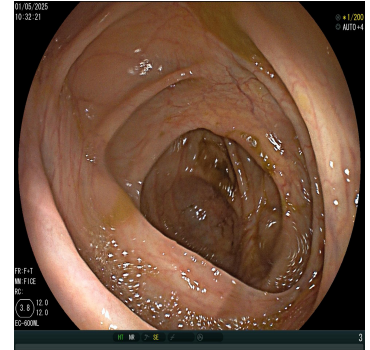

[2]



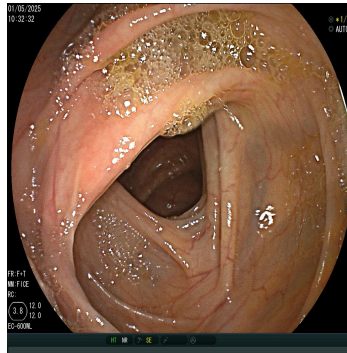

[3]



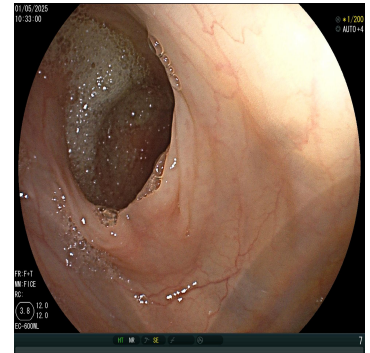

[4]



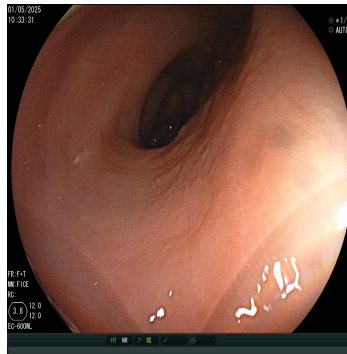

[5]

Signature _____ พญ.วรัณพร สุภัทรกิจ

Reported by EndoCAPTURE