



โรงพยาบาลประทาย

5 หมู่ 13 อ.ประทาย จ.นครราชสีมา โรงพยาบาลประทาย 30180

HN : 000172328

Name : นางคำ รักษา

Gender : หญิง

Age : 62 ปี

Operation Date : 01-05-2568 (12:29:36)

โครงการคัดกรองมะเร็งลำไส้ (Colonoscopy Screening)

Screening Report (Colonoscopy)

ENDOSCOPIST

นพ.กฤษฎาญ์ วีระเสถียร

ASSISTANTS

N/A

ATTENDENT

PATIENT IN: 12:29:36

OPERATION TIME : 12:29:36 - 12:47:10 (17 Minutes)

WITHDRAWAL TIME :

INSERTION TIME :

PLACE :

ENDOSCOPE USED : medica SN 00000 [medica]

BRIEF HISTORY : CRC

INDICATION : CRC screening

ANESTHESIA : IV sedation

MEDICATION : N/A

PRE-DIAGNOSTIC :

BOWEL PREPARATION : Excellent

TECHNIQUE : None

FINDINGS:

Anal canal:

Normal

Rectum:

Normal

Sigmoid Colon:

Normal

Descending Colon:

Normal

Splenic flexure:

Normal

Transverse Colon:

Normal

Hepatic flexure:

Normal

Ascending Colon:

Normal

Appendiceal Orifice:

Normal

Cecum:

sessile polyp 1.5 mm

Terminal ileum:

Normal

POST-DIAGNOSTIC

K635 Colonic polyp

PROCEDURE

4523 Colonoscopy

4542 Polypectomy

COMPLICATION : None Complication

ESTIMATED BLOOD LOSS : N/A

BLOOD TRANSFUSION : N/A

PLAN : N/A



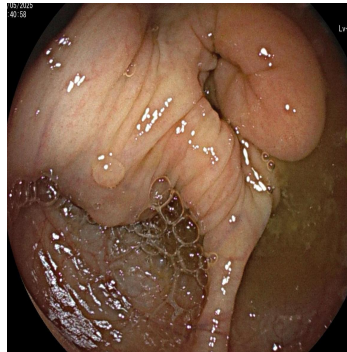

[1]



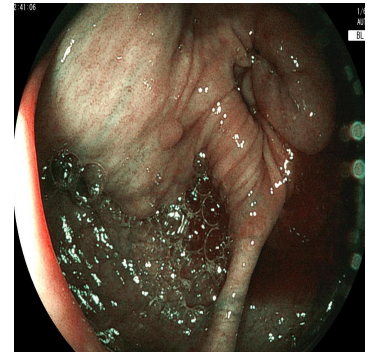

[2]



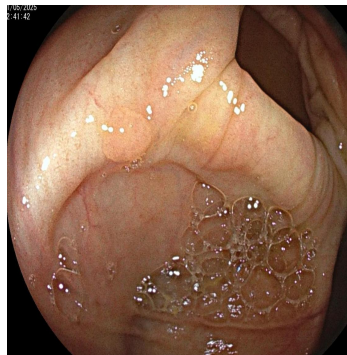

[3]



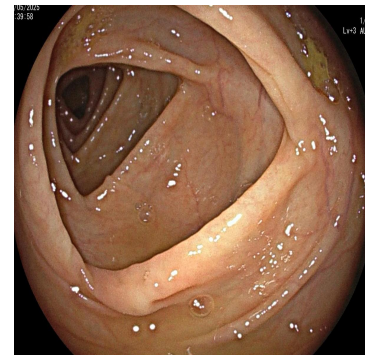

[4]



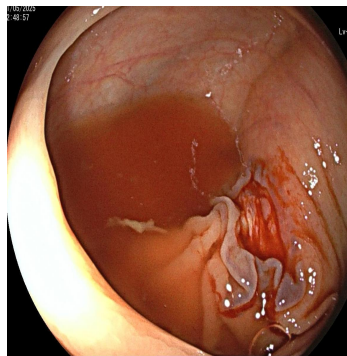

[5]



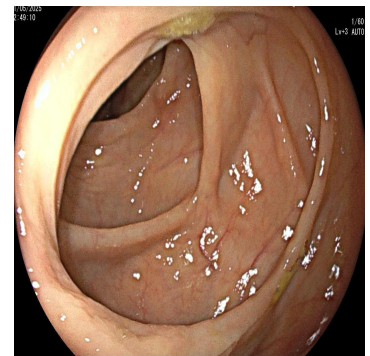

[6]



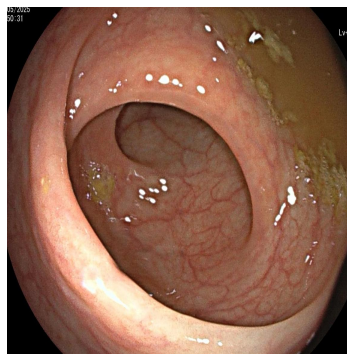

[7]



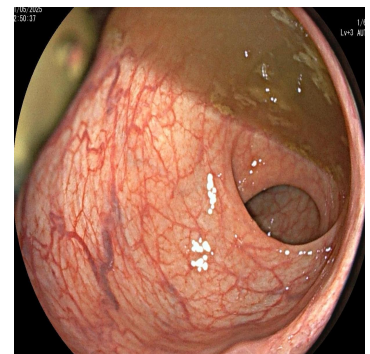

[8]

Signature _____ นพ.กฤษฎาญ์ วีระเสถียร

Reported by EndoCAPTURE