



โรงพยาบาลปทุม

5 หมู่ 13 อ.ปทุม จ.นครราชสีมา โรงพยาบาลปทุม 30180

HN : 000172352

Name : นายมนตรี เพ็ญเกตุ

Gender : ชาย

Age : 55 ปี

Operation Date : 02-05-2568 (08:59:47)

## โครงการคัดกรองมะเร็งลำไส้ (Colonoscopy Screening)

### Screening Report (Colonoscopy)

#### ENDOSCOPIST

นพ.พัชร สอห์นรินทร์

#### ASSISTANTS

N/A

#### ATTENDENT

PATIENT IN: 08:59:47

OPERATION TIME : 08:59:47 - 09:20:05 ( 20 Minutes )

WITHDRAWAL TIME :

INSERTION TIME :

PLACE :

ENDOSCOPE USED : medica SN 00000 [medica]

BRIEF HISTORY :

INDICATION : CRC screening

Fit Positive

ANESTHESIA : N/A

MEDICATION : N/A

BOWEL PREPARATION : None

TECHNIQUE : None

FINDINGS:

|                      |              |
|----------------------|--------------|
| Anal canal:          | Normal       |
| Rectum:              | polyp 1 cm   |
| Sigmoid Colon:       | polyp 0.5 cm |
| Descending Colon:    | Normal       |
| Splenic flexure:     | Normal       |
| Transverse Colon:    | Normal       |
| Hepatic flexure:     | Normal       |
| Ascending Colon:     | Normal       |
| Appendiceal Orifice: | Normal       |
| Cecum:               | Normal       |
| Terminal ileum:      | N/A          |

POST-DIAGNOSTIC

K635 Colonic polyp

PROCEDURE

4523 Colonoscopy

4542 Polypectomy

COMPLICATION : None Complication

ESTIMATED BLOOD LOSS : N/A

BLOOD TRANSFUSION : N/A

PLAN : N/A



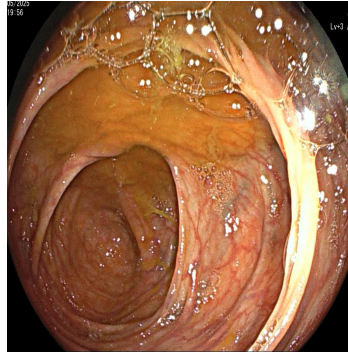

[1]



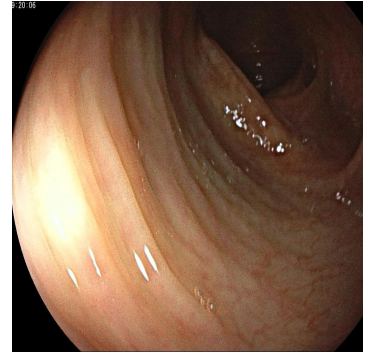

[2]



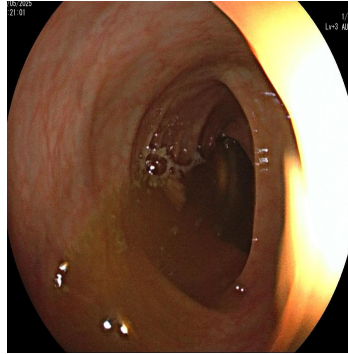

[3]



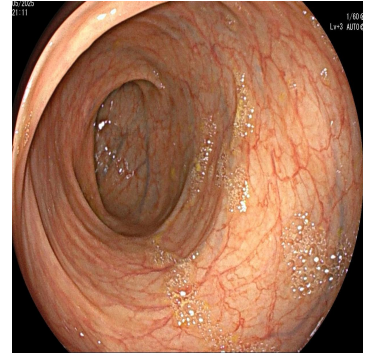

[4]



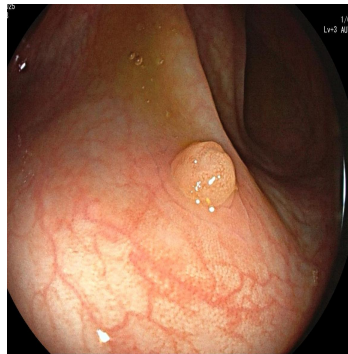

[5]



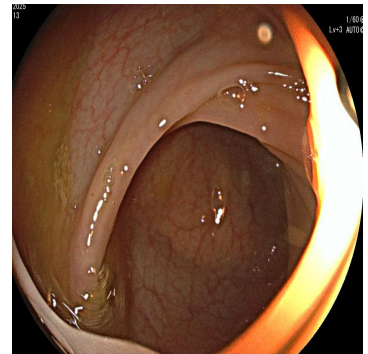

[6]



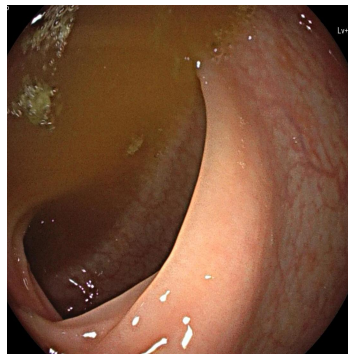

[7]



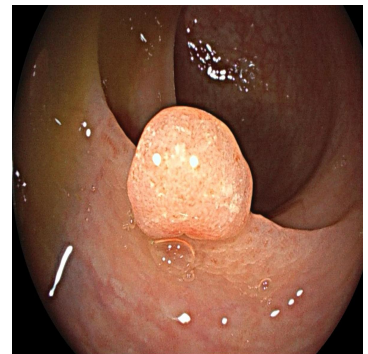

[8]

Signature

นพ.พัชร สอห์นรินทร์

Reported by EndoCAPTURE