โรงพยาบาลประทาย
5 หมู่ 13 อ.ประทาย จ.นครราชสีมา โรงพยาบาลประทาย 30180

HN : 000172373
Name : นายจรูญ แข็งขัน
Gender : ชาย
Age : 57 ปี
Operation Date : 02-05-2568 (12:18:28)

โครงการคัดกรองมะเร็งลำไส้ (Colonoscopy Screening)
Screening Report (Colonoscopy)

ENDOSCOPIST
นพ.ทศพล ฮิมหมั่นงาน

ASSISTANTS
N/A

ATTENDENT

PATIENT IN: 12:18:28
OPERATION TIME : 12:18:28 - 12:36:11 (17 Minutes)
WITHDRAWAL TIME :
INSERTION TIME :
PLACE :
ENDOSCOPE USED : medica SN 00000 [medica]
BRIEF HISTORY :
INDICATION : CRC screening
Constipation
Fit Positive
ANESTHESIA : IV sedation
MEDICATION : N/A
PRE-DIAGNOSTIC : None Pre-Diagnosis
BOWEL PREPARATION : Excellent
TECHNIQUE : None
FINDINGS:

Anal canal:	Normal
Rectum:	Normal
Sigmoid Colon:	Normal
Descending Colon:	Normal
Splenic flexure:	Normal
Transverse Colon:	Normal
Hepatic flexure:	Normal
Ascending Colon:	Normal
Appendiceal Orifice:	Normal
Cecum:	Normal
Terminal ileum:	Normal

POST-DIAGNOSTIC
Normal Colonoscopy
PROCEDURE
4523 Colonoscopy

COMPLICATION : No Immediate Complication
ESTIMATED BLOOD LOSS : N/A
BLOOD TRANSFUSION : N/A
PLAN : N/A

[1]

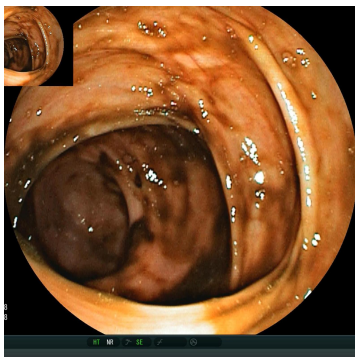
[2]

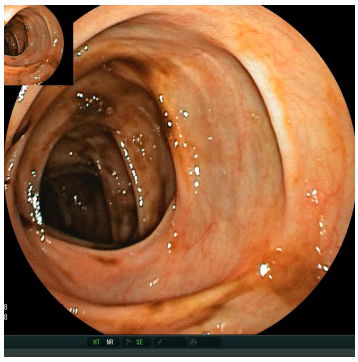
[3]

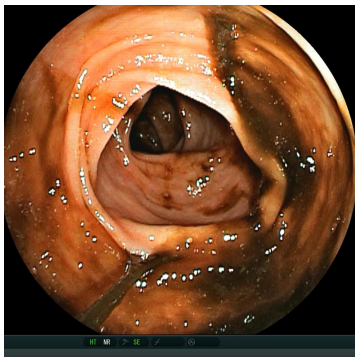
[4]

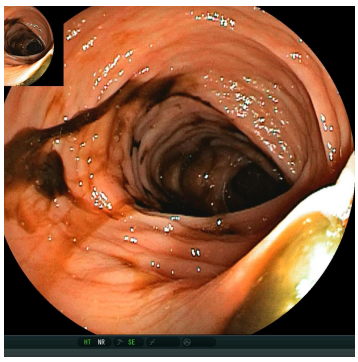
[5]

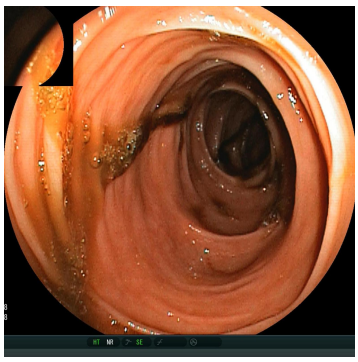
[6]

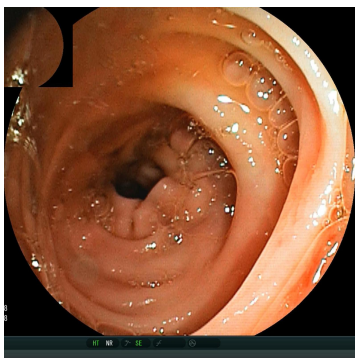
[7]

[8]

Signature นพ.ทศพล ฮิมหมั่นงาน Reported by EndoCAPTURE