



โรงพยาบาลปราชัย

5 หมู่ 13 อ.ปราชัย จ.นครราชสีมา โรงพยาบาลปราชัย 30180

HN : 000172397

Name : นายสมศักดิ์ เลขกลาง

Gender : ชาย

Age : 63 ปี

Operation Date : 02-05-2568 (12:00:06)

โครงการคัดกรองมะเร็งลำไส้ (Colonoscopy Screening)

Screening Report (Colonoscopy)

ENDOSCOPIST

พญ.สุราณี บุญธรรม

ASSISTANTS

N/A

ATTENDENT

PATIENT IN: 12:00:06

OPERATION TIME : 12:00:06 - 12:15:54 (15 Minutes)

WITHDRAWAL TIME :

INSERTION TIME :

PLACE :

ENDOSCOPE USED : medica SN 00000 [medica]

BRIEF HISTORY : fit+

INDICATION :

ANESTHESIA : N/A

MEDICATION : N/A

PRE-DIAGNOSTIC :

BOWEL PREPARATION : Good

TECHNIQUE : None

FINDINGS:

Anal canal: Normal

Rectum: Normal

Sigmoid Colon: Normal

Descending Colon: polyp size 3 mm 110 cm from AV>> polypectomy

Splenic flexure: Normal

Transverse Colon: polyp size 5 mm 110 cm from AV>> polypectomy

Hepatic flexure: Normal

Ascending Colon: Normal

Appendiceal Orifice: Normal

Cecum: Normal

Terminal ileum: Normal

POST-DIAGNOSTIC

K635 Colonic polyp

PROCEDURE

4542 Polypectomy

COMPLICATION : None Complication

ESTIMATED BLOOD LOSS : N/A

BLOOD TRANSFUSION : N/A

PLAN : N/A



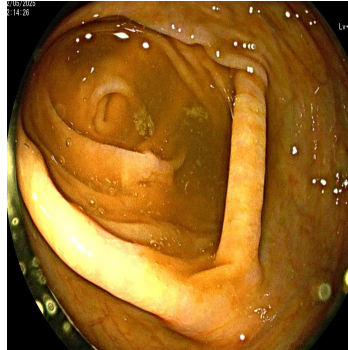

[1]Cecum



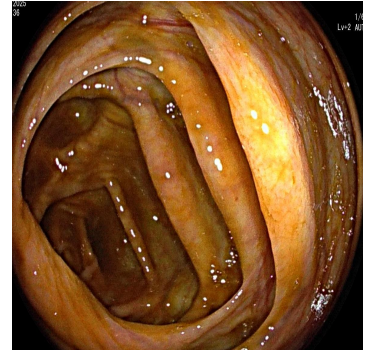

[2]Ascending Colon



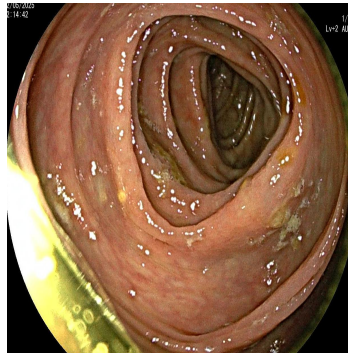

[3]Transverse Colon



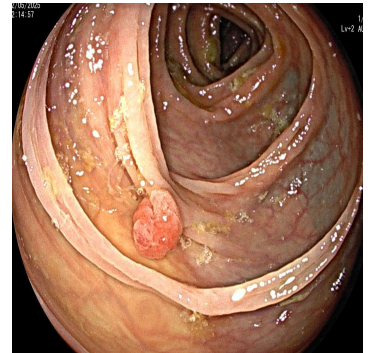

[4]Transverse Colon



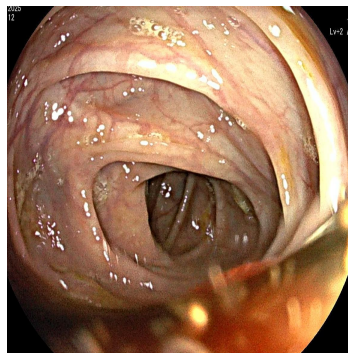

[5]Descending Colon



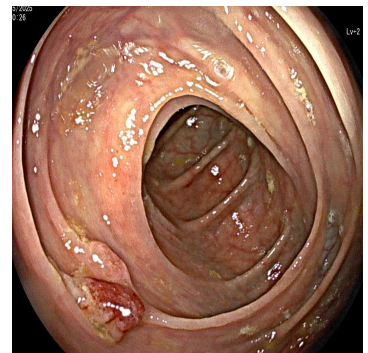

[6]Descending Colon



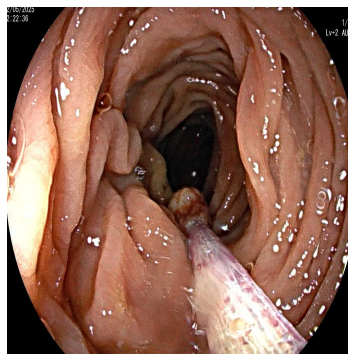

[7]Sigmoid Colon



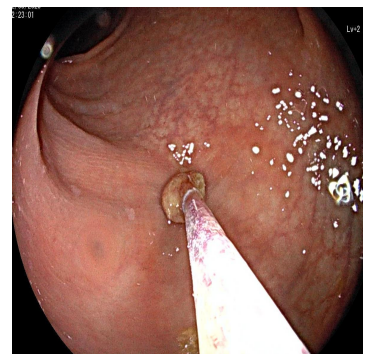

[8]Rectum

Signature

พญ.สุราณี บุญธรรม

Reported by EndoCAPTURE