



โรงพยาบาลประทาย

5 หมู่ 13 อ.ประทาย จ.นครราชสีมา โรงพยาบาลประทาย 30180

HN : 172353

Name : นางสมใจ ตราดโสง

Gender : หญิง

Age : 62 ปี

Operation Date : 02-05-2568 (08:53:56)

โครงการคัดกรองมะเร็งลำไส้ (Colonoscopy Screening)

Screening Report (Colonoscopy)

ENDOSCOPIST

พว.พัชร สอหรินทร์

ASSISTANTS

N/A

ATTENDENT

PATIENT IN: 08:53:56

OPERATION TIME : 08:53:56 - 09:07:08 (13 Minutes)

WITHDRAWAL TIME :

INSERTION TIME :

PLACE :

ENDOSCOPE USED : medica SN 00000 [medica]

BRIEF HISTORY :

INDICATION :

ANESTHESIA : N/A

MEDICATION : N/A

BOWEL PREPARATION : None

TECHNIQUE : None

FINDINGS:

Anal canal:

Normal

Rectum:

Normal

Sigmoid Colon:

Normal

Descending Colon:

polyp 1 cm

Splenic flexure:

Normal

Transverse Colon:

Normal

Hepatic flexure:

Normal

Ascending Colon:

Normal

Appendiceal Orifice:

Normal

Cecum:

Normal

Terminal ileum:

Normal

POST-DIAGNOSTIC

K635 Colonic polyp

PROCEDURE

4523 Colonoscopy

4542 Polypectomy

COMPLICATION : None Complication

ESTIMATED BLOOD LOSS : N/A

BLOOD TRANSFUSION : N/A

PLAN : N/A



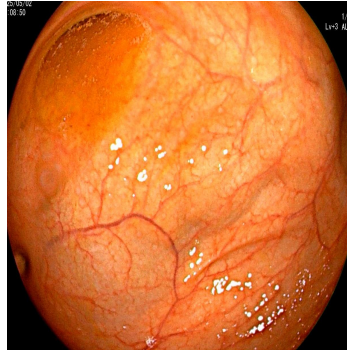

[1]



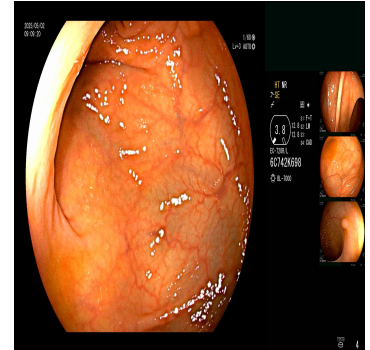

[2]



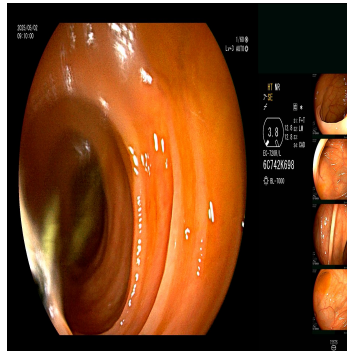

[3]



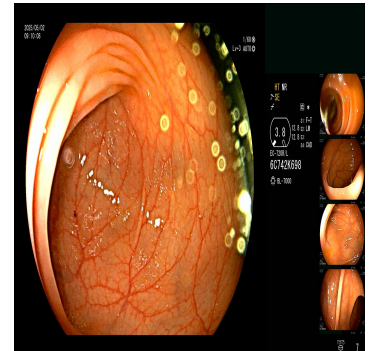

[4]



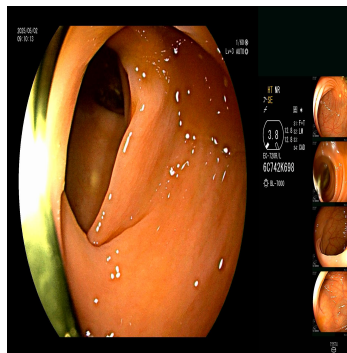

[5]



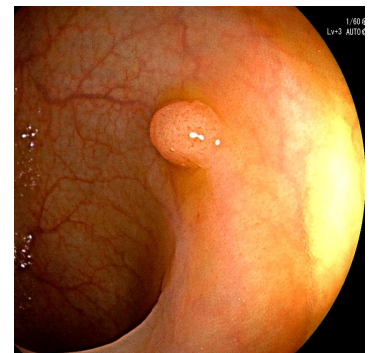

[6]



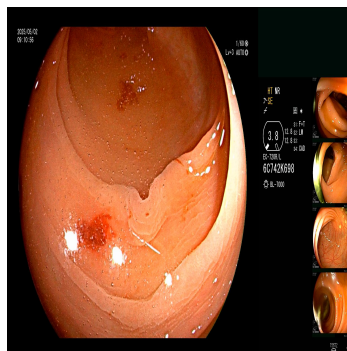

[7]



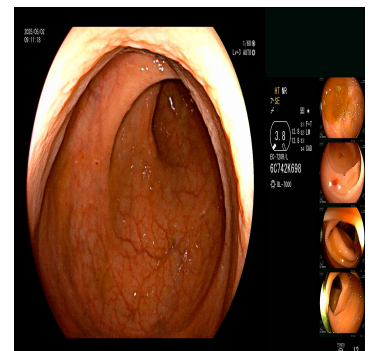

[8]

Signature

พว.พัชร สอหรินทร์

Reported by EndoCAPTURE