



โรงพยาบาลมะเร็งชลบุรี
หมู่ที่ 2 300 ตำบล เสม็ด
อำเภอเมืองชลบุรี ชลบุรี 20000

HN : 0001

Name : testtest test
Age : 01-01-2025 (0 ปี)
Operation Date : 03-04-2568 08:15:34
Treatment Coverage :

AN :
Gender: Male
Location :

โครงการคัดกรองมะเร็งลำไส้
(Colonoscopy Screening)
Screening Report (Colonoscopy)

ENDOSCOPIST

endocapture

ASSISTANTS

N/A

ATTENDENT

PATIENT IN: 08:15:34
OPERATION TIME : 08:15:34 - 00000000 (495 Minutes)
WITHDRAWAL TIME : - (0 Minutes)
INSERTION TIME : 08:15:34 - 00000000 (495 Minutes)
PLACE :
ENDOSCOPE USED : medica SN 00000 [medica]
BRIEF HISTORY :
INDICATION :
ANESTHESIA : N/A
MEDICATION : N/A
BOWEL PREPARATION : None
TECHNIQUE : None
FINDINGS:
Anal canal: Normal
Rectum: Normal
Sigmoid Colon: Normal
Descending Colon: Normal
Splenic flexure: Normal
Transverse Colon: Normal
Hepatic flexure: Normal
Ascending Colon: Normal
Appendiceal Orifice: Normal
Cecum: Normal
Terminal ileum: Normal
POST-DIAGNOSTIC PROCEDURE
COMPLICATION : None Complication
ESTIMATED BLOOD LOSS : N/A
BLOOD TRANSFUSION : N/A
PLAN : N/A



[1]



[2]



[3]



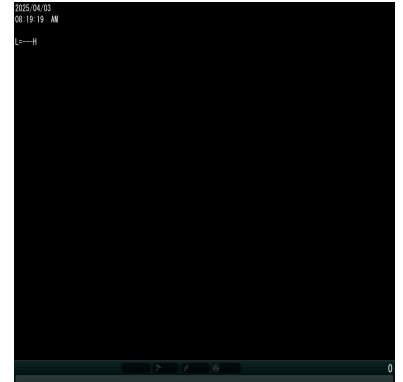

[4]



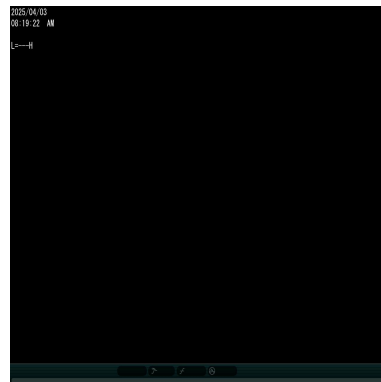

[5]



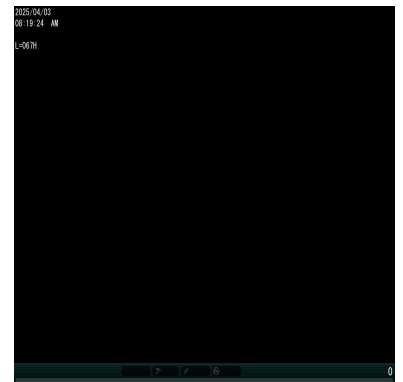

[6]



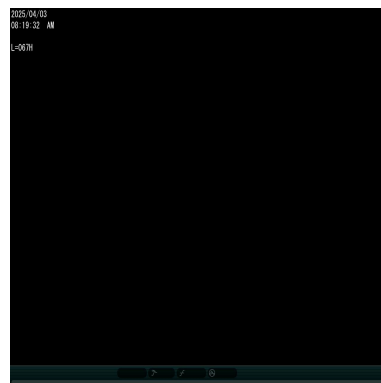

[7]

Signature_____endocapture

Reported by EndoCAPTURE