



โรงพยาบาลห้วยแถลง

422 หมู่ที่ 1 ตำบล ห้วยแถลง อำเภอ
ห้วยแถลง นครราชสีมา 30240

HN : 0001

Name : testtest test

Age : 01-01-2025 (0 ปี)

Operation Date : 03-04-2568 08:14:18

Treatment Coverage :

AN :

Gender: Male

Location :

โครงการคัดกรองมะเร็งลำไส้

(Colonoscopy Screening)

Screening Report (Colonoscopy)

ENDOSCOPIST

endocapture

ASSISTANTS

N/A

ATTENDENT

PATIENT IN: 08:14:18

OPERATION TIME : 08:14:18 - 08:18:14 (3 Minutes)

WITHDRAWAL TIME : - 08:18:14 (498 Minutes)

INSERTION TIME : 08:14:18 - 00000000 (494 Minutes)

PLACE :

ENDOSCOPE USED : medica SN 00000 [medica]

BRIEF HISTORY :

INDICATION :

ANESTHESIA : N/A

MEDICATION : N/A

BOWEL PREPARATION : None

TECHNIQUE : None

FINDINGS:

Anal canal: Normal

Rectum: Normal

Sigmoid Colon: Normal

Descending Colon: Normal

Splenic flexure: Normal

Transverse Colon: Normal

Hepatic flexure: Normal

Ascending Colon: Normal

Appendiceal Orifice: Normal

Cecum: Normal

Terminal ileum: Normal

POST-DIAGNOSTIC

PROCEDURE

COMPLICATION : None Complication

ESTIMATED BLOOD LOSS : N/A

BLOOD TRANSFUSION : N/A

PLAN : N/A



[1]



[2]



[3]



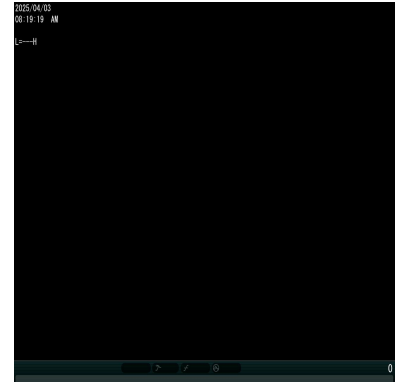

[4]



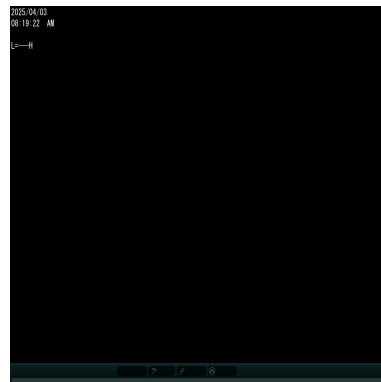

[5]



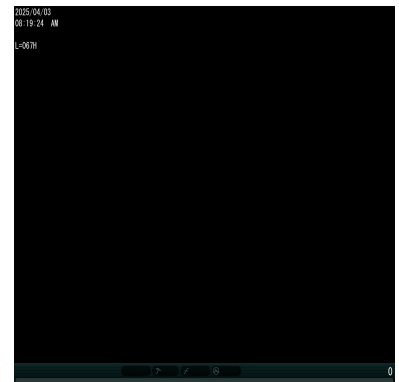

[6]



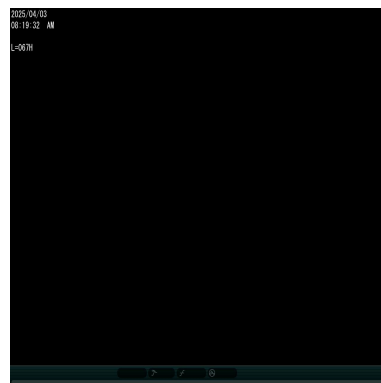

[7]



[8]

Signature _____ endocapture

Reported by EndoCAPTURE



โรงพยาบาลห้วยแถลง

422 หมู่ที่ 1 ตำบล ห้วยแถลง อำเภอ
ห้วยแถลง นครราชสีมา 30240

HN : 0001

Name : testtest test

Age : 01-01-2025 (0 ปี)

AN :

Gender: Male

Location :

โครงการคัดกรองมะเร็งลำไส้

(Colonoscopy Screening)

Operation Date : 03-04-2568 08:14:18

Treatment Coverage :

Screening Report (Colonoscopy)



[9]



[10]



[11]

Signature_____endocapture

Reported by EndoCAPTURE