



โรงพยาบาลในไทย

707 ถ. สุรนารายณ์ ตำบล ในไทย
อำเภอ ในไทย นครราชสีมา 30220

HN : 500001275

Name : น.ส.สมพร นวศรี
Age : 01-01-1976 (49 ปี)

Operation Date : 03-04-2568 11:31:16

Treatment Coverage :

AN :

Gender: Female
Location :

โครงการคัดกรองมะเร็งลำไส้
(Colonoscopy Screening)

Screening Report (Colonoscopy)

ENDOSCOPIST

นพ.ฐพงษ์ ศิริสูงเนิน

ASSISTANTS

N/A

ATTENDENT

PATIENT IN: 11:31:16

OPERATION TIME : 11:31:16 - 11:42:12 (10 Minutes)

WITHDRAWAL TIME :

INSERTION TIME :

PLACE :

ENDOSCOPE USED : medica SN 00000 [medica]

BRIEF HISTORY :

INDICATION : CRC screening
Fit Positive

ANESTHESIA : IV sedation

MEDICATION : N/A

BOWEL PREPARATION : Good

TECHNIQUE : None

FINDINGS:

Sigmoid Colon: sessile polyp 30 cm from AV

POST-DIAGNOSTIC

K635 Colonic polyp

PROCEDURE

4542 Polypectomy

4523 Colonoscopy

SPECIMEN : 1 Bottle

COMPLICATION : None Complication

ESTIMATED BLOOD LOSS : N/A

BLOOD TRANSFUSION : N/A

PLAN : N/A



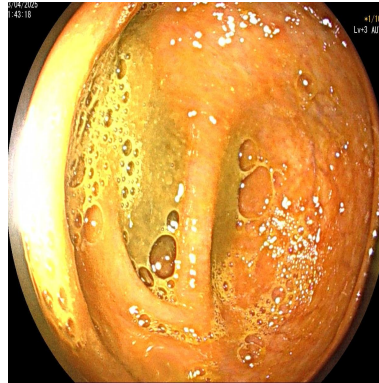

[1]Cecum



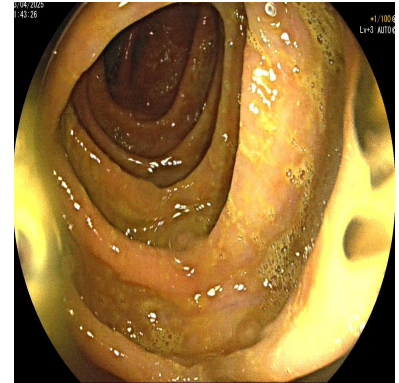

[2]Ascending Colon



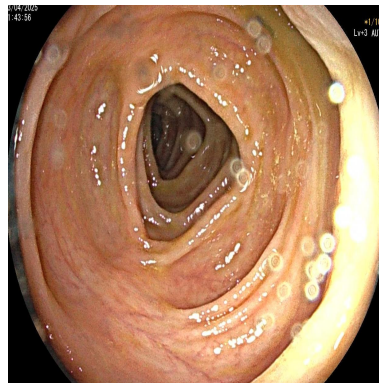

[3]Transverse Colon



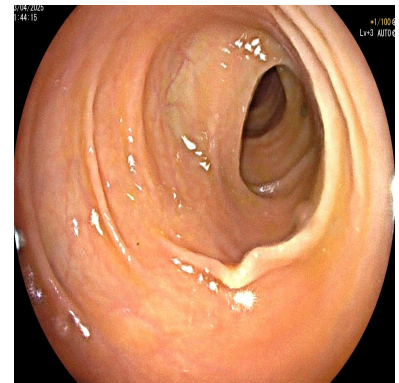

[4]Descending Colon



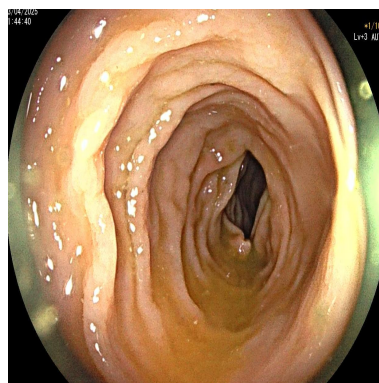

[5]Sigmoid Colon



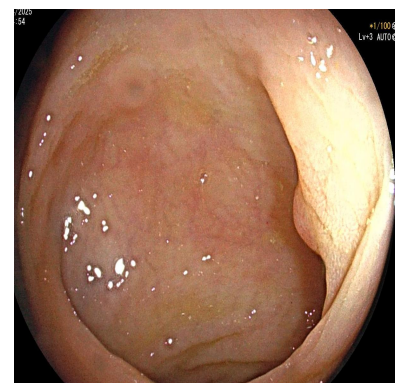

[6]Sigmoid Colon
polyp 30 cm from AV



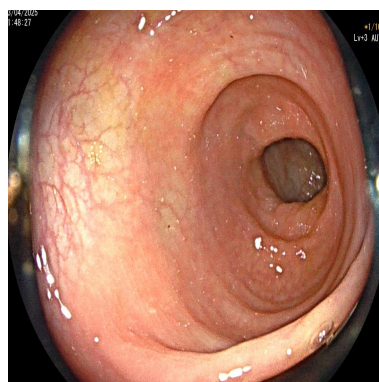

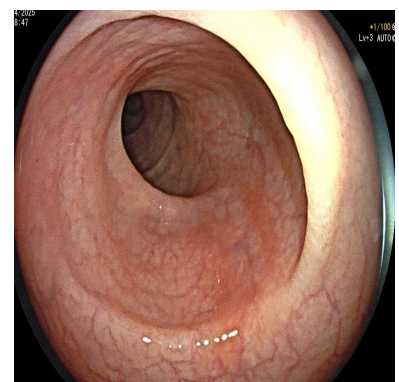

Signature

Signature

นพ.ฐพงษ์ ศิริสูงเนิน

um
Reported by EndoCAPTURE